Learning Objectives

- Recognize Urgent Lesions
- Understand Acute Traumatic Lesions
- Describe four types of herniation
- Triage Acute Vascular Lesions
- Recognize Diffuse cerebral swelling

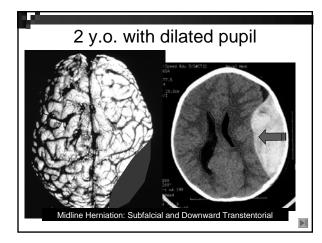

EPIDURAL HEMATOMA

- Significant trauma
- Fracture & concussion (I.o.c.)
- Lucid Interval □pt Wakes Up □40% pts.
- Delayed neurologic Sx (hrs. Later)
- Herniation, coma and death





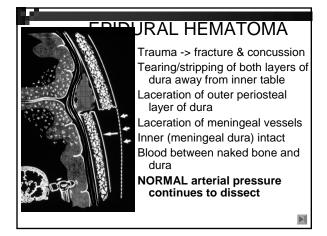

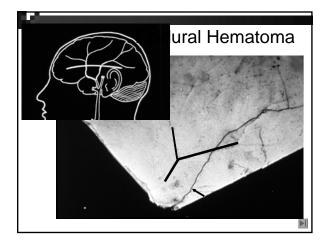

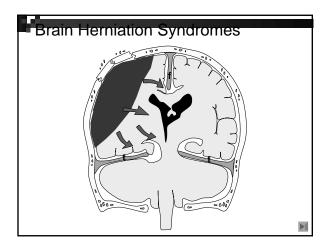

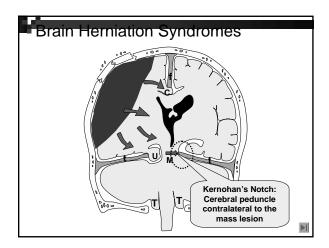

Four Types of Brain Herniation

- Transcalvarial cerebral cortex
- Subfalcial Cingulate Gyrus
- Transtentorial
 Downward Uncus and Temporal Lobe
 Upward Vermis
- Foramen Magnum Tonsils and Medulla

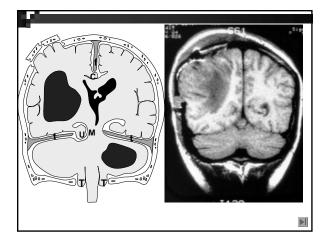

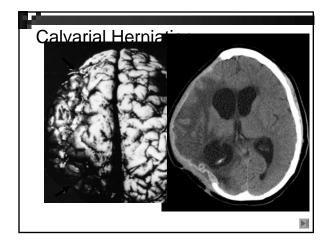

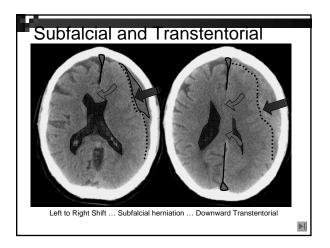

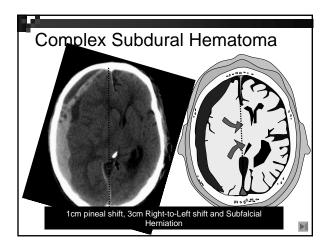

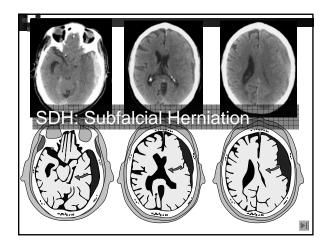

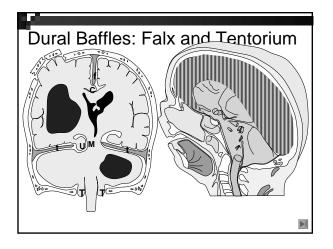

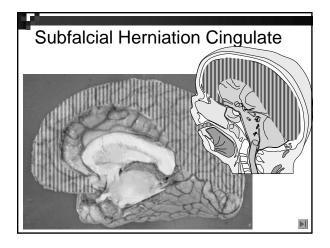

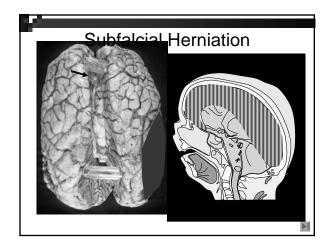

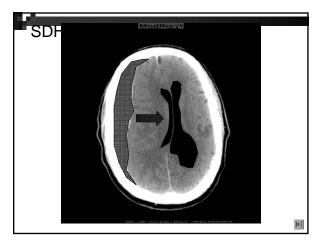

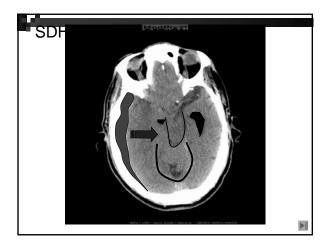

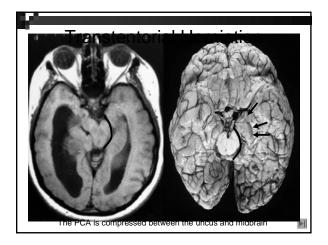

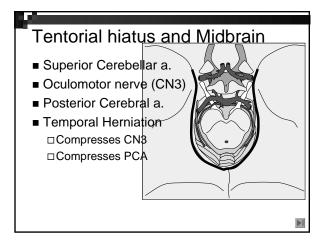

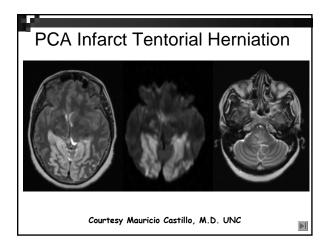

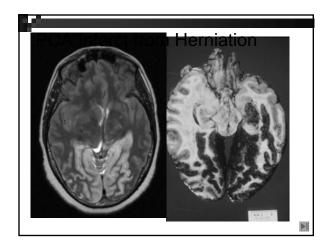

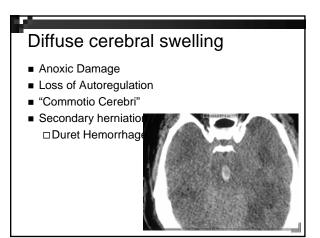

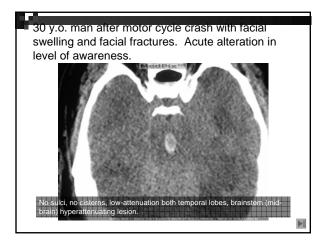

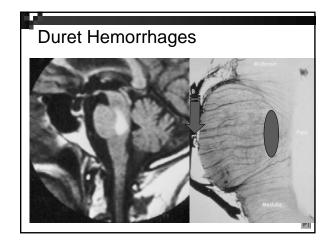

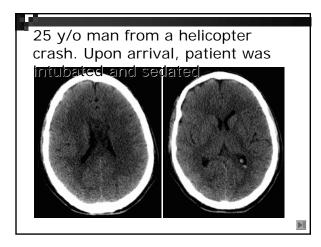

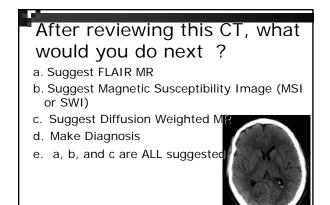

- 3 Reasons for Getting an MR
- CT fails to explain Pt's Condition
- CT fails to explain Pt's Condition
- CT fails to explain Pt's Condition











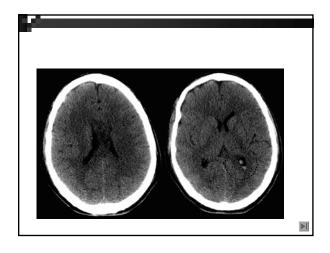

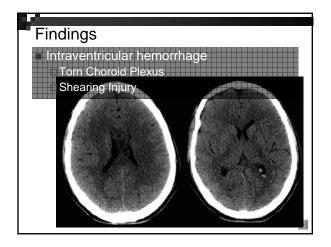

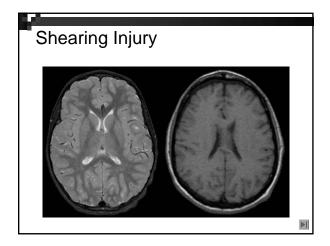

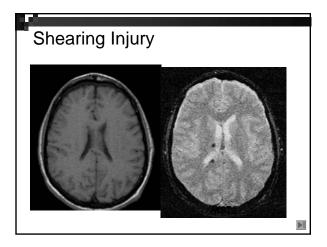

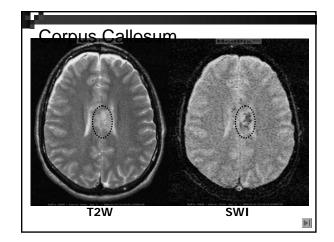

Deep Lesions - Terminology

- Intermediate Contusions
- Shearing Injury
- Diffuse White-matter Injury (DWI)
- Diffuse Axonal Injury (DAI)

SHEARING INJURIES

Deep lesions

- High Velocity (MVA) Trauma
- Acceleration/Deceleration
 Especially CORONAL angular momentum
 Side Impact (Running a Red Light)
- Do not require an impact or Fx.
- "SHEARING OF AXONS"
 Breaks connections
 Actual force may be tension
- "SHEARING" of Small WM VESSELS
 Small (petechial) hemorrhages

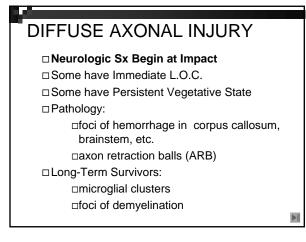

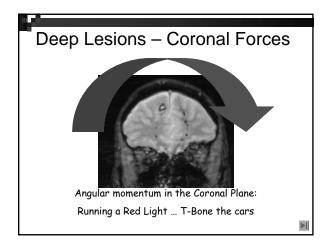

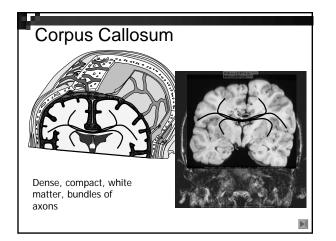

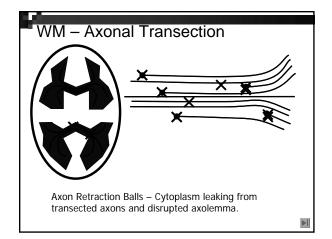

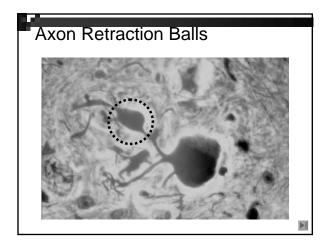

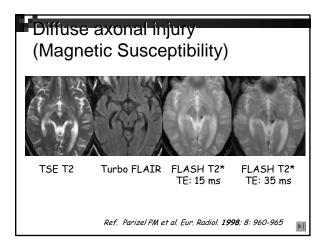

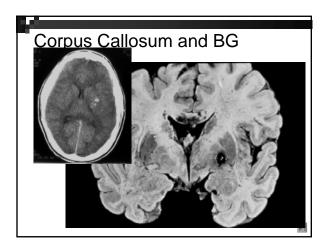

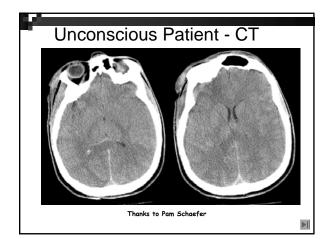

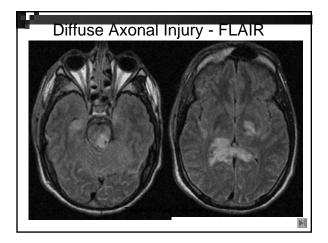

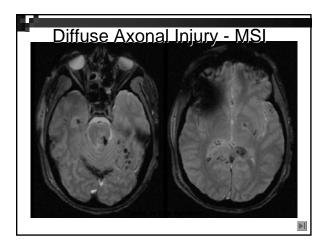

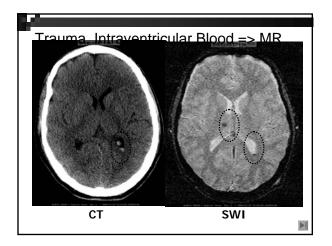

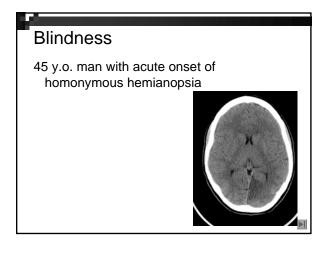

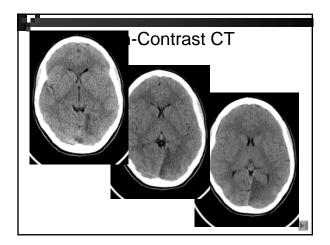

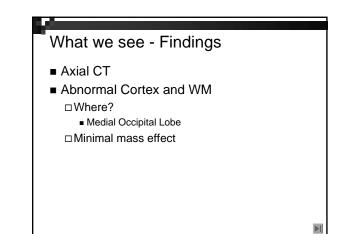

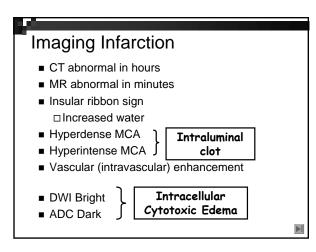

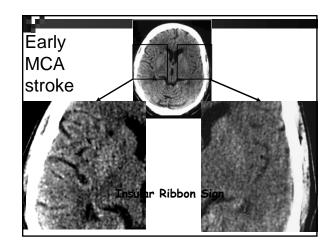

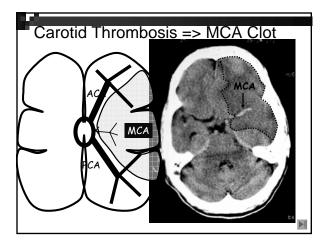

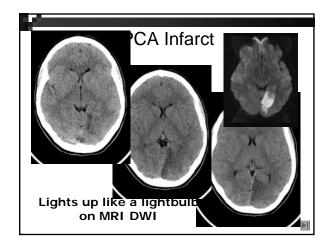

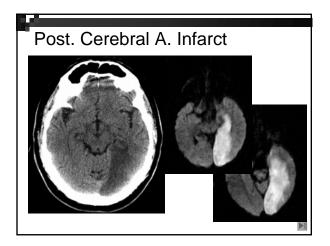

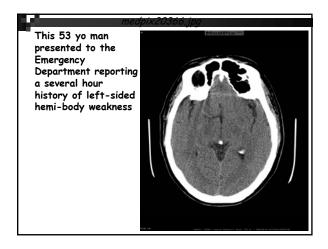

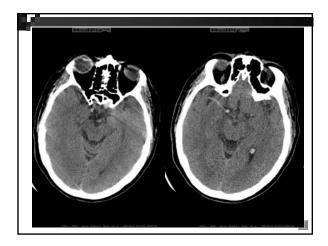

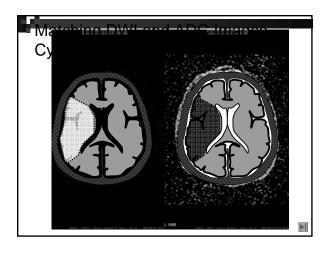

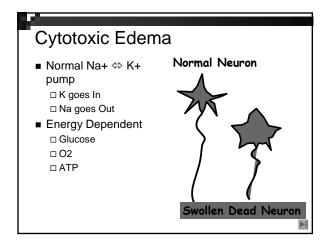

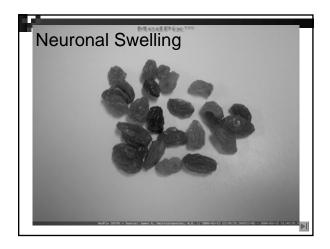

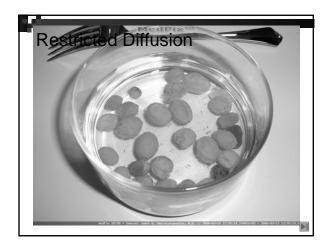

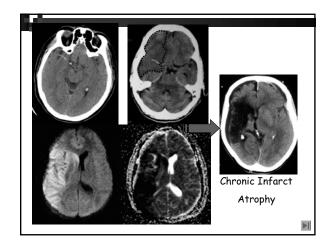

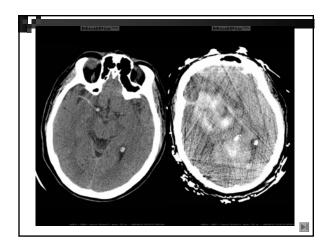

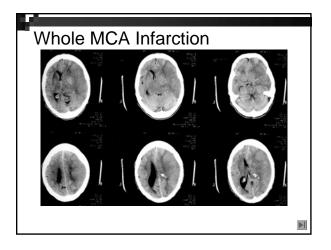

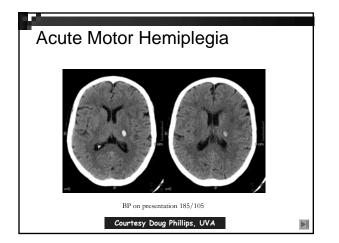

INTRA-CEREBRAL HEMORRHAGE

- Dense and Homogeneous
- Round/oval shape
- Basal ganglia/deep white
- Proportional mass effect
- Extension into ventricle

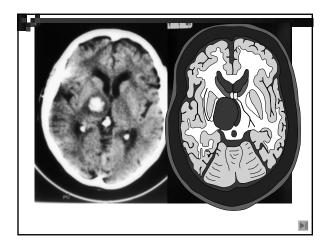

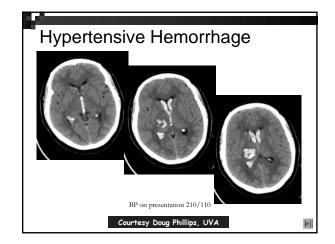

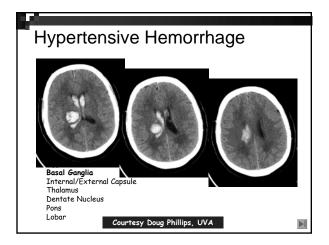

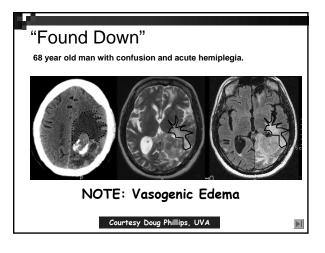

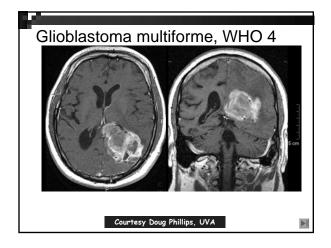

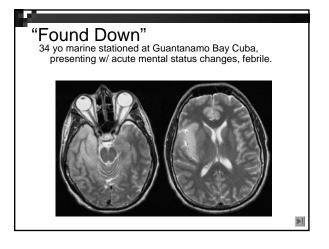

Abnormal Gray Matter

- Vascular
 Ischemia
 Infarction
 Hyperemia (Migraine, Seizures)
- Inflammatory

 Encephalitis
 Meningo-Encephalitis
 Vasculitis

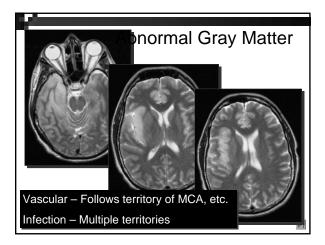

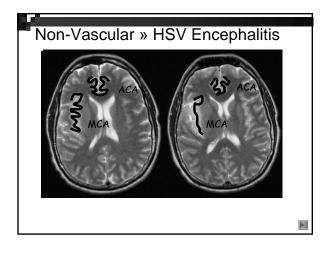

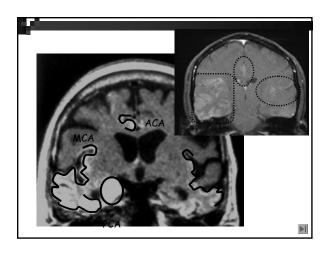

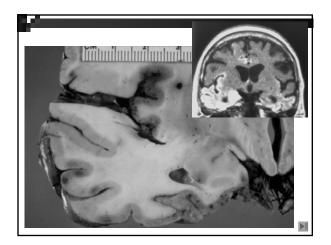

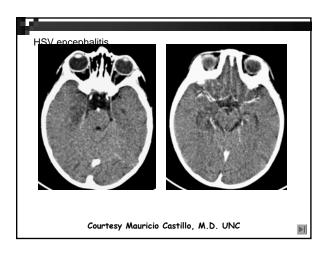

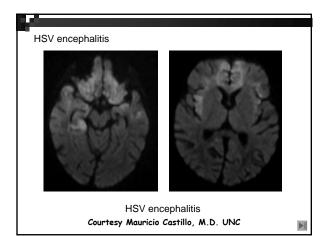

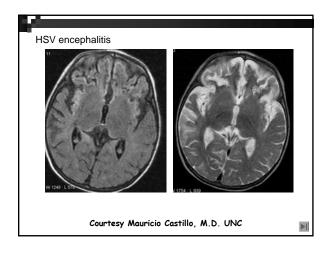

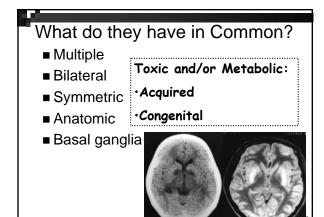

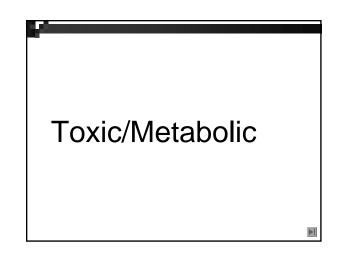

Metabolic

Intrinsic

Diabetic Ketoacidosis Hypoglycemic Coma

Extrinsic

Toxic Exposures CO and Methanol



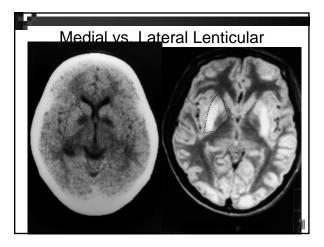

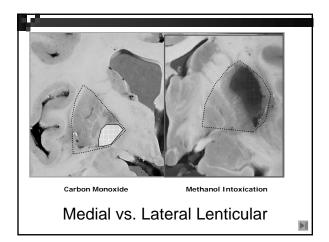

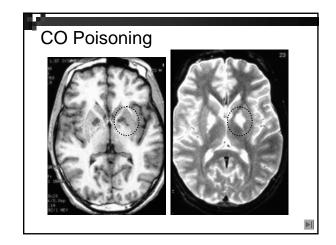

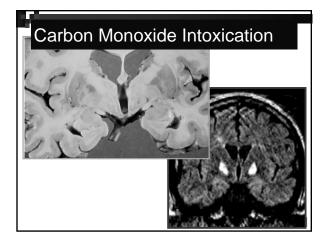

CO Intoxication

- CO binds to Hgb 240X stronger than O₂ making carboxyhemoglobin
- Sx: HA, Lethargy, weakness, dizziness, nausea, confusion, and SOB
- TX is to displace CO with O_2 $\Box T_{1/2}$ for CO is 320 min on room air $\Box 80$ min on 100% O_2 $\Box 23$ min at 3 atm 100% O_2







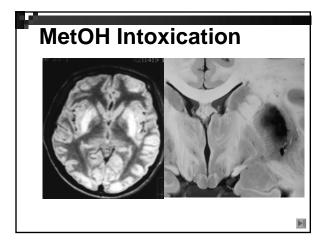

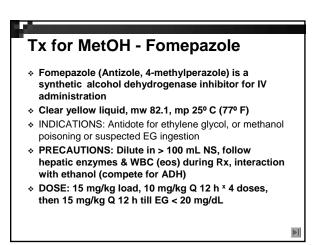

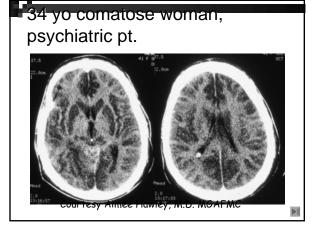

Findings

- Intraaxial
- Diffuse Bilateral abnormalities

 Low attenuation in Cortical Gray Matter
 Low attenuation in Basal Ganglia
- "Edema"
 - □ What Kind?



CytotoxicHydrostatic

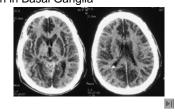

Diagnosis: Cytotoxic Edema ■ Lab: ■ Cytotoxic Edema ■ Psyce □ Cerebral ischemia ■ Over □ Metabolic Poisons ■ Attention ■ CN ■ Triethyl Tin ■ Hypoglycemia ■ Treat ■ Gray matter > White matter ■ Hypoglycemia

Lab: Serum Na+ 121

- Psychogenic polydipsia
- Overhydration
 Athletes drinking too much water
- Iatrogenic D5W w/o salts
- Treatment
 Hypertonic Saline
 2% saline (not 4%)

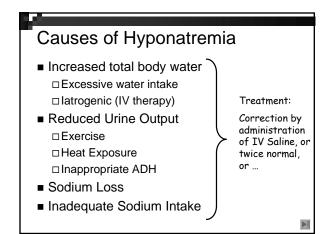

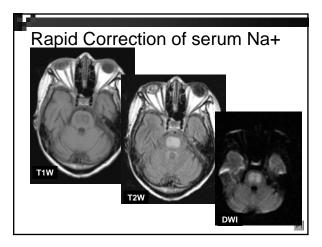

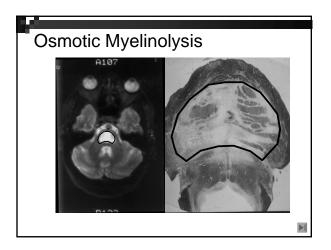

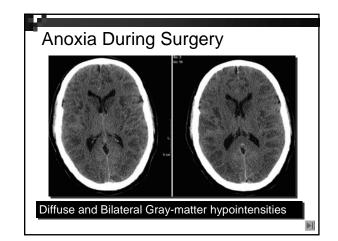

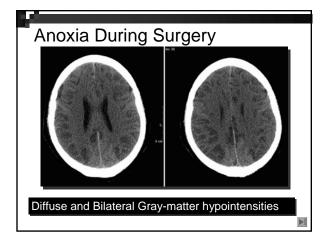

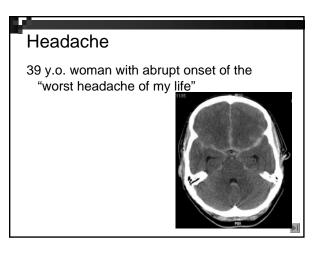

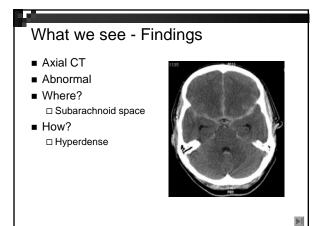

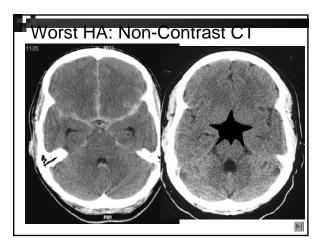

Aneurysm and Rupture

- Clinical Hx:
 "Worst Headache of My Life"
 Nuchal Rigidity
 Photophobia
- Signs: Kernig's, Brudzinski's
- Demographics:
 Common Cause of Stroke in Young (< 40)
 Most pts. 40-60yrs
- Risk Factors: Hypertension, ADPCKD, CTD (connective tissue)

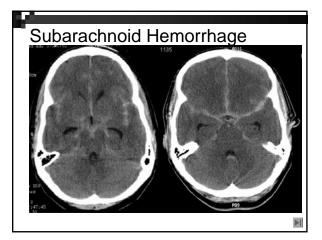

Subarachnoid Hemorrhage

- LP more sensitive than CT
- Trauma is most common cause for RBC'S in CSF
 Not seen as easily or as often on CT
- SAH on CT
 Blood clot
 usually Aneurysm / AVM
 Uncommon from neoplasm
 Uncommon from spinal disease









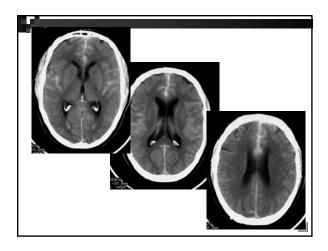

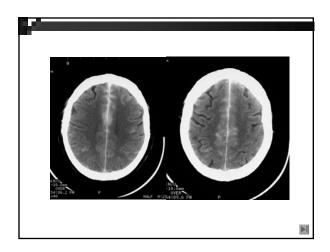

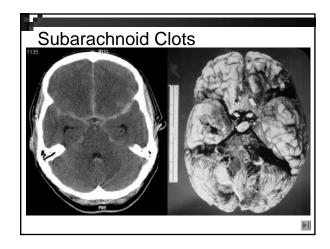

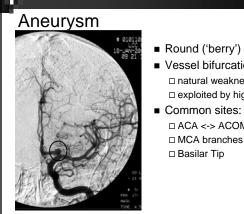

- Round ('berry') shape
- Vessel bifurcation □ natural weakness □ exploited by high BP
 - □ ACA <-> ACOMM □ MCA branches □ Basilar Tip

