PEDIATRRES®

Neurofibromatosis Type 1 Revisited Virginia C. Williams, John Lucas, Michael A. Babcock, David H. Gutmann, Bruce Korf and Bernard L. Maria *Pediatrics* 2009;123;124-133 DOI: 10.1542/peds.2007-3204

The online version of this article, along with updated information and services, is located on the World Wide Web at: http://www.pediatrics.org/cgi/content/full/123/1/124

PEDIATRICS is the official journal of the American Academy of Pediatrics. A monthly publication, it has been published continuously since 1948. PEDIATRICS is owned, published, and trademarked by the American Academy of Pediatrics, 141 Northwest Point Boulevard, Elk Grove Village, Illinois, 60007. Copyright © 2009 by the American Academy of Pediatrics. All rights reserved. Print ISSN: 0031-4005. Online ISSN: 1098-4275.



Downloaded from www.pediatrics.org. Provided by BIN 8151 FMRP on September 10, 2009

REVIEW ARTICLE

Neurofibromatosis Type 1 Revisited

Virginia C. Williams, BS^a, John Lucas, BS^a, Michael A. Babcock, BS^a, David H. Gutmann, MD, PhD^b, Bruce Korf, MD, PhD^c, Bernard L. Maria, MD, MBA^a

^aDepartments of Pediatrics and Neurosciences and Charles P. Darby Children's Research Institute, Medical University of South Carolina, Charleston, South Carolina; ^bDepartment of Neurology, Washington University School of Medicine, St Louis, Missouri; ^cDepartment of Genetics, University of Alabama at Birmingham, Birmingham, Alabama

The authors have indicated they have no financial relationships relevant to this article to disclose.

ABSTRACT

Neurofibromatosis type 1 (NF1) is an autosomal dominant condition with a worldwide incidence of \sim 1 per 2500 to 3000 individuals. Caused by a germ-line-inactivating mutation in the *NF1* gene on chromosome 17, the disease is associated with increased morbidity and mortality. In the past several years, significant progress has been made in standardizing management of the major clinical features of neurofibromatosis type 1. Moreover, improved understanding of how the neurofibromatosis type 1 protein, neurofibromin, regulates cell growth recently provided insight into the pathogenesis of the disease and has led to the development of new therapies. In this review, we describe the clinical manifestations, recent molecular and genetic findings, and current and developing therapies for managing clinical problems associated with neurofibromatosis type 1. *Pediatrics* 2009;123:124–133

N EUROFIBROMATOSIS TYPE 1 (NF1) is one of the most common autosomal dominant conditions affecting the nervous system, occurring with an estimated incidence of 1 in 2500 to 3000 individuals independent of ethnicity, race, and gender.¹⁻³ Von Recklinghausen described NFI in detail in a case report published in 1882,⁴ but because of the varied presentation and pleiotropic nature of the disease, formal diagnostic criteria were not established until 1987 by the National Institutes of Health Consensus Development Conference. Currently, the diagnosis of NF1 is made in an individual with any 2 of the following clinical features: (1) café-au-lait spots; (2) intertriginous freckling; (3) Lisch nodules; (4) neurofibromas; (5) optic pathway gliomas (OPGs); (6) distinctive bony lesions; and (7) a first-degree family relative with NF1 (see Table 1).^{5,6}

CLINICAL FEATURES

After diagnosis, patients with NF1 should undergo a series of evaluations so that physicians can assess disease severity and monitor progression (see Table 2). With assistance from a child neurologist, referrals can be made for cardiovascular, skeletal, neuroophthalmologic, and neuropsychological screenings. The results of these assessments will guide management decisions that must be considered in the context of the individual patient. For this reason, best practices have not yet fully evolved. Continued inquiry into the pathogenesis of the many clinical features associated with NF1 will further the establishment of accepted management practices. The Children's Tumor Foundation (CTF) is a useful resource for patients diagnosed with NF1. This organization provides information not only to patients and families affected by NF1 but also to NF1 research specialists. Its aim is to define a management algorithm to ensure optimal care for patients with NF1 who are affected by the many symptoms associated with the disease.⁷

Café-au-lait Macules

Although café-au-lait macules are sometimes present at birth, they usually develop between the early months of life and ~2 years of age. Their early appearance is often the first feature of NF1 (see Fig 1). The number of macules per individual may be as high as several dozen, but neither their quantity nor their size has been linked to disease severity.⁸ The size and number of these macules is important in the diagnosis of NF1: the presence of \geq 6 café-au-lait macules >0.5 cm in diameter before puberty or 1.5 cm in diameter after puberty fulfills 1 diagnostic criterion (see Fig 2). Café-au-lait macules show no tendency toward malignant transformation. For patients disturbed by the cosmetic appearance of these macules, advice can given be on how to camouflage the skin; however, there is no evidence supporting the use of laser therapy for their removal.⁹

www.pediatrics.org/cgi/doi/10.1542/ peds.2007-3204

doi:10.1542/peds.2007-3204

Key Words

neurofibromatosis type 1, neurofibroma, malignant peripheral nerve sheath tumor, neurofibromin

Abbreviations

NF1—neurofibromatosis type 1 OPG—optic pathway glioma CTF—Children's Tumor Foundation MPNST—malignant peripheral nerve sheath tumor FDG-PET—fluorodeoxyglucose positron emission tomography ADHD—attention-deficit/hyperactivity disorder UBO—unidentified bright object mTOR—mammalian target of rapamycin *nf*—neurofibromatosis Accepted for publication Mar 31, 2008 Address correspondence to Bernard L. Maria, DD MBA Modical University of South

MD, MBA, Medical University of South Carolina, PO Box 250514, 173 Ashley Ave, Charleston, SC 29425. E-mail: mariabl@musc. edu

PEDIATRICS (ISSN Numbers: Print, 0031-4005; Online, 1098-4275). Copyright © 2009 by the American Academy of Pediatrics

TABLE 1 National Institutes of Health Diagnostic Criteria for NF1

Two or more of the following clinical features signify the presence of NF1 in a patient

Six or more café-au-lait macules (>0.5 cm at largest diameter in prepubertal individuals or >1.5 cm in individuals past puberty)

Axillary freckling or freckling in inguinal regions

Two or more neurofibromas of any type or ≥ 1 plexiform neurofibroma

Two or more Lisch nodules (iris hamartomas)

A distinctive osseous lesion

A first-degree relative with NF1 diagnosed by using the above-listed criteria

Data are from the National Institutes of Health.⁵

Skinfold Freckling

Axillary and inguinal freckling (Crowe's sign) is detected most frequently between 3 and 5 years of age (see Fig 2).8 These freckles are typically small (<93 mm in diameter). Additional sites for freckling include the area above the eyelids, around the neck, and under the breasts. In some affected individuals, freckling may extend beyond these regions.3

Lisch Nodules

Lisch nodules are melanocytic iris hamartomas that do not affect vision. They typically present in patients between 5 and 10 years of age and are most reliably identified on slit-lamp examination by an experienced ophthalmologist.¹⁰ Lisch nodules are pathognomonic of NF1 and should be distinguished from iris nevi observed in the general population.8

Neurofibromas

Neurofibromas are benign Schwann cell tumors that arise from the fibrous tissue surrounding peripheral nerve sheaths and are composed of Schwann cells, fibroblasts, perineural cells, and mast cells. NF1-deficient Schwann cells are considered to be the primary

TABLE 2	Evaluation and Management for Features of NF1
---------	-----------------------------------------------

NF1 Diagnostic Feature	Evaluation	Management
Café-au-lait macules	Early diagnostic feature (0–2 years of age): hyperpigmented macules, typically ranging from 1.0 to 3.0 cm in diameter	No evidence supporting laser therapy for removal; cosmetic advice can be given on skin camouflaging
Skinfold freckling	Diagnostic feature (3–5 y of age): freckling in axillary and inguinal areas most common, with freckling sometimes extending beyond	No follow-up necessary
Lisch nodules	Diagnostic feature: pigmented iris hamartomas on slit-lamp examination	Refer to ophthalmologist
Cutaneous neurofibroma	Diagnostic feature (childhood or early adolescence): benign peripheral nerve sheath tumors; may present with localized pruritus	Surgical removal for lesions causing pain or cosmetic disfigurement depending on size and location; carbon- dioxide laser therapy may be helpful for removing small superficial lesions; after removal of lesions, patients are at risk for recurrence, hypertrophic scarring, and neurologic deficit
Plexiform neurofibroma	Diagnostic feature: peripheral nerve sheath tumors involving multiple nerve fascicles; may extend into surrounding structures with varying growth rates and patterns; deep lesions may only be detected on radiologic examination	Regular follow-up with special attention given to signs and symptoms of transformation to MPNST; FDG-PET may distinguish benign plexiform neurofibromas from MPNSTs; surgical excision for symptomatic tumors; radiotherapy is contraindicated
MPNSTs	Often arise from preexisting plexiform neurofibromas; consult an NF1 specialist for persistent pain for >1 mo or pain that disrupts sleep, new or unexplained neurologic deficit (alteration in neurofibroma texture from soft to hard), or rapid increase in neurofibroma size	Complete resection with tumor-free margins is ideal; however, tumor location dictates surgery; adjuvant radiotherapy is useful for partially resectable, aggressive, or >5-cm tumors; benefit of chemotherapy as second adjuvant remains controversial; regular (every 3–4 months) follow-up for metastases (ie, chest computer tomography scans, bone pain follow-up)
Skeletal dysplasia	Clinicians should be aware of a range of issues including scoliosis, congenital bone defects leading to pseudoarthroses, sphenoid wing dysplasia, macrocephaly, and short stature; closely follow linear growth curves and skeletal parameters	Scoliosis may require use of a brace, corrective surgery, or spinal fusion depending on severity; pseudoarthroses typically respond poorly to surgery and amputation may be necessary, although early bisphosphonate therapy maybe beneficial
OPG	MRI for visual or endocrinologic signs and symptoms	MRI at 3- to 12-mo intervals with regular neuroophthalmologic and endocrinologic evaluations; standard chemotherapy includes carboplatin and vincristine; radiotherapy is contraindicated
Neurocognitive deficits	Obtain developmental and neuropsychological assessments before beginning school	Develop an individual education plan (IEP); obtain yearly assessments and follow with a special educational needs coordinator
Cardiovascular abnormalities	Annual blood pressure screening and heart examination	Renal arteriography and 24-h urinary excretion of total plus fractionated catecholamines and metabolites for high blood pressure; refer patients with murmurs to cardiology

Adapted from refs 7-9, 11, 16, 22, 24, 25, 27, 28, 35, 36, 39, 42, and 45.

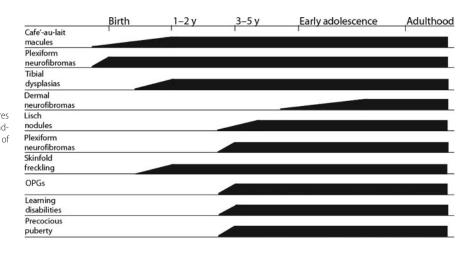

FIGURE 1 NF1 consists of, but is not limited to, the clinical features listed, which are arranged according to their corresponding age of onset. Data are from the National Institutes of Health.⁵

neoplastic cell in the tumor.¹¹ Localized pruritus is sometimes reported by patients with NF1-associated neurofibromas, perhaps resulting from mast-cell activation and subsequent degranulation.¹² The use of mast-cell stabilizers for relief from itching remains unclear, and controversy exists as to whether antihistamines are beneficial. Ferner et al⁹ reported that antihistamines generally do not reduce itching, whereas the CTF has indicated that localized pruritus can be treated with antihistamines.⁷ Emollients are recommended, and to prevent irritation it is recommended that extreme heat be avoided.⁹

Despite the lack of a standard classification system, neurofibromas may be subdivided according to their appearance and location into 4 groups: focal or diffuse cutaneous; subcutaneous; nodular or diffuse plexiform; or spinal. The location and number of neurofibromas is unpredictable, varying among individuals even within a family.¹³ Focal cutaneous or dermal neurofibromas typically appear in late childhood or early adolescence, rarely cause pain or neurologic deficits, and do not transform into malignant tumors (see Fig 2). Cutaneous neurofibromas causing patient discomfort or extreme cosmetic disfigurement can be removed by a surgeon with expertise in their removal.⁹ Patients with NF1 should be advised of the risk of recurrence and hypertrophic scarring after surgical excision. For removal of neurofibromas occurring on the head and neck, a plastic surgery consult is advised. Carbon-dioxide laser therapy may be helpful for the removal of small lesions, but no proven

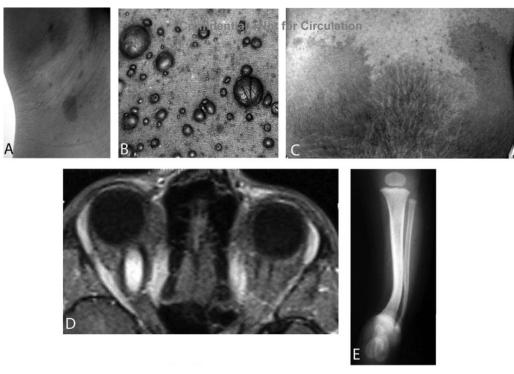

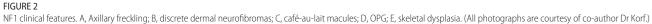

benefit exists to support the use of this treatment over surgical removal of larger and more invasive neurofibromas.⁹

The removal of subcutaneous neurofibromas is more likely to result in neurologic deficit and should be overseen by a skilled soft tissue tumor surgeon.⁹ These subcutaneous lesions can be noted on palpation of the skin and may present with tenderness or tingling distributed along the affected nerve. Spinal neurofibromas may occur at single or multiple nerve roots and can be associated with both sensory and motor neurologic deficits.¹⁴

Plexiform Neurofibromas

Plexiform neurofibromas differ from focal cutaneous neurofibromas in that they arise from multiple nerve fascicles and tend to grow along the length of a nerve. These lesions typically present at birth but may continue to appear through late adolescence and early adulthood. They occur in \sim 30% of patients with NF1, although this does not account for internal lesions that remain undetected in the absence of radiologic evaluation.¹⁵ Although their growth rates are considered unpredictable, growth patterns have been recognized, with periods of rapid growth common during adolescence, followed by periods of apparent inactivity.9 Plexiform neurofibromas extend into surrounding structures including skin, fascia, muscle, bone, and internal organs and, thus, may cause pain. Categorized according to growth into 3 categories (superficial, displacing, and invasive), these tumors can be measured volumetrically with MRI. Displacing and invasive plexiform neurofibromas pose the largest threat because of their ability to transform into malignant peripheral nerve sheath tumors (MPNSTs).

MRI can now be used to characterize the superficial or invasive nature of plexiform neurofibromas. In clinical trials, volumetric measurement allows practitioners to determine if new therapeutic agents are halting the growth of lesions that are invasive or inoperable. The results of such studies will prove beneficial given the current standard of care for plexiform neurofibromas. Symptomatic plexiform neurofibromas can be treated surgically, but their diffuse infiltrative nature often precludes complete resection. There have been reports that resection of small and medium superficial plexiform neurofibromas occurring in childhood may prevent complications associated with these lesions later in life.¹⁵ Recent volumetric MRI analyses performed by Dombi et al¹⁶ confirmed that plexiform neurofibromas grow more quickly in young children. Thus, it may prove beneficial to remove superficial plexiform neurofibromas at an earlier age. Friedrich et al¹⁷ reported that early surgical intervention was tolerated well by 7 children with NF1, and during a 3-year clinical and radiologic follow-up there was no evidence of tumor regrowth. However, the risk of neurologic deficit associated with removal of these tumors still guides the current clinical practice of monitoring for signs of MPNST transformation, and additional research is necessary before new recommendations are warranted.

Malignant Peripheral Nerve Sheath Tumors

Patients with NF1 harbor a 10% lifetime risk of developing a highly aggressive spindle cell sarcoma termed MPNST.¹⁸ Typically MPNSTs arise from preexisting plexiform neurofibromas; however, King et al19 documented that 36% of 30 patients from a cohort of 1475 developed MPNSTs without a previous history of plexiform neurofibromas. Patients with MPNSTs commonly present with pain and neurologic deficits. Recent experience with fluorodeoxyglucose positron emission tomography (FDG-PET) imaging has proven it to be a sensitive and specific test to differentiate benign plexiform neurofibromas from MPNSTs.^{20,21} In addition, although tumor grade and histopathology correlate poorly with prognosis, FDG-PET measurements of MPNSTs are significantly related to survival.²² MPNSTs are frequently resistant to therapy and frequently metastasize and have a poor overall prognosis. Standard of care for MPNSTs typically consists of wide surgical excision with postoperative radiotherapy. Although this regimen does not improve long-term survival rates, it does delay the time to local recurrence.23 The use of chemotherapy as a second adjuvant option in the treatment of MPNSTs remains controversial.24

Neurofibromatous Neuropathy

It is important to distinguish the sensorimotor deficits occurring as a result of multiple spinal neurofibromas from those of neurofibromatous neuropathy, which affects 1.3% of patients with NF1.25 Although a rare manifestation of NF1, this distal, symmetrical neuropathy is characterized clinically by the early development of large numbers of cutaneous and subcutaneous neurofibromas. In contrast to the neuropathy associated with neurofibromatosis type 2, the neurofibromatous neuropathy associated with NF1 has been documented as primarily a sensory deficit with no evidence of clinical or neurophysiologic deterioration. It is recommended that neurophysiologic studies be performed on patients with evidence of peripheral neuropathy. All possible causes of peripheral neuropathy must been ruled out before diagnosing neurofibromatous neuropathy in a patient with NF1.25

Skeletal Dysplasia

Osseous lesions in patients with NF1 include short stature, dystrophic scoliosis, tibial pseudoarthrosis, and sphenoid wing dysplasia. As many as 14% of patients with NF1 are 2 SDs below the mean height for their age.¹⁰ Scoliosis affects 10% to 26% of patients with NF1, and children should undergo yearly spinal examination.²⁶ A brace can be used to prevent progression of the disease in mild cases. For more severe cases, corrective surgery may be necessary. Dystrophic scoliosis, the most severe form, is marked by early onset, rapid progression, and the need for early spinal fusion.²⁷ This severe form occurs in fewer than 10% of people with NF1 and scoliosis but can cause spinal cord compression.^{28,29} Neurologic complications resulting from spinal cord compression include, but are not limited to, limb paralysis and myelopathic symptoms such as bowel and bladder dys-function. $^{\scriptscriptstyle 30}$

Another distinctive osteopathy of NF1 is sphenoid wing dysplasia, which typically presents as a unilateral defect affecting the orbital plate and frontal bone.³¹ Sphenoid wing dysplasia is most often detected in asymptomatic individuals on careful physical examination followed by radiographic studies. Some patients with sphenoid wing dysplasia have pulsating enophthalmos with cerebral herniation into the orbit.¹⁰ Long-bone dysplasia, such as congenital tibial dysplasia with pseudoarthrosis, is also seen with NF1 (see Fig 2). Identified in infancy, congenital tibial dysplasia presents as anterolateral bowing of a leg. The bone displays cortical thinning, which predisposes affected individuals to pathologic fractures on weight-bearing within the first vear of life.32 Repeated fracture and failure to heal can result in a pseudoarthrosis (false joint).

Pseudoarthroses typically respond poorly to surgery, in part because of an attenuated healing response secondary to localized osteopenia, and some patients require limb amputation. Early therapy with bisphosphonates has yielded positive results.²⁶ In addition to localized osteopenia, patients with NF1 exhibit an overall decrease in bone mineral density. Peak bone mass is the most important determinant for adult bone health, and this generalized osteopenia may predispose individuals to osteoporosis and fracture later in life.^{26,33} Starting children on exercise regimens aimed at improving bone acquisition may be warranted.³³

Optic Pathway Gliomas

OPGs, typically low-grade pilocytic astrocytomas, are the most common type of intracranial malignancy in patients with NF1.34 Compared with sporadic OPGs, NF1associated OPGs are located most often along the optic nerve (see Fig 2), whereas sporadic OPGs are more frequently chiasmal or postchiasmal.³⁵ OPGs are found in \sim 15% of children with NF1 and usually arise in the first decade of life. Most NF1-associated OPGs have a benign course,³⁶ and only one third to one half of patients with NF1 with an OPG develop visual symptoms.37 Symptomatic OPGs can cause proptosis, visual loss, and precocious puberty resulting from hypothalamic encroachment.¹⁰ When compared with symptoms associated with sporadic OPGs, the symptoms of NF1-associated OPGs more commonly manifest as precocious puberty, whereas signs of intracranial pressure are less common. Precocious puberty is seen in 12% to 40% of children with chiasmal tumors, and clinicians should keep accurate growth charts, because increased linear growth is often the first sign.35 Children often do not complain of vision loss, and an annual ophthalmologic examination by an experienced ophthalmologist is a crucial part of management, especially for children <6 years of age.³⁴ These children are at greatest risk for developing OPGs, and children >6 years of age who have not been diagnosed with OPG can be followed by routine ophthalmologic examination less frequently. Baseline MRI to detect asymptomatic OPGs is not warranted.35 Yearly neuroophthalmologic observation is the accepted management protocol for lesions that present asymptomatically.

Progressive disease is less common than in sporadic OPGs, and initiation of treatment should only be considered for patients with ocular or endocrinologic symptoms and signs.³⁵ The current first-line therapy for aggressive NF1-associated OPG includes a baseline MRI for characterization of growth rate and chemotherapy with the combination of carboplatin and vincristine.³⁸ Radiation therapy, although historically effective in controlling OPG growth after progression, is discouraged for children with NF1 because of the increased risk of radiation-induced second malignancies and vascular stenosis.³⁹

Gliomas also occur in the brainstem, diencephalon, and cerebellum in up to 3.5% of patients with NF1.^{9,40} Compared with brainstem gliomas in the general population, lesions in the NF1 population frequently present with a more indolent course and may regress spontaneously. They can manifest occasionally as high-grade astrocytomas, and for this reason we recommend MRI follow-up studies to characterize growth patterns for aggressive nonoptic glial tumors and tumor-like masses in patients with NF1.^{9,40} Surgical treatment is not recommended unless the lesion exhibits rapid growth or the patient's clinical state deteriorates. As with OPGs, tumor location dictates an individualized surgical approach when necessary.

Cardiovascular Abnormalities

Cardiovascular manifestations of NF1 include congenital heart disease, vasculopathy, and hypertension. Coronary heart disease occurs at a higher-than-expected frequency compared with that in the general population, with pulmonary artery stenosis representing 25% of these malformations.⁴¹ At diagnosis, children should undergo a thorough cardiac examination with auscultation and blood pressure measurement. Any murmur should be evaluated by a cardiologist and examined by echocardiography.⁴¹

NF1 vasculopathy includes stenoses, aneurysms, and arteriovenous malformations and is the second leading cause of death in this population.⁴² Vasculopathy usually attacks the arterial system, and renal artery stenosis is the most common manifestation, occurring in at least 1% of patients with NF1. Renal arteriography is indicated for any patient with hypertension and NF1.41 Cerebrovascular disease, especially in younger patients, usually results from stenoses or occlusions and is diagnosed most often in children with a clinical picture of weakness, involuntary movements, headaches, or seizures secondary to ischemia. It is important to note that any patient who presents with sudden-onset neurologic deficit should be evaluated for cerebrovascular disease.⁴¹ Histologically, vascular lesions show fibromuscular dysplasia with intimal thickening and proliferation of Schwann cells without atherosclerosis.41,42

Hypertension is significantly associated with mortality in the NF1 population, and blood pressure should be checked annually with a target of <140/90 mm Hg.^{9,41} Renal artery stenosis is the most common cause, espe-

cially in the pediatric population. However, coarctation of the aorta and pheochromocytoma represent important differentials. Pheochromocytomas occur at a frequency of 0.1% to 5.7%. Most (90%) are benign and typically occur in the adult population.43 However, because of the risk of malignancy, any patient with hypertension, especially paroxysmal hypertension or with symptoms of catecholamine excess such as headache, sweating, palpitations, or anxiety, should undergo measurement of 24-hour urinary excretion of total plus fractionated catecholamines and their metabolites.9,41 Only after the presence of a pheochromocytoma has been biochemically confirmed should MRI be used to localize the tumor.⁴¹ There is an association between pheochromocytomas and carcinoid tumors, usually of the duodenum, and the presence of one should prompt the clinician to seek the other.9,41

Neurocognitive Deficits

Neurocognitive deficits are the most frequently reported complication of NF1. Children with NF1 should undergo neuropsychological assessments as soon as possible for educational planning.⁴⁴ Learning deficits in children with NF1 may include visuospatial and visuomotor deficits and language disorders. In addition to the specific nonverbal and verbal language deficits seen in 30% to 65% of children with NF1, both fine and gross motorcoordination deficits are common.^{45,46}

The cognitive phenotype of NF1 is marked by a higher incidence of attention-deficit/hyperactivity disorder (ADHD), autism spectrum disorders, behavioral abnormalities, and psychosocial issues. In an assessment of the frequency and severity of specific cognitive deficits in children with NF1, Hyman et al⁴⁵ showed that patients were 3 times more likely to meet the Diagnostic and Statistical Manual of Mental Disorders, Fourth Edition criteria for ADHD than their siblings. Under experienced supervision, children with ADHD typically respond well to methylphenidate.47 In addition, cognitive behavioral therapy can be helpful. Patients with NF1 usually show IQ levels in the low-average range, and the frequency of mental retardation is increased among these individuals.48 Children with NF1 should be followed by a specialneeds coordinator who maintains a close relationship with teachers, educational psychologists, occupational therapists, and pediatricians. To ensure proper support, yearly assessments of the child's ability to focus on an activity, social interaction, and fine and gross motor skills should be made.9

On MRI, children with NF1 frequently harbor hyperintense regions on T₂-weighted sequences, sometimes termed "unidentified bright objects" (UBOs). UBOs are sometimes difficult to distinguish from non–contrastenhancing low-grade gliomas. Initially, UBOs were proposed as radiologic biomarkers for cognitive disabilities in children with NF1; however, recent studies have challenged this view.^{49,50}

Genetics and Genetic Testing

All individuals with NF1 are born with 1 functional and 1 nonfunctional (mutated) copy of the *NF1* gene in

every cell in their body.³ Approximately half of all NF1 cases are diagnosed without a known family history and are thought to represent new mutations. It is estimated that 80% of newly occurring nondeletion *NF1* mutations are paternal in origin.⁵¹ A hallmark feature of NF1 is the variable expression of clinical manifestations, which makes counseling and prognostic determinations difficult. The condition arises from a germ-line mutation in the *NF1* gene located on chromosome 17q11.2.⁵²⁻⁵⁴

Mosaic NF1, a variation of NF1 initially termed "segmental neurofibromatosis" by Riccardi and Eichner,55 results from early somatic mutations and can present with a wide range of clinical features. Because of the varying degrees of mosaicism, Ruggieri and Huson⁵⁶ categorized individuals with mosaic NF1 into 1 of 3 groups: (1) mild generalized disease; (2) localized disease; and (3) pure gonadal mosaicism. Individuals who are mosaic for NF1 are at a lower risk of developing severe medical complications.57 There are clinical conditions that overlap with the NF1 phenotype but are not yet fully understood at the molecular level: familial café-au-lait spots and familial spinal neurofibromatosis.57 Recently, mutations in the SPRED1 gene were found in several families segregating autosomal dominant multiple café-au-lait spots.58

Approximately 5% of patients with NF1 have a deletion of the entire, or nearly entire, NF1 gene. These patients display a more severe phenotype, including earlier onset, large load of neurofibromas, greater likelihood of cognitive deficiency, dysmorphic facial features, increased risk of malignancy, and connective tissue involvement, with joint laxity, hyperextensible skin, and mitral valve prolapse. Echocardiography to screen for mitral valve prolapse should be considered for individuals with NF1 microdeletions.⁵⁹

Genetic testing in NF1 is challenging because of the large number of possible mutations in the large gene. Linkage analysis can be offered but is not helpful for sporadically affected individuals.⁶⁰ Messiaen et al⁶¹ showed that use of a set of complementary techniques permits detection of ~95% of mutations in patients who fulfill diagnostic criteria. GeneTests (www.genetests. org), a publicly funded Web site, accepts and displays listings of commercial and research laboratories that conduct *NF1* gene testing.

Neurofibromin

The protein product of the *NF1* gene (neurofibromin) is a cytoplasmic protein that is 2818 amino acids long. Because patients with NF1 are prone to developing benign and malignant tumors, neurofibromin is hypothesized to function as a tumor suppressor or negative growth regulator. In this regard, neurofibromin normally limits cell growth, and its absence or reduced expression leads to increased cell growth. Analysis of the predicted sequence of neurofibromin revealed that it likely functions as a negative regulator of Ras, a key intracellular signaling protein that is important for regulating cell growth and survival. Neurofibromin inhibits the activity of Ras GTPase proteins by catalyzing the hydrolysis of active guanosine triphosphate–bound Ras

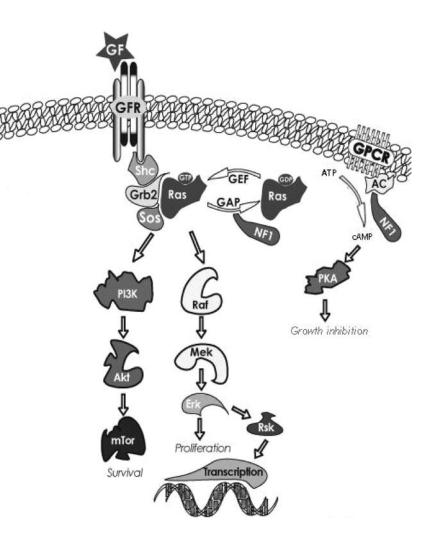

FIGURE 3

NF1 results in aberrant neurofibromin function and dysregulation of multiple signaling pathways in multiple cell types. GF indicates growth factor; GPCR, G-protein–coupled receptor; GFR, growth factor receptor. All other signaling cascade components are listed in their standard notation.

to inactive guanosine diphosphate–bound Ras (see Fig 3). Loss of neurofibromin results in unopposed Ras activity and constitutive downstream signaling and increased cell growth.^{57,62} Deregulated Ras activity leads to activation of several important downstream signaling intermediates, including the mammalian target of rapamycin (mTOR) protein. In addition to regulating Ras, neurofibromin also functions to positively regulate cyclic adenosine monophosphate (AMP) levels.^{63,64} Increased cyclic AMP levels are associated with reduced cell growth, likely through interference with multiple mitogenic signaling pathways.

NOVEL THERAPIES

New therapies for NF1-associated tumors can be grouped into those that target "deregulated" signaling pathways within *NF1*-deficient tumor cells or those that target stromal contributions from $NF1^{+/-}$ cells in the tumor microenvironment. In addition, strategies based on correcting Ras signaling are currently being proposed for the treatment of cognitive deficits in children with NF1.

Targeting Tumor Cells

Because neurofibromin functions as a Ras inhibitor, initial treatment studies focused on Ras inhibitors. Tipifarnib is a farnesyl protein transferase inhibitor, which inhibits the farnesylation and geranylgeranylation of Ras required for its translocation to the cell membrane and subsequent activation.⁶⁵ A phase I trial with tipifarnib conducted in children with either refractory solid tumors or NF1 plexiform neurofibromas was completed recently, and the drug was well tolerated in children and adults at a similar maximum tolerated dose. A phase II trial of tipifarnib in patients with NF1-associated plexiform neurofibroma is ongoing.⁶⁵

Because neurofibromin regulates mTOR signaling, the use of rapamycin and related analogs are being considered for the treatment of tumors in individuals with NF1. Rapamycin was first described as an immunosuppressive drug that bound its target FKBP12, a suppressor of mTOR signaling. Excitement for the use of rapamycin was fueled recently by the report that oral rapamycin caused regression of subependymal giant-cell astrocytomas in a small number of patients with tuberous sclerosis complex.⁶⁶

Targeting Stromal Contributions

Antihistaminic agents such as ketotifen fumarate were used initially to treat plexiform neurofibromas on the basis of the idea that mast cells may contribute to neurofibroma growth. Unfortunately, the results from this trial⁶⁷ have been difficult to assess, considering that entry and outcome criteria were not clearly defined. Although this and subsequent trials were largely considered to be ineffective, patients reported some subjective symptomatic relief.^{67,68}

Plexiform neurofibromas maintain a robust vascular supply, suggesting that chemotherapeutic agents that target the tumor vasculature might be effective. α -Interferon was first evaluated in a large phase II trial; however, after 18 months of treatment there was tumor stabilization, but very few patients reported decreased tumor size. AZD2171 is a small-molecule inhibitor of the vascular endothelial growth factor receptor (VEGFR) family of receptor-tyrosine kinases.⁶⁹ The VEGFR family and its ligands are primarily known for their role as mediators of angiogenesis. Other angiogenesis inhibitors, such as thalidomide, have shown promise in the treatment of MPNSTs.⁷⁰ AZD2171 is currently undergoing phase I study in patients with NF1 with plexiform neurofibromas and spinal neurofibromas.

Pirfenidone (5-methyl-1-phenyl-2-[1H]-pyridone) is an antifibrotic agent aimed at reducing the activities of cytokines released by fibroblasts in proximity of the neurofibromas, thereby crippling neurofibromas' cellular support network (fibroblasts, mast cells, etc).^{71,72} An open-label phase II trial of oral pirfenidone in 24 patients with NF1 was completed recently; 4 patients showed tumor regression, 3 patients had disease progression, and 17 patients had stabilization of disease.⁷¹ This drug is currently undergoing evaluation in a phase II clinical trial in pediatric patients with NF1 and recurrent/progressive plexiform neurofibromas, as well as in adult patients with spinal neurofibromas.

New Treatment for Learning Disabilities

Recent clinical studies by Li et al⁷³ revealed a reversal of the cognitive deficits associated with NF1 after treatment of $nf^{+/-}$ mice with lovastatin. The p21/Ras/mitogenactivated protein kinase (MAPK) biochemical pathway plays a common pathophysiologic role underlying the cognitive deficits seen in patients with NF1, and it is thought that lovastatin lowers the abnormally increased levels of p21/Ras in the $nf1^{+/-}$ mice. After treatment with lovastatin, $nf1^{+/-}$ mice performed equally as well as wild-type mice on various spatial, behavioral, and learning tasks. The $nf^{+/-}$ mice receiving placebo or no treatment performed significantly lower on these tasks, signaling that the cognitive phenotype of $nf^{+/-}$ mice had been reversed.⁷³

FUTURE DIRECTIONS

The past decade has seen major advancements in the field, thanks in large part to more than \$200 million committed to neurofibromatosis research by the US Army's Congressionally Directed Medical Research Program for Neurofibromatosis. As well as supporting basic and translational research, this program has established the first multicenter NF Clinical Trials Consortium. The consortium's first NF1 phase II trials will begin in 2008 by testing rapamycin and sorafenib in plexiform tumors and lovastatin in NF1-related learning disabilities.⁷⁴

In looking to the future treatment and management of this multifaceted disease, it will be important to maintain the momentum of the past decade's advances and translate these advances to better patient care. The CTF has taken a lead in this arena. On the basis of its 2006 neurofibromatosis research landscape, which analyzed research expenditures in the previous decade, the CTF hosted a strategic planning forum to set forth priorities and identify critical gaps in research.⁷⁴

One gap lay between mouse models and phase II trials, with no organized preclinical pipeline of candidate neurofibromatosis drugs. The CTF has addressed this gap with the development of the Drug Discovery Initiative Awards program, which offers seed funding to support drug screens, and a larger Neurofibromatosis Preclinical Consortium, which joins the forces of top neurofibromatosis research centers to drive the most promising drugs forward toward clinical testing.

There was also a lack of central information as to neurofibromatosis clinics' level of care. Therefore, the CTF Clinical Care Advisory Board established the CTF NF Clinic Network, which includes principles of operation for a neurofibromatosis clinic.⁷⁴ Many of the clinical guidelines presented in this review derive from the current published recommended consensus guidelines for neurofibromatosis clinical care endorsed by the CTF. All neurofibromatosis clinics in the United States may apply for inclusion in the network by consulting the CTF Web site (www.ctf.org). A CTF NF Clinic Network database is being developed to help identify and recruit participants for future clinical trials and to help identify best practices for neurofibromatosis clinical care so they may be widely shared.

CONCLUSIONS

The current management of NF1 focuses on genetic counseling and symptomatic treatment of specific complications. Despite early encouraging results from potential pharmacologic- and biological-based therapies, new modes of therapeutic development are needed to move the field forward. Although clinical trials are the gold standard of therapeutic testing, there is significant interest in using small-animal models of NF1-associated clinical features. Preclinical models of NF1 will allow investigators to more rapidly screen potential molecularly targeted agents for specific diseases or stages of disease.75 Small-animal genetically engineered NF1 mouse models can be used in conjunction with small-animal imaging modalities to allow investigators to follow disease progression in a clinically relevant manner. In fact, even robust small-animal mouse models exist for NF1-associated learning disabilities.76 Ultimately, the rapid emergence of new molecular targets in NF1 coupled with the use of small-animal models will allow treatment to progress beyond symptomatic confines.

ACKNOWLEDGMENTS

We thank Melanie Fridl Ross, MSJ, ELS, for editing the manuscript and Dr Kim Hunter-Schaedle, Chief Scientific Officer, and Dr Gina Agiostratidou, Scientific Program Manager, of the CTF for review and suggestions.

REFERENCES

- 1. Huson SM, Harper PS, Compston DA. Von Recklinghausen neurofibromatosis: a clinical and population study in southeast Wales. *Brain*. 1988;111(pt 6):1355–1381
- Gutmann DH, Aylsworth A, Carey JC, et al. The diagnostic evaluation and multidisciplinary management of neurofibromatosis 1 and neurofibromatosis 2. JAMA. 1997;278(1):51–57
- Friedman JM, Riccardi VM. Clinical and epidemiological features. In: *Neurofibromatosis: Phenotype, Natural History, and Pathogenesis.* 3rd ed. Baltimore, MD: Johns Hopkins University Press; 1999:29–86
- Reynolds RM, Browning GG, Nawroz I, Campbell IW. Von Recklinghausen's neurofibromatosis: neurofibromatosis type 1. *Lancet.* 2003;361(9368):1552–1554
- National Institutes of Health Consensus Development Conference Statement: neurofibromatosis. Bethesda, Md., USA, July 13–15, 1987. *Neurofibromatosis*. 1988;1(3):172–178
- Szudek J, Evans DG, Friedman JM. Patterns of associations of clinical features in neurofibromatosis 1 (NF1). *Hum Genet*. 2003;112(3):289–297
- Children's Tumor Foundation. Diagnosis of NF1. Available at: www.ctf.org/about-nf/diagnosis-of-nf1. Accessed January 2, 2008
- Korf BR. Clinical features and pathobiology of neurofibromatosis 1. J Child Neurol. 2002;17(8):573–577; discussion 602–604, 646–651
- Ferner RE, Huson SM, Thomas N, et al. Guidelines for the diagnosis and management of individuals with neurofibromatosis 1. J Med Genet. 2007;44(2):81–88
- Friedman JM. Neurofibromatosis 1: clinical manifestations and diagnostic criteria. J Child Neurol. 2002;17(8):548–554; discussion 571–572, 646–651
- Muir D, Neubauer D, Lim IT, Yachnis AT, Wallace MR. Tumorigenic properties of neurofibromin-deficient neurofibroma Schwann cells. *Am J Pathol.* 2001;158(2):501–513
- Le LQ, Parada LF. Tumor microenvironment and neurofibromatosis type I: connecting the GAPs. *Oncogene*. 2007;26(32): 4609-4616
- 13. Scheithauer BW, Woodruff JM, Erlandson RA. *Tumors of the Peripheral Nervous System*. Washington, DC: Armed Forces Institute of Pathology; 1999
- Poyhonen M, Leisti EL, Kytola S, Leisti J. Hereditary spinal neurofibromatosis: a rare form of NF1? J Med Genet. 1997; 34(3):184–187
- Mautner VF, Hartmann M, Kluwe L, Friedrich RE, Funsterer C. MRI growth patterns of plexiform neurofibromas in patients with neurofibromatosis type 1. *Neuroradiology*. 2006;48(3): 160–165
- Dombi E, Solomon J, Gillespie AJ, et al. NF1 plexiform neurofibroma growth rate by volumetric MRI: relationship to age and body weight. *Neurology*. 2007;68(9):643–647
- Friedrich RE, Schmelzle R, Hartmann M, Funsterer C, Mautner VF. Resection of small plexiform neurofibromas in neurofibromatosis type 1 children. *World J Surg Oncol.* 2005;3(1):6
- Evans DG, Baser ME, McGaughran J, Sharif S, Howard E, Moran A. Malignant peripheral nerve sheath tumours in neurofibromatosis 1. J Med Genet. 2002;39(5):311–314
- King AA, Debaun MR, Riccardi VM, Gutmann DH. Malignant peripheral nerve sheath tumors in neurofibromatosis 1. *Am J Med Genet.* 2000;93(5):388–392

- Fisher MJ, Basu S, Dombi E, et al. The role of [¹⁸F]fluorodeoxyglucose positron emission tomography in predicting plexiform neurofibroma progression. *J Neurooncol.* 2008; 87(2):165–171
- Ferner RE, Golding JF, Smith M, et al. [¹⁸F]2-fluoro-2-deoxy-D-glucose positron emission tomography (FDG PET) as a diagnostic tool for neurofibromatosis 1 (NF1) associated malignant peripheral nerve sheath tumours (MPNSTs): a long-term clinical study. *Ann Oncol.* 2008;19(2):390–394
- 22. Brenner W, Friedrich RE, Gawad KA, et al. Prognostic relevance of FDG PET in patients with neurofibromatosis type-1 and malignant peripheral nerve sheath tumours. *Eur J Nucl Med Mol Imaging*. 2006;33(4):428–432
- Gachiani J, Kim D, Nelson A, Kline D. Surgical management of malignant peripheral nerve sheath tumors. *Neurosurg Focus*. 2007;22(6):E13
- 24. Carli M, Ferrari A, Mattke A, et al. Pediatric malignant peripheral nerve sheath tumor: the Italian and German Soft Tissue Sarcoma Cooperative Group. *J Clin Oncol.* 2005;23(33): 8422–8430
- Ferner RE, Hughes RAC, Hall SM, Upadhyaya M, Johnson MR. Neurofibromatous neuropathy in neurofibromatosis 1 (NF1). *J Med Genet.* 2004;41(11):837–841
- Dulai S, Briody J, Schindeler A, North KN, Cowell CT, Little DG. Decreased bone mineral density in neurofibromatosis type 1: results from a pediatric cohort. *J Pediatr Orthop.* 2007;27(4): 472–475
- Yilmaz K, Ozmen M, Bora Goksan S, Eskiyurt N. Bone mineral density in children with neurofibromatosis 1. *Acta Paediatr.* 2007;96(8):1220–1222
- Riccardi V. Skeletal system. In: *Neurofibromatosis: Phenotype, Natural History, and Pathogenesis.* 3rd ed. Baltimore, MD: Johns Hopkins University Press; 1999:250–273
- Akbarnia BA, Gabriel KR, Beckman E, Chalk D. Prevalence of scoliosis in neurofibromatosis. *Spine*. 1992;17(8 suppl): S244–S248
- Duhem-Tonnelle V, Vinchon M, Defachelles AS, Cotten A, Dhellemmes P. Mature neuroblastic tumors with spinal cord compression: report of five pediatric cases. *Childs Nerv Syst.* 2006;22(5):500–505
- Alwan S, Tredwell SJ, Friedman JM. Is osseous dysplasia a primary feature of neurofibromatosis 1 (NF1)? *Clin Genet*. 2005;67(5):378–390
- Alwan S, Armstrong L, Joe H, Birch PH, Szudek J, Friedman JM. Associations of osseous abnormalities in neurofibromatosis

 Am J Med Genet A. 2007;143A(12):1326–1333
- Stevenson DA, Moyer-Mileur LJ, Murray M, et al. Bone mineral density in children and adolescents with neurofibromatosis type 1. J Pediatr. 2007;150(1):83–88
- Rosser T, Packer RJ. Intracranial neoplasms in children with neurofibromatosis 1. *J Child Neurol.* 2002;17(8):630–637; discussion 646–651
- Listernick R, Ferner RE, Liu GT, Gutmann DH. Optic pathway gliomas in neurofibromatosis-1: controversies and recommendations. *Ann Neurol.* 2007;61(3):189–198
- Listernick R, Charrow J, Gutmann DH. Intracranial gliomas in neurofibromatosis type 1. Am J Med Genet. 1999;89(1):38–44
- Listernick R, Charrow J, Greenwald M, Mets M. Natural history of optic pathway tumors in children with neurofibromatosis type 1: a longitudinal study. *J Pediatr.* 1994;125(1):63–66
- Packer RJ, Ater J, Allen J, et al. Carboplatin and vincristine chemotherapy for children with newly diagnosed progressive low-grade gliomas. *J Neurosurg.* 1997;86(5):747–754
- Singhal S, Birch JM, Kerr B, Lashford L, Evans DG. Neurofibromatosis type 1 and sporadic optic gliomas. *Arch Dis Child*. 2002;87(1):65–70
- 40. Cakirer S, Karaarslan E. Spontaneous involution of a non-optic

astrocytoma in neurofibromatosis type I: serial magnetic resonance imaging evaluation. *Acta Radiol.* 2004;45(6):669–673

- Friedman JM, Arbiser J, Epstein JA, et al. Cardiovascular disease in neurofibromatosis 1: report of the NF1 Cardiovascular Task Force. *Genet Med.* 2002;4(3):105–111
- 42. Oderich GS, Sullivan TM, Bower TC, et al. Vascular abnormalities in patients with neurofibromatosis syndrome type I: clinical spectrum, management, and results. *J Vasc Surg.* 2007; 46(3):475–484
- Karagiannis A, Mikhailidis DP, Athyros VG, Harsoulis F. Pheochromocytoma: an update on genetics and management. *Endocr Relat Cancer*. 2007;14(4):935–956
- 44. Ozonoff S. Cognitive impairment in neurofibromatosis type 1. *Am J Med Genet.* 1999;89(1):45–52
- Hyman SL, Shores A, North KN. The nature and frequency of cognitive deficits in children with neurofibromatosis type 1. *Neurology*. 2005;65(7):1037–1044
- Hofman KJ, Harris EL, Bryan RN, Denckla MB. Neurofibromatosis type 1: the cognitive phenotype. *J Pediatr*. 1994;124(4): S1–S8
- Mautner VF, Kluwe L, Thakker SD, Leark RA. Treatment of ADHD in neurofibromatosis type 1. *Dev Med Child Neurol*. 2002; 44(3):164–170
- Acosta MT, Gioia GA, Silva AJ. Neurofibromatosis type 1: new insights into neurocognitive issues. *Curr Neurol Neurosci Rep.* 2006;6(2):136–143
- 49. Hyman SL, Gill DS, Shores EA, et al. Natural history of cognitive deficits and their relationship to MRI T2-hyperintensities in NF1. *Neurology*. 2003;60(7):1139–1145
- Feldmann R, Denecke J, Grenzebach M, Schuierer G, Weglage J. Neurofibromatosis type 1: motor and cognitive function and T2-weighted MRI hyperintensities. *Neurology*. 2003;61(12): 1725–1728
- Stephens K, Kayes L, Riccardi VM, Rising M, Sybert VP, Pagon RA. Preferential mutation of the neurofibromatosis type 1 gene in paternally derived chromosomes. *Hum Genet.* 1992;88(3): 279–282
- 52. Viskochil D, Buchberg AM, Xu G, et al. Deletions and a translocation interrupt a cloned gene at the neurofibromatosis type 1 locus. *Cell.* 1990;62(1):187–192
- 53. Wallace MR, Marchuk DA, Andersen LB, et al. Type 1 neurofibromatosis gene: identification of a large transcript disrupted in three NF1 patients. *Science*. 1990;249(4965):181–186
- Cawthon RM, Weiss R, Xu GF, et al. A major segment of the neurofibromatosis type 1 gene: cDNA sequence, genomic structure, and point mutations. *Cell.* 1990;62(1):193–201
- Riccardi VM, Eichner JE. Neurofibromatosis: Phenotype, Natural History, and Pathogenesis. Baltimore, MD: Johns Hopkins University Press; 1986
- Ruggieri M, Huson SM. The clinical and diagnostic implications of mosaicism in the neurofibromatoses. *Neurology*. 2001; 56(11):1433–1443
- Viskochil D. Genetics of neurofibromatosis 1 and the NF1 gene. J Child Neurol. 2002;17(8):562–570; discussion 571–572, 646–651
- Brems H, Chmara M, Sahbatou M, et al. Germline loss-offunction mutations in SPRED1 cause a neurofibromatosis 1-like phenotype. *Nat Genet*. 2007;39(9):1120–1126
- Mensink KA, Ketterling RP, Flynn HC, et al. Connective tissue dysplasia in five new patients with NF1 microdeletions: further expansion of phenotype and review of the literature. J Med Genet. 2006;43(2):e8

- Thomson SA, Fishbein L, Wallace MR. NF1 mutations and molecular testing. *J Child Neurol.* 2002;17(8):555–561; discussion 571–572, 646–651
- 61. Messiaen LM, Callens T, Mortier G, et al. Exhaustive mutation analysis of the NF1 gene allows identification of 95% of mutations and reveals a high frequency of unusual splicing defects. *Hum Mutat.* 2000;15(6):541–555
- 62. Yunoue S, Tokuo H, Fukunaga K, et al. Neurofibromatosis type I tumor suppressor neurofibromin regulates neuronal differentiation via its GTPase-activating protein function toward Ras. J Biol Chem. 2003;278(29):26958–26969
- Dasgupta B, Dugan LL, Gutmann DH. The neurofibromatosis l gene product neurofibromin regulates pituitary adenylate cyclase-activating polypeptide-mediated signaling in astrocytes. *J Neurosci.* 2003;23(26):8949–8954
- 64. Guo HF, Tong J, Hannan F, Luo L, Zhong Y. A neurofibromatosis-1-regulated pathway is required for learning in *Drosophila. Nature.* 2000;403(6772):895–898
- 65. Widemann BC, Salzer WL, Arceci RJ, et al. Phase I trial and pharmacokinetic study of the farnesyltransferase inhibitor tipifarnib in children with refractory solid tumors or neurofibromatosis type I and plexiform neurofibromas. *J Clin Oncol.* 2006; 24(3):507–516
- Franz DN, Leonard J, Tudor C, et al. Rapamycin causes regression of astrocytomas in tuberous sclerosis complex. *Ann Neurol.* 2006;59(3):490–498
- Riccardi VM. A controlled multiphase trial of ketotifen to minimize neurofibroma-associated pain and itching. *Arch Dermatol.* 1993;129(5):577–581
- Riccardi VM. Mast-cell stabilization to decrease neurofibroma growth: preliminary experience with ketotifen. *Arch Dermatol.* 1987;123(8):1011–1016
- 69. Batchelor TT, Sorensen AG, di Tomaso E, et al. AZD2171, a pan-VEGF receptor tyrosine kinase inhibitor, normalizes tumor vasculature and alleviates edema in glioblastoma patients. *Cancer Cell*. 2007;11(1):83–95
- Gupta A, Cohen BH, Ruggieri P, Packer RJ, Phillips PC. Phase I study of thalidomide for the treatment of plexiform neurofibroma in neurofibromatosis 1. *Neurology*. 2003;60(1):130–132
- Babovic-Vuksanovic D, Ballman K, Michels V, et al. Phase II trial of pirfenidone in adults with neurofibromatosis type 1. *Neurology*. 2006;67(10):1860–1862
- Babovic-Vuksanovic D, Petrovic L, Knudsen BE, et al. Survival of human neurofibroma in immunodeficient mice and initial results of therapy with pirfenidone. *J Biomed Biotechnol.* 2004; 2004(2):79–85
- 73. Li W, Cui Y, Kushner SA, et al. The HMG-CoA reductase inhibitor lovastatin reverses the learning and attention deficits in a mouse model of neurofibromatosis type 1. *Curr Biol.* 2005; 15(21):1961–1967
- 74. Children's Tumor Foundation. How can we accelerate progress in neurofibromatosis research? Strategic planning to set future directions. Available at: www.ctf.org/pdf/professionals/ STRAT_PLAN_WEBPAGE.pdf. Accessed January 14, 2008
- Gutmann DH, Hunter-Schaedle K, Shannon KM. Harnessing preclinical mouse models to inform human clinical cancer trials. J Clin Invest. 2006;116(4):847–852
- 76. Silva AJ, Elgersma Y, Friedman E, Stern J, Kogan J. A mouse model for learning and memory defects associated with neurofibromatosis type I. *Pathol Biol (Paris)*. 1998;46(9):697–698

Neurofibromatosis Type 1 Revisited Virginia C. Williams, John Lucas, Michael A. Babcock, David H. Gutmann, Bruce

Virginia C. Williams, Jo	hn Lucas, Michael A. Babcock, David H. Gutmann, Bruce Korf and Bernard L. Maria <i>Pediatrics</i> 2009;123;124-133 DOI: 10.1542/peds.2007-3204			
DOI: 10.1342/peds.2007-5204				
Updated Information & Services	including high-resolution figures, can be found at: http://www.pediatrics.org/cgi/content/full/123/1/124			
References	This article cites 70 articles, 29 of which you can access for free at: http://www.pediatrics.org/cgi/content/full/123/1/124#BIBL			
Subspecialty Collections	This article, along with others on similar topics, appears in the following collection(s): Neurology & Psychiatry http://www.pediatrics.org/cgi/collection/neurology_and_psychia try			
Permissions & Licensing	Information about reproducing this article in parts (figures, tables) or in its entirety can be found online at: http://www.pediatrics.org/misc/Permissions.shtml			
Reprints	Information about ordering reprints can be found online: http://www.pediatrics.org/misc/reprints.shtml			

