# Elements of beaked whale anatomy and diving physiology and some hypothetical causes of sonar-related stranding

S.A. Rommel\*, A.M. Costidis\*, A. Fernández+, P.D. Jepson\*, D.A. Pabst^, W.A. McLellan^, D.S. Houser\*\*, T.W. Cranford++, A.L. van Helden^^, D.M. Allen++ and N.B. Barros\*

Contact e-mail: sentiel.rommel@myfwc.com

#### ABSTRACT

A number of mass strandings of beaked whales have in recent decades been temporally and spatially coincident with military activities involving the use of midrange sonar. The social behaviour of beaked whales is poorly known, it can be inferred from strandings and some evidence of at-sea sightings. It is believed that some beaked whale species have social organisation at some scale; however most strandings are of individuals, suggesting that they spend at least some part of their life alone. Thus, the occurrence of unusual mass strandings of beaked whales is of particular importance. In contrast to some earlier reports, the most deleterious effect that sonar may have on beaked whales may not be trauma to the auditory system as a direct result of ensonification. Evidence now suggests that the most serious effect is the evolution of gas bubbles in tissues, driven by behaviourally altered dive profiles (e.g. extended surface intervals) or directly from ensonification. It has been predicted that the tissues of beaked whales are supersaturated with nitrogen gas on ascent due to the characteristics of their deep-diving behaviour. The lesions observed in beaked whales that mass stranded in the Canary Islands in 2002 are consistent with, but not diagnostic of, decompression sickness. These lesions included gas and fat emboli and diffuse multiorgan haemorrhage. This review describes what is known about beaked whale anatomy and physiology and discusses mechanisms that may have led to beaked whale mass strandings that were induced by anthropogenic sonar.

Beaked whale morphology is illustrated using Cuvier's beaked whale as the subject of the review. As so little is known about the anatomy and physiology of beaked whales, the morphologies of a relatively well-studied delphinid, the bottlenose dolphin and a well-studied terrestrial mammal, the domestic dog are heavily drawn on.

KEYWORDS: BEAKED WHALES; STRANDINGS; BOTTLENOSE DOLPHIN; ACOUSTICS; DIVING; RESPIRATION; NOISE; METABOLISM

### INTRODUCTION

Strandings of beaked whales and other cetaceans that are temporally and spatially coincident with military activities involving the use of mid-frequency (1-20kHz) active sonars have become an important issue in recent years (Nascetti et al., 1997; Frantzis, 1998; Anon., 2001; 2002; Balcomb and Claridge, 2001; Jepson et al., 2003; Fernández, 2004; Fernández et al., 2004; 2005; Crum et al., 2005). This review describes the relevant aspects of beaked whale anatomy and physiology and discusses mechanisms that may have led to the mass strandings of beaked whales associated with the use of powerful sonar. The anatomy and physiology of marine mammals are not as well studied as are those of domestic mammals (Pabst et al., 1999) and within the cetacean family of species even less is known about the beaked whales than about the more common delphinids (e.g. the bottlenose dolphin, *Tursiops truncatus*). Furthermore, many of the morphological and physiological principles that are applied to pathophysiological evaluations of marine mammals were developed on small terrestrial mammals such as mice, rats and guinea pigs (e.g. Anon., 2001). Predictions and interpretations of functional morphology, physiology and pathophysiology must therefore be handled cautiously when applied to the relatively large diving mammals (Fig. 1). Interpolation is a relatively accurate procedure, but extrapolation, particularly when it involves several orders of magnitude in size, is less so (K. Schmidt-Nielsen, pers. comm. to S. Rommel).

Beaked whales are considered deep divers based on their feeding habits, deep-water distribution and dive times (Heyning, 1989b; Hooker and Baird, 1999; Mead, 2002). Observations from time-depth recorders on some beaked

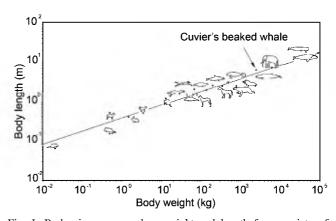

Fig. I. Body size, expressed as weight and length for a variety of mammals. Marine mammals are large when compared to most other mammals and beaked whales are relatively large marine mammals.

<sup>\*</sup> Florida Fish and Wildlife Conservation Commission, Fish and Wildlife Research Institute, Marine Mammal Pathobiology Lab, 3700 54th Ave. South, St. Petersburg, FL 33711, USA.

<sup>+</sup> Unit of Histology and Pathology, Institute for Animal Health, Veterinary School, Universidad de Las Palmas de Gran Canaria, Montaña Cardones, Arucas, Las Palmas, Canary Islands, Spain.

<sup>#</sup> Institute of Zoology, Zoological Society of London, Regent's Park, London, NW1 4RY, UK.

<sup>^</sup> Department of Biology and Marine Biology, University of North Carolina Wilmington, Wilmington, NC 28403, USA.

<sup>\*\*</sup> BIOMIMETICA, 7951 Shantung Drive Santee, CA 92071, USA.

<sup>++</sup> Department of Biology, San Diego State University, San Diego CA, USA.

<sup>^</sup> Museum of New Zealand Te Papa Tongarewa, Wellington, New Zealand.

<sup>++</sup> National Museum of Natural History, Smithsonian Institution, Washington, DC, 20560, USA.

<sup>\*</sup> Mote Marine Laboratory, 1600 Ken Thompson Parkway, Sarasota, FL 34236 USA.

whales have documented dives to 1,267m and submergence times of up to 70min (Baird et al., 2004; Hooker and Baird, 1999; Johnson et al., 2004). Notably, beaked whales spend most of their time (more than 80%) at depth, typically surfacing for short intervals of one hour or less. Virtually no physiological information on beaked whales exists and information on any cetacean larger than the bottlenose dolphin is rare. Given this paucity of data this review relies on information obtained from both terrestrial mammals and other marine mammal species. In particular it draws heavily from the morphology of a well-studied terrestrial mammal, the domestic dog (Canis familiaris) and a relatively wellstudied cetacean, the bottlenose dolphin, referred to herein as Tursiops (Fig. 2). Beaked whale morphology is illustrated using Cuvier's beaked whale (Ziphius cavirostris), further referred to as Ziphius. Ziphius, based on stranding records (they are rarely identified at sea), is the most cosmopolitan of the 21 beaked whale species (within 6 genera: Berardius, Hyperoodon, Indopacetus, Mesoplodon, Tasmacetus and Ziphius) (Baird et al., 2004; Dalebout and Baker, 2001; Mead, 2002; Rice, 1998).

### ANATOMY/PHYSIOLOGY

Before considering the potential mechanism by which sounds may affect beaked whales, it is important to review what is known and can be inferred of their anatomy and physiology.

# External morphology

Aside from dentition and conspecific scarring between males, there are few external morphological differences between the genders of *Ziphius* (Mead, 2002). The head is relatively smooth (Figs 2 and 3) and the average adult total body length is 6.1m (Heyning, 2002). The throats of all beaked whales have a bilaterally paired set of grooves associated with suction feeding (Heyning and Mead, 1996). *Ziphius* bodies are robust and torpedo-like in shape, with

small dorsal fins approximately 1/3 of the distance from the tail to the snout. The relatively short flippers can be tucked into shallow depressions of the body wall (Heyning, 2002).

# Specialised lipids

Marine mammals have superficial lipid layers called blubber (Fig. 3). Blubber in non-cetaceans is similar to the subcutaneous lipid found in terrestrial mammals; in contrast, the blubber of cetaceans is a thickened, adipose-rich hypodermis (reviewed in Pabst et al., 1999; Struntz et al., 2004). Cetacean blubber makes up a substantial proportion (15-55%) of the total body weight (Koopman et al., 2002; McLellan et al., 2002) and the lipid content can vary depending upon the species and the sample site (Koopman et al., 2003a). Blubber is richly vascularised to facilitate heat loss (Kanwisher and Sundes, 1966; Parry, 1949) and is easily bruised by mechanical insult. Since blubber has a density that can be different from those of water and muscle, it may respond to ensonification differently, particularly if conditions of vascularisation (i.e. volume and temperature of blood) vary. The roles blubber (and other lipids) may play in whole-body acoustics should be the subject of further research.

As in other odontocetes, the hollowed jaw is surrounded by acoustic lipids<sup>1</sup>, although the beaked whale acoustic lipids are chemically different from those of other odontocetes (Koopman *et al.*, 2003b). These acoustic lipids conduct sound to the pterygoid and peribullar sinuses and ears (Koopman *et al.*, 2003a; Norris and Harvey, 1974; Wartzog and Ketten, 1999) and may function as an acoustical amplifier, similar to the pinnae of terrestrial

<sup>1</sup> Evidence from anatomical, morphological, biochemical and behavioural studies all support the role of the melon and mandibular lipids in the transmission and reception of sound by odontocetes (Norris and Harvey, 1974; Koopman *et al.*, 2003b; Ketten *et al.*, 2001; Varanasi *et al.*, 1975; Wartzog and Ketten, 1999). Thus, these fats are collectively referred to here as the 'acoustic lipids'.

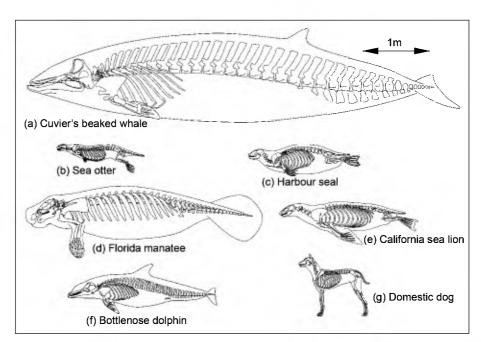

Fig. 2. The skeleton of a Cuvier's beaked whale. (a) compared to selected marine mammal skeletons: sea otter, *Enhydra lutris* (b); harbour seal, *Phoca vitulina* (c), Florida manatee, *Trichechus manatus latirostris* (d); California sea lion, *Zalophus californianus* (e); bottlenose dolphin (f) and the domestic dog, *Canis familiaris* (g). Each skeleton was scaled proportionately to the beaked whale. The *Ziphius* skeleton was drawn from photographs of Smithsonian Institution skeleton #504094 and from photographs courtesy of A. van Helden; other skeletons were re-drawn from Rommel and Reynolds (2002).

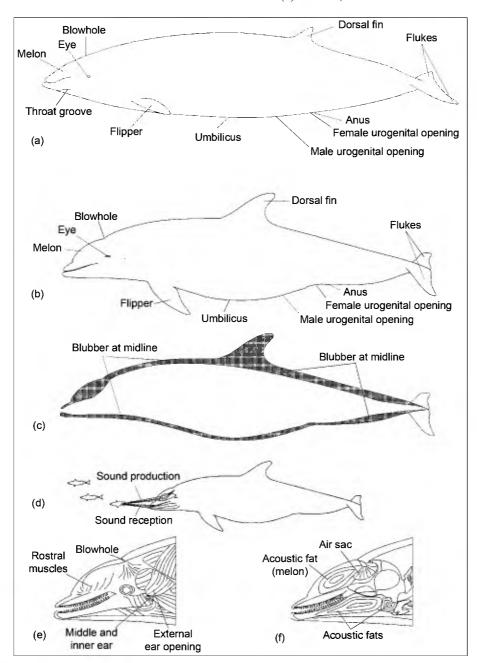

Fig. 3. The external morphology of a Cuvier's beaked whale (a) compared with that of the bottlenose dolphin (b). When compared to terrestrial mammals, Odontocetes have extensive and atypical fat deposits and fat emboli have been implicated in some beaked whale mass strandings; thus, their potential sources (such as well-vascularised fat deposits) are of special interest. Skin lipids (or blubber) perform several functions: for example, buoyancy, streamlining and thermoregulation. (c) This drawing illustrates the thickness of the blubber of a dolphin along the midline of the body. (d-f) Odontocetes have specialised acoustic lipids, represented by contours in f, which are found in the melon and lower jaw. These lipids have physical characteristics that guide sound preferentially.

mammals (Cranford et al., 2003). The ziphiid melon is similar in size, shape and position to that of other odontocetes (Heyning, 1989b), but Koopman et al. (2003b) have shown that like the jaw fat, the acoustic lipids of the ziphiid melon are also chemically different. This suggests potential differences in sound propagation properties and perhaps in response to anthropogenic ensonification. Thus, understanding the role and composition of acoustic lipids may be important in interpreting lesions in mass stranded beaked whales.

Extensive fat deposits are also found in the skeleton. Most cetacean bones are constructed of spongy, cancellous bone, with a thin or absent cortex (de Buffrenil and Schoevaert, 1988). Like the fatty marrow found in terrestrial mammal bones, the medullae of cetacean bones are rich in lipids and

up to 50% of the wet-weight of a cetacean skeleton may be attributed to lipid. Since it has been demonstrated that individual lipids within the same, as well as different, parts of the cetacean body may be structurally distinct, it may be of value to analyse the composition of fat emboli to determine if the sources are from general or specific lipid deposits. Thus, lipid characterisation of fat emboli may help pinpoint the source of lipids and therefore the site of injury.

### The skeletal system

There is a pronounced sexual dimorphism in the skulls of *Ziphius*; the species name (*cavirostris*) is derived from the deep excavation (prenarial basin) on the rostrum that occurs in mature males (Heyning, 1989a; Heyning, 2002; Kernan, 1918; Omura *et al.*, 1955). The bones of male beaked whale

rostra (the premaxillaries, maxillaries and vomer) may become densely ossified (in the extreme, up to 2.6g cm<sup>-3</sup> in Blainville's beaked whale, *Mesoplodon densirostris*), thought to be an adaptation for conspecific aggression (de Buffrenil and Zyberberg, 2000; MacLeod, 2002). Both genders have homodont dentition (teeth are all the same shape) and a caudally hollowed, lipid-filled, lower jaw, as do other odontocetes.

The premaxillary, maxillary and vomer bones are elongated rostrally and the premaxillaries and maxillaries are also extended dorsocaudally over the frontal bones (Fig. 4b; *telescoping*, Miller, 1923). The narial passages are essentially vertical in all cetaceans and the nasal bones are located at the vertex of the skull, dorsal to the braincase. In *Tursiops*, the nasal bones are relatively small vestiges that lie in shallow depressions of the frontal bones (Rommel, 1990). Conversely, the nasal bones of beaked whales are robust and are part of the prominent rostral projections of the skull apex (Fig. 4; Kernan, 1918; Heyning, 1989a).

Odontocetes have larger, more complex pterygoid bones than terrestrial mammals. In delphinids, the pterygoid and palatine bones form thin, almost delicate, medial and lateral walls lining the bilaterally paired pterygoid sinuses. The pterygoid sinuses of Tursiops are narrow structures that are constrained by the margins of the pterygoid bones. In contrast, the pterygoid bones of beaked whales are thick and robust (Figs 4 and 5) and their pterygoid sinuses are very large (measured by Scholander (1940) each to be approximately a litre in volume in the northern bottlenose whale, Hyperodon ampullatus). Beaked whale (and physeteroid) pterygoid sinuses lack bony lateral laminae (Fraser and Purves, 1960). These morphological characteristics of the pterygoid region imply differences in mechanical function and perhaps response to ensonification by anthropogenic sonar, and thus may be important in interpreting lesions found in beaked whales.

In most mammals, there is a temporal 'bone', which is a compound structure made up of separate bony elements and/or ossification centres (Nickel et al., 1986). In many mammals, the squamosal bone is firmly ankylosed to the periotic (petrosal, petrous), tympanic (or parts thereof) and mastoid bones to form the temporal bone (Kent and Miller, 1997). However, this is not the case in fully aquatic marine mammals (cetaceans and sirenians), where the squamosal, periotic and tympanic bones (there is some controversy over the nature of the mastoid as a separate 'bone') remain separate (Rommel, 1990; Rommel et al., 2002). Unlike the skulls of most other mammals in which the periotic bones are part of the inner wall of the braincase, the cetacean tympano-periotic bones are excluded from the braincase (Fig. 5; Fraser and Purves, 1960; Geisler and Lou, 1998). The beaked whale tympano-periotic is a dense, compact bone (as in other cetaceans), whereas its mastoid process (caudal process of the tympanic bulla) is trabecular<sup>2</sup> (like most other cetacean skull bones). The Ziphius mastoid process, unlike that of the delphinids (and some other beaked whales), is relatively large and interdigitates with the mastoid process of the squamosal bone (Fraser and Purves,

The beaked whale basioccipital bone is relatively massive, with thick ventrolateral crests, in contrast to the basioccipital crests in delphinids, which are relatively tall but thin and laterally cupped (Fig. 5). In odontocetes, there are large, vascularised air spaces (peribullar sinuses) between the tympano-periotics and basioccipital crests. In

Tursiops, the pathway from the braincase for the 7th and 8th cranial nerves is a short (parallel to these nerves), open cranial hiatus (Rommel, 1990) bordered by relatively thin bones. In *Ziphius*, this path is a narrow, relatively long channel through the basioccipital bones (Fig. 5). It is similar in position, but not homologous to the internal acoustic (auditory) meatus of terrestrial mammals. The morphology of the pterygoid and basioccipital bones and the size and orientation of the cranial hiatus likely contribute to differences in acoustical properties and mechanical compliance of the beaked whale skull. These bony structures are therefore of potential importance in the effects of acoustical resonance.

The vertebral column supports the head, trunk and tail (Figs 2 and 6). In Tursiops the first two cervical vertebrae are fused, but the rest are typically unfused (Rommel, 1990); in contrast, the first four cervicals of Ziphius are fused. There is more individual variation in the numbers of vertebrae in each of the postcervical regions of cetaceans than in the dog. The numbers of thoracic vertebrae vary between Tursiops and Ziphius: there are 12-14 thoracics in Tursiops and 9-11 in Ziphius. In cetaceans, the lumbar region has more vertebrae than that of many terrestrial mammals, significantly more so in Tursiops (16-19) than in Ziphius (7-9), however the lumbar section of Ziphius is greater in length than that of Tursiops. As in all other cetaceans, there has been a substantial reduction of the pelvic girdle and subsequent elimination (by definition) of the sacral vertebrae. The caudal regions have also been elongated to varying degrees. The vertebral formula that summarises the range of these numbers for Tursiops is C7:T12-14:L16-19:S0:Ca24-28 and for Ziphius is C7:T9-11:L7-9:S0:Ca19-22 (Figs 6b and 6c).

There is a bony channel, the neural canal (Fig. 6b), located within the neural arches, along the dorsal aspects of the vertebral bodies of the spinal column. In most mammals the neural canal is slightly larger than the enclosed spinal cord (Nickel et al., 1986). In contrast, some marine mammals (e.g. seals, cetaceans and manatees) have considerably larger (i.e. 10-30X) neural canals, which accommodate the relatively large masses of epidural vasculature and/or fat (Rommel and Lowenstein, 2001; Rommel and Reynolds, 2002; Rommel et al., 1993; Tomlinson, 1964; Walmsley, 1938). These epidural vascular masses are largest in deeper diving cetaceans (Ommanney, 1932; Vogl and Fisher, 1981; Vogl and Fisher, 1982; S. Rommel, pers. obs. in beaked whales and sperm whales). In the tail, there is a second bony channel formed by the chevron bones, which is located on the ventral aspect of the spinal column (Pabst, 1990; Rommel, 1990). The chevron bones form a chevron (hemal) canal, which encompasses a vascular countercurrent heat exchanger, the caudal vascular bundle (Figs 6b and 6c; Rommel and Lowenstein, 2001).

The ribs of cetaceans are positioned at a more acute angle to the long axis of the body than those of terrestrial mammals in order to accommodate decreases in lung volume with depth. The odontocete thorax has costovertebral joints that allow a large swing of the vertebral ribs, which substantially increases the mobility of the rib cage (Rommel, 1990). This extreme mobility of the rib cage presumably accommodates the lung collapse that accompanies depth-related pressure changes (Ridgway and Howard, 1979). In cetaceans, the single-headed rib attachment is at the distal tip of the relatively wide transverse processes instead of the centrum as it is in other mammals (Rommel, 1990). In contrast to *Tursiops*, in which 4-5 ribs are double-headed, 7 of the ribs in *Ziphius* are

<sup>&</sup>lt;sup>2</sup> A trabecular mastoid is also observed in some physeteroids.

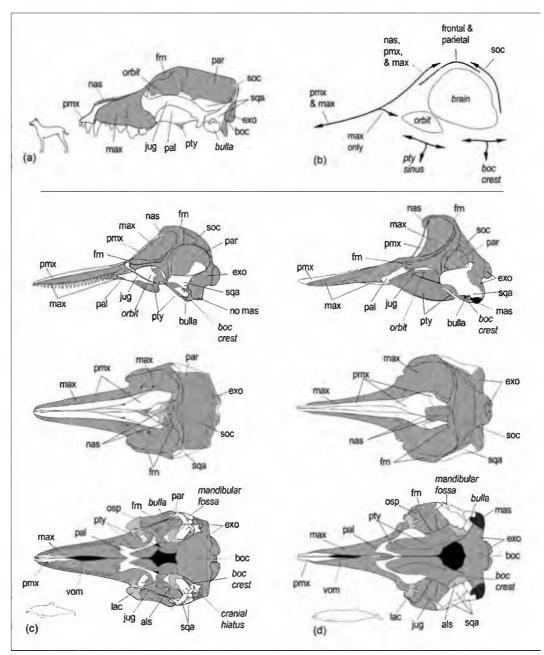

Fig. 4. Bones of the domestic dog skull (a) compared with a schematic illustration (b) showing telescoping in odontocetes and with the skull bones of *Tursiops* (c) and *Ziphius* (d). Telescoping refers to the elongation of the rostral elements (both fore and aft in the case of the premaxillary and maxillary bones), the dorso-rostral movement of the caudal elements (particularly the supraoccipital bone) and the overlapping of the margins of several bones. One major consequence of telescoping is the displacement of the external nares (and the associated nasal bones) to the dorsal apex of the skull. One of the most striking differences between the *Tursiops* and *Ziphius* skulls is the relatively massive pterygoid bones of the latter. The nasal bones of beaked whales are more prominent and extend from the skull apex. *Tursiops* has extensive tooth rows; in contrast *Ziphius* has no maxillary teeth. The dog and *Tursiops* skulls are adapted from Rommel et al. (2002). The *Ziphius* skull was drawn from skulls S-95-Zc-21 and SWF-Zc-8681-B (courtesy of N. Barros and D. Odell), from photographs of Smithsonian Institution skull #504094 and from photographs courtesy of A. van Helden and D. Allen.

double-headed. This arrangement may contribute to the function (e.g. mechanical support or pumping action) of thoracic retia mirabilia located on the dorsal aspect of the thoracic cavity (Fig. 7) by placing the costovertebral hinges closer to the lateral margins of the retia. Delphinids have bony sternal ribs, whereas those of beaked whales are cartilaginous. The sternum of *Tursiops* is composed of 3-4 sternabrae, whereas that of *Ziphius* is 5-6. These morphological differences might produce different dynamics during changes of the thorax in response to diving and thus alter some of the physical properties of the airfilled spaces. This is an area requiring further research, particularly because we do not know at what depth beaked whale lungs collapse.

# The air-filled spaces

In addition to the flexible rib cage, cetacean respiratory systems possess morphological specialisations supportive of an aquatic lifestyle (Pabst *et al.*, 1999). These specialisations involve the blowhole, the air spaces of the head, the larynx and the terminal airways of the lung.

The single blowhole (external naris) of most odontocetes is at the top of the head (Fig. 7). During submergence, the air passages are closed tightly by the action of the nasal plug that covers the internal respiratory openings (Fig. 8). The nasal plug sits tightly against the superior bony nares and seals the entrance to the air passages when the nasal plug muscles are relaxed (Lawrence and Schevill, 1956; Mead, 1975).

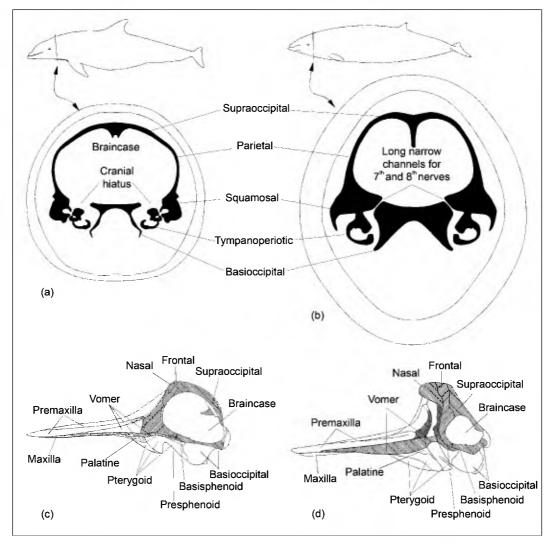

Fig. 5. Cross-sections of the skulls of *Tursiops* (a) and *Ziphius* (b). The cross sections (at the level of the ear) are scaled to have similar areas of braincase. In *Tursiops*, the pathway out of the braincase for the VIIth &VIIIth cranial nerves is a short open cranial hiatus (Rommel. 1990) bordered by relatively thin bones, whereas in *Ziphius* it is a narrow, relatively long channel. The ziphiid basioccipital bones are relatively massive with thick ventrolateral crests; in contrast, delphinid basioccipital bones are relatively long and tall, but thin and laterally cupped. Note that in contrast to the *Ziphius* calf cross-section, the adult head would have a greater amount of bone and the brain size would be different. The cross section of an adult *Tursiops* is after Chapla and Rommel (2003) and that of *Ziphius* is after a scan of a calf (courtesy of T. Cranford). Midsagittal sections of an adult *Tursiops* (c; after Rommel, 1990) and an adult *Ziphius* (d; drawn from photographs of a sectioned skull at the Museum of New Zealand Te Papa Tongarewa).

The anatomy of the blowhole vestibule and its associated air sacs varies within, as well as between, odontocete species (Mead, 1975), yet the overall echolocating functions are believed to be similar. In Ziphius, the vestibule is longer and more horizontal than in Tursiops (Fig. 8) and Ziphius has no vestibular sacs, no rostral components of the nasofrontal sacs and the right caudal component of the nasal sacs extends up and over the apex of the skull (Heyning, 1989a). In some Ziphius males, there are relatively small, left (caudal) nasal sacs, which are vestigial or absent in females (Heyning, 1989b). The premaxillary sacs, which lie on the dorsal aspect of the premaxillary bones, just rostral to the bony nares, are asymmetrical, the right being several times larger than the left. In adult Ziphius males, there is a rostral extension of the right premaxillary sac that is (uniquely) not in contact with the premaxillary bone (Heyning, 1989a). In Tursiops, there are small accessory sacs on the lateral margins of the premaxillary sacs (Schenkkan, 1971; Mead, 1975). In contrast, Ziphius has no well-defined accessory sacs (Heyning, 1989a). Based on simple physics, these differences in air sac geometry may influence the mechanical responses of the head to anthropogenic ensonification.

Odontocetes have air sinuses surrounding the bones associated with hearing; the peribullar and pterygoid sinuses (Figs 8 and 9). These air sinuses are continuous with each other (Chapla and Rommel, 2003) and have been described by Boenninghaus (1904) and Fraser and Purves (1960) as highly vascularised (see below; Fig. 9) and filled with a coarse albuminous foam, which may help these air-filled structures resist pressures associated with depth as well as with acoustic isolation. The odontocete larynx is very specialised – its cartilages form an elongate goosebeak (Reidenburg and Laitman, 1987). The laryngeal cartilages fit snugly into the nasal passage and the palatopharyngeal sphincter muscle keeps the goosebeak firmly sealed in an almost vertical intranarial position (Lawrence and Schevill, 1956). These morphological features effectively separate the respiratory tract from the digestive tract to a greater extent than is

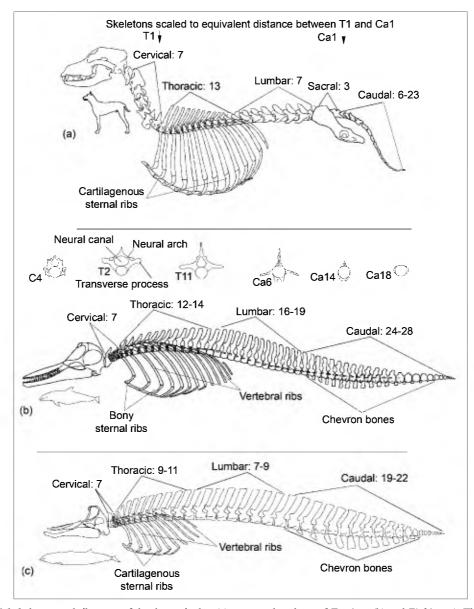

Fig. 6. The axial skeletons and rib cages of the domestic dog (a) compared to those of *Tursiops* (b) and *Ziphius* (c). The caudal region of *Tursiops* has 24-28 vertebrae while that of *Ziphius*, 19-22, depending on the individual. The neural canals are the dorsal, vertebral bony channels extending from the base of the skull to the tail, in which are contained the spinal cord and associated blood vessels. The ventrally located chevron bones enclose the chevron canal, in which are found the arteries and veins of the caudal vascular bundle. (Redrawn after Rommel and Reynolds, 2002).

found in any other mammal (Figs 7b and 7c; Reidenburg and Laitman, 1987). The complex head and throat musculature manipulates the gas pressures in the air spaces of the head and thus can change the acoustic properties of the air spaces and the adjacent structures (Coulombe *et al.*, 1965).

The thoracic cavity (Figs 7a and 7b) contains (among other structures) the heart, lungs, great vessels and in cetaceans and sirenians, the thoracic retia (McFarland *et al.*, 1979; Rommel and Lowenstein, 2001). In *Tursiops*, the cranial aspect of the lung extends significantly beyond the level of the first rib (Fig. 7a), in close proximity to the skull (McFarland *et al.*, 1979). The terminal airways of cetacean lungs are reinforced with cartilage up to the alveoli (Fig. 7d; e.g. Ridgway *et al.*, 1974). Additionally, the cetacean bronchial tree has circular muscular and elastic sphincters at the entrance to the alveoli (Fig. 7d; Drabek and Kooyman, 1983; Kooyman, 1973; Scholander, 1940). It has been hypothesised that bronchial sphincters regulate airflow to and from the alveoli during a dive (reviewed in Drabek and

Kooyman, 1983). Under compression, the alveoli in the cetacean lung collapse and gas from them can be forced into the reinforced upper airways of the bronchial tree. Thus, nitrogen is isolated from the site of gas exchange, reducing its uptake into tissues and mitigating against potentially detrimental excess nitrogen absorption (reviewed in Pabst *et al.*, 1999; Ponganis *et al.*, 2003). The microanatomy of beaked whale lungs has not been described and is therefore an area requiring future research.

In cetaceans, the ventromedial margins of the lungs embrace the heart (Fig. 7e), so the heart influences the geometry of the lungs. These single-lobed lungs change shape with respiration and depth and the heart affects the size and shape of the lungs because gas distribution in the lungs changes, but the shape of the heart remains relatively unchanged. Additionally, because of the mobility of the ribs, the size and shape of the lungs change in a manner different than do those of a terrestrial animal with a rigid rib cage and multilobed lung (Rommel, 1990). Since respiratory systems contain numerous gas-

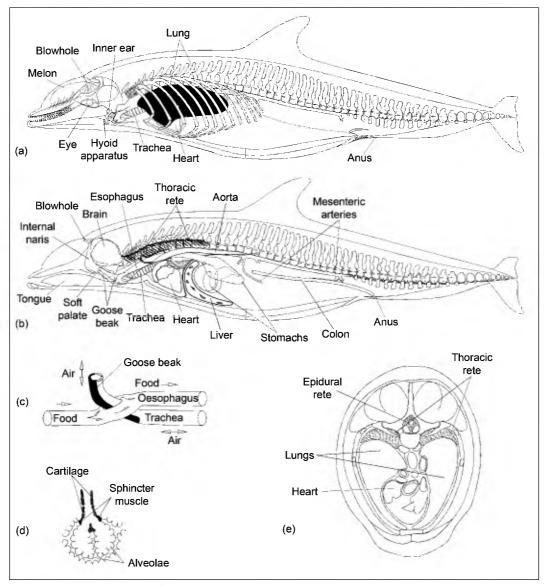

Fig. 7. The major respiratory and thoracic arterial pathways are illustrated for *Tursiops* (a, b). Note the structure of the oesophagus and trachea (b, c) and the reinforced terminal airways of the cetacean lung with sphincter muscles surrounding the distal bronchioles (d). The lungs with a heart in between (e) are a complex shape that will have different resonant responses to ensonification from a simple spherical model. (a-b adapted from Rommel and Lowenstein, 2001; c-d adapted from Pabst *et al.*, 1999; e adapted from Rommel *et al.*, 2003).

filled spaces, the pressure exerted on them at depth affects their volume, shape and thus their resonant frequencies. The shapes of compressed cetacean lungs and the thorax are also influenced by small changes in blood volume within the thoracic retia mirabilia (Figs 7e and 10ce; Hui, 1975). Although the thoracic retia have not yet been described in beaked whales, it has been assumed (because they are deep divers and their retia are relatively large) that filling these retia with blood may have a noticeable influence on internal thoracic shape, particularly with depth.

The actions of the liver and abdominal organs pressing against the diaphragm, in concert with abdominal muscle contractions, affect gas pressure in and the distribution of mechanical forces on the lungs. Appendicular-muscledominated locomotors (such as the dog) couple different sorts of respiratory and locomotory abdominal forces (Bramble and Jenkins, 1993) compared to axial-muscledominated locomotors (such as the cetaceans; Pabst, 1990). This action has not been investigated in cetaceans, but it is

likely that it plays some role in altering the physical properties of the pleural cavity and the flow of venous blood and therefore may be important in any mechanical analysis of this region.

# The vascular system

The mammalian brain and spinal cord are sensitive to low oxygen levels, subtle temperature changes and mechanical insult (Baker, 1979; Caputa *et al.*, 1967; McFarland *et al.*, 1979). The vascular system helps avoid these potential problems. Mammalian brains are commonly supplied either solely by, or by combinations of the following paired vessels: internal carotid, external carotid and vertebral arteries and less commonly by the supreme intercostal arteries (Fig. 10; Nickel *et al.*, 1981; Rommel, 2003; Slijper, 1936). In cetaceans, the internal carotid terminates within the tympanic bulla but contributes blood to the fibro-venous plexus (FVP), which is associated with the pterygoid and peribullar sinuses (Fig. 9, Fraser and Purves, 1960). These FVPs do contain some arteries (Fraser and Purves, 1960) but

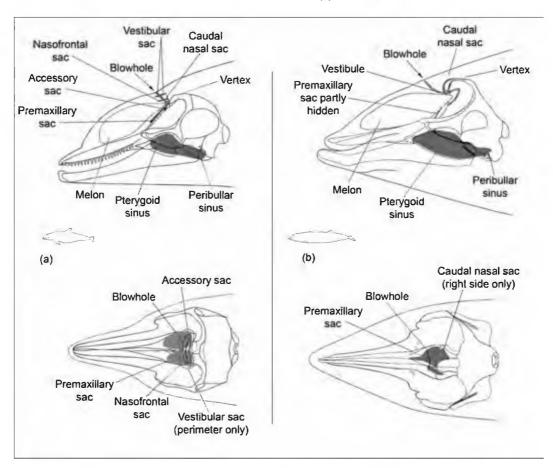

Fig. 8. Left lateral and dorsal views of the extracranial sinuses in *Tursiops* (a) and *Ziphius* (b). Arrows point to the blowholes and are parallel to the vestibules. The dorsocranial/supraorbital air sacs and sinuses associated with vocalisation and echolocation are much more extensive and convoluted in delphinids than in ziphiids. The pterygoid and peribullar sinuses of ziphiids are much larger than those of delphinids. The dorsal and lateral views of the air sacs of *Tursiops* are adapted from Mead (1975), those of *Ziphius* from Heyning (1989a).

are mostly venous vascular structures<sup>3</sup>. The cetacean brain is supplied almost exclusively by the epidural retia via the thoracic retia (Breschet, 1836; Boenninghaus, 1904; Fraser and Purves, 1960; Galliano *et al.*, 1966; Nagel *et al.*, 1968; McFarland *et al.*, 1979). These vascular structures have not yet been fully described for beaked whales.

In most cetaceans, the blood delivered to the brain leaves the thoracic aorta via the supreme intercostal arteries and supplies the thoracic retia from their lateral margins (Figs 10d and 10e). The blood then flows towards the midline and into the epidural (spinal) retia mirabilia of the neural canal (Wilson, 1879; McFarland *et al.*, 1979) and is directed

<sup>3</sup> FVPs have been described as retia mirabilia but should be classed by themselves. Retia mirabilia (singular- rete mirabile) in the thoracic and cranial regions have been studied by many workers (Breschet, 1836; Wilson, 1879; Boenninghaus, 1904; Ommanney, 1932; Slijper, 1936; Walmsley, 1938; Fawcett, 1942; Fraser and Purves, 1960; Nakajima, 1961; Hosokawa and Kamiya, 1965; Galliano et al., 1966; McFarland et al., 1979; Vogl and Fisher, 1981; 1982; Shadwick and Gosline, 1994; they were reviewed by Geisler and Lou, 1998), but they are still poorly understood, in part because of the variety of terms (e.g. basicranial rete, opthalmic rete, orbital rete, fibro-venous plexus, carotid rete, internal carotid rete, rostral rete, blood vascular bundle) used to describe them; in some references (e.g. McFarland et al., 1979), several different terms are used to label the same structure; conversely, the same term has been used to describe different structures in different individuals. The pterygoid and opthalmic venous plexuses and the maxillary arterial rete mirabile of the cat and the palatine venous plexus of the dog (Schaller, 1992), which are involved with heat exchange, could be homologous to the FVP. The arterial plexuses of the cetacean braincase may be homologous to the rostral internal carotid arterial plexus of terrestrial mammals (Geisler and Lou, 1998).

towards the head to supply the brain (Fig. 10c). Interestingly, it has been suggested that the sperm whale (*Physeter macrocephalus*) brain may be supplied in a slightly different manner (Melnikov, 1997) and because of their phylogenetic proximity (Rice, 1998), it is reasonable to assume that beaked whale morphology approximates that of the condition in *Physeter*. This is a potentially important area for future research.

In the cetaceans for which thoracic and epidural retia have been described, the right and left sides of these vascular structures have little or no communication and there is an incomplete circle of Willis, potentially supplying the right and left sides of the brain independently (McFarland *et al.*, 1979; Nakajima, 1961; Vogl and Fisher, 1981; 1982; Walmsley, 1938; Wilson, 1879). This bilateral isolation of paired supplies may have profound implications on hemispherical sleep (Baker, 1979; Baker and Chapman, 1977; McCormick, 1965; Oleg *et al.*, 2003; Ridgway, 1990) and other important physiological processes.

Blood flow is not only separated at the brain. In general, mammals possess two venous returns from their extremities: one deep and warmed; one superficial and cooled (Fig. 11). In the deep veins, which are adjacent to nutrient arterial supplies, countercurrent heat exchange (CCHE) occurs if the temperature of the arteries is higher than that of the veins (Figs 11-13; Schmidt-Nielsen, 1990; Scholander, 1940; Scholander and Schevill, 1955); warmed blood is returned and body heat is trapped in the core. Arteriovenous anastomoses (AVAs), can bypass the capillaries and bring relatively large volumes of blood close to the skin surface to

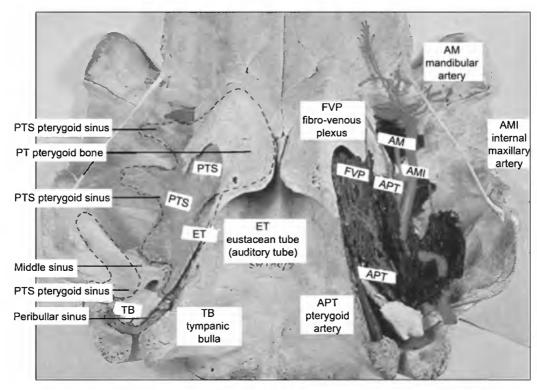

Fig. 9. Skull of a young pilot whale in which the peribullar and pterygoid air sinus system (left) and its vascular system have been injected (on the right) with polyester resin (Fraser and Purves, 1960). The peribullar and pterygoid sinuses extend from the hollow cavity of the pterygoid bone caudally to the region surrounding the tympanic bulla. The FVP is a mostly-venous plexus that surrounds these air sinuses. Both the air sinuses and the FVP are surrounded by a mass of acoustic lipids that extend from the hollow channel of the mandible to the pterygoid and tympano-periotic bones medially. Beaked whale pterygoid sinuses and associated fat structures are massive (Cranford *et al.*, 2003; Koopman *et al.*, 2003b) and their FVPs are presumed to be correspondingly larger than those of the delphinids.

maximise heat exchange with the environment (Fig. 11b; Bryden and Molyneux, 1978; Elsner *et al.*, 1974). Blood returning in these veins is relatively cool (Hales, 1985). In most mammals, the warmed and cooled venous returns are usually mixed at the proximal end of the extremity. In some cases, such as the brain coolers of ungulates and carnivores, evaporatively cooled blood from the nose is used to reduce the temperature of blood going to the brain (Fig. 11c) before joining with the central venous return, thereby allowing the brain to operate at a temperature lower than that of the body core (reviewed in Baker, 1979; Schmidt-Nielsen, 1990; Taylor and Lyman, 1972).

In mammals, CCHEs have many configurations in addition to the venous lake surrounding the arterial rete at the base of the brain (Caputa et al., 1967; Caputa et al., 1983; Taylor and Lyman, 1972; illustrated for the antelope in Fig. 11c). Increasing the surface area of contact between the arteries and veins in different ways optimises these CCHEs. Three examples of CCHEs found in cetaceans are illustrated in Fig. 11d. On the left is a flat array of juxtaposed arteries and veins found in the reproductive coolers of cetaceans (Rommel et al., 1992; Pabst et al., 1998), in the middle is a vascular bundle, an array of relatively straight, parallel channels, an optimum configuration for CCHE (Scholander, 1940), such as is found in the chevron canals of cetacea (Fig. 13c; Rommel and Lowenstein, 2001). On the right (Fig. 11d) is a periarterial venous rete (PAVR), which is a rosette of veins surrounding an artery. These CCHEs are found in the circulation of cetacean fins (Figs 13d and 13e), flukes and flippers (Scholander, 1940; Scholander and Schevill, 1955).

Superficial veins of a cetacean can supply cooled blood to the body core (Fig. 12a). The veins carrying this blood feed into bilaterally paired reproductive coolers (Figs 12d-g) (Rommel et al., 1992; Pabst et al., 1998). In addition to providing thermoregulation for the reproductive system, cooled blood from the periphery is also returned to the heart via large epidural veins (Figs 12d; Figs 13 and 14), which perform some of the functions of the azygous system in other mammals (Rommel et al., 1993; Tomlinson, 1964). In deep divers, such as beaked whales and sperm whales, these epidural veins are even larger than those observed in delphinids (S. Rommel, pers. obs.). In Tursiops, the epidural venous blood may return to the heart via five very enlarged, right intercostal veins to join the cranial vena cava (Figs 13a; 14b and 14c). Alternatively, during a dive, epidural blood may continue to flow in a caudal direction beyond the intercostal veins so that blood from the brain pools as far away from the brain as possible, as has been hypothesised for seals (Rommel et al., 1993; Ronald et al., 1977).

Cooled blood supplied by superficial veins to the epidural veins could potentially exchange heat with the epidural (arterial) retia and/or return cooled blood to the cranial thorax. Additionally, it may cause a change in the local temperature of the spinal cord and juxtaposed veins (Rommel *et al.*, 1993). This hypothesis is supported by the regional heterothermy observed in colonic temperature profiles for seals, dolphins and manatees (Rommel *et al.*, 1992; 1994; 1995; 1998; 2003; Pabst *et al.*, 1995; 1996; 1998). Additionally, superficial veins cranial to the dorsal fin (Fig. 12a) may provide cooled blood that can be juxtaposed to the arterial retia in the head and neck. This morphology has not been described in sufficient detail in

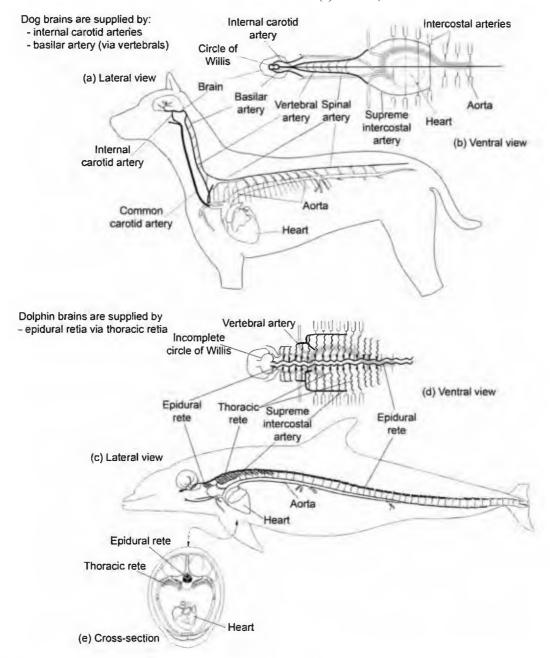

Fig. 10. Schematic of arterial circulation in the domestic dog (a-b) compared with that of the bottlenose dolphin (c-e). The arterial circulation in *Tursiops* is assumed to be representative of brain circulation of most cetacea. The cross section, e, which is at the level of the heart, illustrates the positions of the epidural retia around the cord and the thoracic retia dorsal to the lungs. Illustration adapted from Rommel (2003).

any cetacean and should be considered to be an important area of future research due to the significant implications of spinal cord heterothermy.

The morphology of the vascular system allows us to speculate on some functions that might be important in interpreting strandings of deep divers. It is clearly possible that cooled blood deep within the body may change some of the physical parameters, (e.g. viscosity, solubility and pH) of tissues and fluids. Cooled blood could possibly change physiological parameters e.g. nervous response time, balance (because of temperature changes in fluid density within the semi-circular canals) and acoustic and resonant properties of tissues. The epidural and thoracic retia may also provide some control of central nervous system (CNS) temperature. This hypothesis was rejected by previous workers (e.g. Harrison and Tomlinson, 1956; McFarland *et al.*, 1979) but those investigations lacked the current

knowledge of superficial venous return (Pabst et al., 1998; Figs 12a and 12b; Rommel et al., 1992). It is well known that epidural cooling protects against ischaemic spinal cord damage in humans and terrestrial mammals (Marsala et al., 1993) and we now know that it is possible for cooled blood to flow in the epidural veins. Since ischaemia is an important part of deep and prolonged dives, it is reasonable to assume that cooling of the CNS may occur in diving mammals in order to limit the consequences of reduced perfusion (Rommel et al., 1995).

In mammals, the temperature of the CNS is also important in regulating tissue activity (Blumberg and Moltz, 1988; Caputa *et al.*, 1983; 1991; Chesy *et al.*, 1983; 1985; Miller and South, 1979; Wunnenberg, 1973) and contributes to prolonging dives in marine mammals by reducing metabolic demands (Cossins and Bowler, 1987; Elsner, 1999; Hochachka and Guppy, 1986; Ponganis *et al.*, 2003).

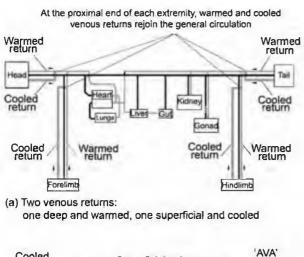

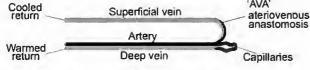

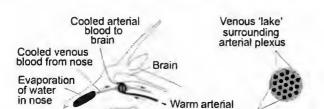

(b) CCHE: countercurrent heat exchange

(c) Brain cooling mechanism in antelope (Taylor and Lyman, 1972)

blood from body

Arteries

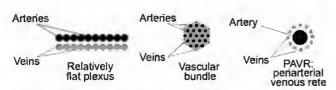

#### (d) Cetacean countercurrent heat exchanges

Fig. 11. a. Simplified schematic of the mammalian circulatory system, showing alternate warmed and cooled venous returns, which typically mix with each other and the central venous return at the proximal end of each extremity, b. Warmed venous return is achieved by CCHEs. Cooled venous return is achieved when veins are allowed to lose heat to the environment. AVAs allow blood to bypass capillary beds to increase the rate of blood flow in the superficial veins and increase heat loss. c. In some mammals, such as the antelope illustrated here, cooled venous blood from the nose reduces the temperature of arterial blood to the brain via a venous lake, which surrounds the arterial supply of the brain. d. Cetaceans have elaborate CCHEs, three of which are illustrated here.

The superficial venous returns from the skin and evaporatively cooled blood at or near respiratory structures provide cooled blood that could modify deep body temperatures and extend dive capabilities (Rommel *et al.*, 1995); deeper divers (such as beaked whales) could conceivably have excellent control of this thermoregulation mechanism. As previously mentioned, the concept of evaporative coolers is not unique to dolphins; they have also been described in seals (Costa, 1984; Folkow *et al.*, 1988) and are responsible for brain cooling in terrestrial mammals

(Baker, 1979; Baker and Chapman, 1977; Blumberg and Moltz, 1988). The structure involved in the CNS coolers of terrestrial mammals (rostral plexus, pterygoid plexus, opthalmic plexus) may be homologous to some of the plexuses supplying the heads of cetaceans (Geisler and Lou, 1998).

Both the internal and external jugular veins of *Tursiops* drain the caudal margin of the FVP and there are several robust anastomoses between the internal and external jugular veins (Fig. 14a) at the base of the skull. In this region, the facial, lingual and maxillary branches join the external jugular vein and the mandibular, pterygoid and petrosal branches join the internal jugular vein. These anastomoses are located near the caudal margin of the FVP, close to where the hyoid apparatus joins the skull on the ventrolateral aspects of the basioccipital bones (tympanohyal of Ridgway *et al.*, 1974). We have been unable to find a complete description of these vascular structures for the cetacean head.

The brain is surrounded by three connective tissue layers: the dura mater (which is adherent to the bones of the braincase), the arachnoid and the pia maters (which enclose the cerebrospinal fluid [CSF] and brain, respectively). The veins of the odontocete braincase (Fig. 14c), like those of terrestrial mammals, are divided into two groups: the meningeal veins on the surface of the brain, which are deep to the dura matter and the dural sinuses, which are veins found between the dura and the braincase and which may create grooves in the skull bones.

The venous system draining the braincase and skull base is extremely complex (Fraser and Purves, 1960). The bilaterally paired FVPs consist of small-caliber, thin-walled veins extending onto the bones of the orbit, the peribullar sinus and the pterygoid sinus (Fig. 14b). Each FVP appears to also extend into the mandibular acoustic fat body, which is juxtaposed to the pterygoid and peribullar sinuses and is continuous with the acoustic fat of the mandible (Fig. 9; Boenninghaus, 1904; Fraser and Purves, 1960). The structure of this special plexus should be the focus of further work.

According to Fraser and Purves (1960), there are anastomoses (e.g. emissary veins) between the veins of the braincase and those from the FVP. The only emissary vein observed thus far (in Tursiops) is between the basilar dural sinus on the floor of the braincase and the internal jugular (Figs 13a and 14c). In *Tursiops*, this emissary vein exits the skull via the cranial hiatus and joins the jugulars near the jugular notch between the basioccipital crest and the paroccipital process. The geometry of these veins is likely to be very important because this is the region of the haemorrhage described for a Bahamas beaked whale head (labelled 'internal auditory canal/cochlear aquaduct' in Anon., 2001). Interestingly, there is a robust plexus of branches from each internal jugular vein that surrounds each proximal carotid artery, giving the proximal internal jugular the appearance of a very large vein or venous plexus – part of this plexus is illustrated as a vasa vasorum of the external carotid in Ridgway et al. (1974), but our injections of Tursiops showed it to be much more robust than illustrated by them.

In the dog and other domestic mammals, the external jugular vein is significantly larger than the internal jugular vein (Ghoshal *et al.*, 1981; Nickel *et al.*, 1981). In contrast, the internal jugular vein may be equal to or larger than the external jugular in cetaceans (S. Rommel, pers. obs.; Fraser and Purves, 1960; Ridgway *et al.*, 1974; Slijper, 1936). The relatively large size of the delphinid internal jugular vein

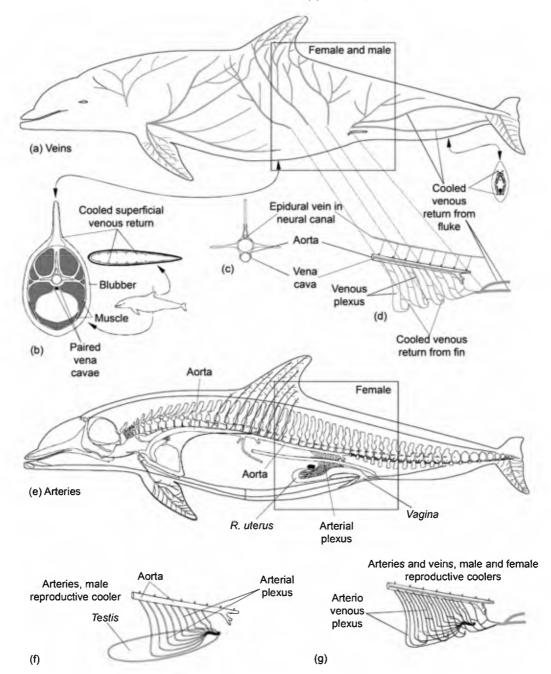

Fig. 12. Superficial veins (a-b) supply large amounts of cooled venous blood to different parts of the *Tursiops* body. In the caudal half of the body, cooled blood is supplied to a CCHE (e-f) deep within the abdomen. Note the arteriovenous reproductive plexus in which arteries are juxtaposed to cooled, superficial venous return from the dorsal fin and flukes. Heat can be transferred from the warm arteries to the cooled veins so that arterial blood does not damage the temperature sensitive reproductive tissues. In the cranial half of the body there are also superficial veins returning cooled blood; the potential for deep body cooling in this region has yet to be investigated. (Rommel *et al.*, 1992; Pabst *et al.*, 1998).

may be due to the large drainage field of the FVP(s) and the vasa vasorum of the carotid artery, as well as input of the emissary vein draining the caudal ventrolateral basilar dural sinuses within the braincase.

# Other vascular structures

Typically, most cetaceans have small spleens (Rommel and Lowenstein, 2001), in contrast to the deep-diving pinnipeds, which have relatively large spleens that provide storage of red blood cells to increase haematocrit during dives (Elsner, 1999; Zapol *et al.*, 1979). Increasing hematocrit alters blood properties such as viscosity (Elsner *et al.*, 2004). Interestingly, beaked whales have much larger spleens than delphinids (Nishiwaki *et al.*, 1972) and beaked whale livers

may be relatively larger as well. Both organs filter blood and may therefore be important in the management of emboli. The large venous sinuses and muscular portal sphincters in cetacean livers (reviewed in Simpson and Gardener, 1972) may increase the hepatic entrapment of otherwise fatal portal gas emboli, which have been described in the Canary Islands (Fernández et al., 2004; 2005) and UK (Jepson et al., 2003) cetacean strandings. The kidney, another organ that filters blood, has been reported to have DCS-like (gas bubble) lesions in the same Canary Islands and UK strandings. Capillary fenestrae may allow fat and gas emboli to pass through them. Unfortunately, the specifics of the vascular anatomy describing these functions are inadequate.

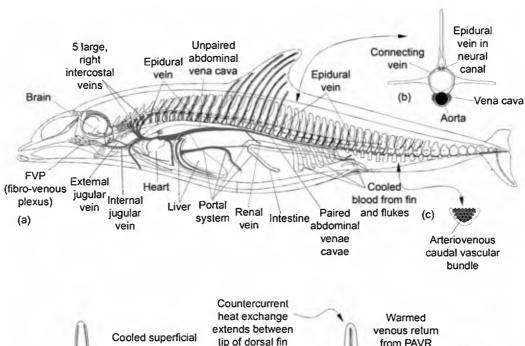

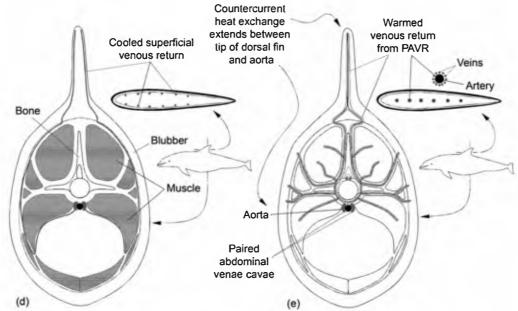

Two 'kinds' of venous return: warmed blood via PAVR; cooled superficial blood

Fig. 13. Deep (a-c, e) and superficial (d) venous return in *Tursiops*. To expend heat, blood is routed through superficial veins in the dorsal fin (d); the blood in the superficial veins is cooled prior to entering general circulation. In contrast, to conserve heat, deep veins surrounding the arteries of the dorsal fin (e) are recruited in order to return the blood to the vena cava. The portal vein, which may be a source of gas emboli, drains the intestines and delivers blood to the liver (a). The abdominal vena cava brings venous blood from the abdominal region to the heart at the dorsocranial aspect of the liver. There is little evidence for an azygous vein in cetaceans. Due to abdominal pressures that may invoke the Valsalva phenomenon, an alternate venous return may be necessary to prevent elevated abdominal pressures from collapsing the large veins and preventing blood from returning to the heart. This return is achieved via the epidural veins (a-b), the relatively large bilaterally paired veins adjacent to the spinal cord within the neural canal. This part of the venous system may be supplied by the same cooled venous blood that regulates temperature of the reproductive system. Thus cooled blood may be located in several regions of the body and may affect physical properties (e.g. viscosity, solubility, pH) in the tissues it comes in contact with.

Finally, a number of cetacean cardiovascular adaptations, such as the large venous sinuses (Harrison and Tomlinson, 1956; Tomlinson, 1964) and convoluted pathways for blood flow (e.g. Nakajima, 1967; Slijper, 1936; Vogl and Fisher, 1981; Walmsley, 1938), may have relevance to the mitigation of gas emboli and DCS. For example, the double capillary network in the lung alveoli (reviewed in Simpson and Gardener, 1972) may help prevent transpulmonary passage (arterialisation) of venous gas emboli. The extensive meshwork of small arteries (the retia mirabilia) that perfuse the entire CNS (Viamonte *et al.*, 1968) might efficiently filter any arterialised gas emboli (Ridgway and Howard, 1979). It is notable that the retia are most developed in the deeper divers (Vogl and Fisher, 1981).

Autochthonous or venous-gas bubbles and epidural venous thrombosis have been proposed as mechanisms of spinal DCS lesions in humans (Hallenbeck *et al.*, 1975; reviewed in Francis and Mitchell, 2003). The large epidural venous spaces (Harrison and Tomlinson, 1956) and the lack of Hageman and other clotting factors and more potent heparin in cetacean blood (reviewed in Ridgway, 1972) may therefore also reduce the risk of cetacean spinal cord bubble injury.

#### Dive physiology

The numerous diving challenges (e.g. DCS, shallow-water blackout, nitrogen narcosis) are probably overcome by a number of anatomical, physiological and behavioural

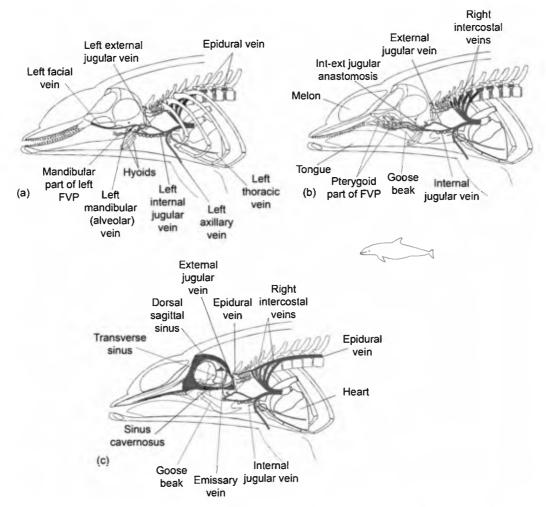

Fig. 14. Illustrations of the venous return from the head of *Tursiops*. Skull with mandible, zygomatic arch and hyoid apparatus illustrating the more superficial veins of the head (a). The internal and external jugular veins anastomose via a robust plexus near the caudal margin of the mandible. These veins drain the FVP. There is a small mandibular part of the FVP that lies near the medial aspect of the mandible. (b) Skull with hyoid apparatus and goosebeak present and the mandible and zygomatic arch removed. The largest part of the FVP is illustrated here and corresponds to that in Fig. 9. Mid-sagittal section of a skull (c), illustrating the dural sinuses and veins exiting the braincase. The emissary vein carries blood from the ventral braincase to the jugular veins.

adaptations, such as the dive response, lung collapse, controlled ascent from deep dives and surface interval (e.g. Baird et al., 2004; Elsner, 1999; Ponganis et al., 2003). The dive response includes a slowing heart rate (reduction in cardiac output) and a change in the distribution of peripheral resistance (change in blood flow). While diving, this response helps ensure that oxygen-sensitive tissues (e.g. the CNS and heart) maintain a supply of oxygen, while those with lower metabolic rates or that are tolerant to hypoxia receive less blood flow. Lung collapse obviates the exchange of lung gas with blood and most likely serves to minimise the uptake of nitrogen by tissues. Most studies of diving adaptation have been performed on pinnipeds (e.g. Davis et al., 1983; 1991; Elsner, 1999; Kooyman et al., 1981; Ponganis et al., 2003), with relatively few being conducted on cetaceans (e.g. Scholander, 1940; Ridgway and Howard, 1979). Although it is generally accepted that these physiological responses to diving are shared across both cetacean and pinniped taxa, none of these phenomena or their physiological impacts have been quantified in beaked whales.

Research on freely diving seals suggests that the redistribution of blood flow during diving is a graded response, with restriction of blood flow to certain organs

occurring only as oxygen stores become depleted (e.g. Davis et al., 1991; Ponganis et al., 2003; Ronald et al., 1977; Zapol et al., 1979). Nonetheless, in forced dives, peripheral vasoconstriction redistributes blood so that the brain maintains constant vascular flow at the expense of other tissues, which is similar to results observed during unrestrained deep dives (Kooyman, 1985; Ponganis et al., 2003). Few similar lines of forced-dive research have been conducted on cetaceans (Scholander, 1940).

During a dive, if the pressure exerted on a gas is doubled, its volume is halved. Water exerts approximately one atmosphere of pressure for every 10m of depth, so a marine mammal at 10m experiences twice the hydrostatic pressure it would at the surface and the air within its lungs will occupy one half of its volume. Hydrostatic pressures experienced by diving marine mammals, in conjunction with anatomical structures supporting the respiratory system, influence the depth at which lung collapse occurs (Hui, 1975). Without differentiating between lung and alveolar collapse, dive experiments suggest that nitrogen exchange ceases at depths of approximately 70m in bottlenose dolphins (Ridgway and Howard, 1979) and 30-50m in seals (Falke *et al.*, 1985; Kooyman, 1985; Zapol *et al.*, 1979). A contributory factor to the different depths may

be that seals exhale before diving (Kooyman *et al.*, 1970; Scholander, 1940), whereas dolphins dive on a lung full of air (Ridgway *et al.*, 1969).

The effects of increased hydrostatic pressure are not limited to volume and geometry of the thoracic cavity and its contents. Increased hydrostatic pressure also acts on lung air (before complete collapse), by increasing the amount of nitrogen that dissolves into the blood across the alveolar membrane. Additionally, raising the pressure also increases the absolute amount of gas that can be dissolved into other tissues and fluids. As nitrogen is biologically inert and lipophilic, it readily accumulates in lipid-rich tissue (e.g. lipids, bone marrow). If tissues become nitrogen supersaturated during rapid ascent, nitrogen can rapidly come out of solution, potentially forming bubbles in lipid-rich tissues and regions supportive of cavitation (e.g. localised negative pressure sites associated with the motion of joints). If large enough and in sufficient quantities, bubbles may result in vascular emboli, cause haemorrhage in capillary dense tissues and create localised regions that apply pressure to nervous tissue. If severe enough, the presence of the bubbles in humans may cause symptoms of DCS, including pain, disorientation, nausea and neurological impairment. Accumulation of gas emboli in joints and the associated pain is termed 'the bends'. Additionally, bubbles may damage lipid tissues (where dissolved nitrogen gas concentrations may be relatively high) and release fat emboli into circulation (Ponganis et al., 2003).

In cetaceans, the extensive arrangement of extracranial arterial retia is an adaptation to diving and is more extensive in deeper divers (Vogl and Fisher, 1982); however, a lack of these structures does not preclude deep diving or extended breath-holds, because they are not found in seals or sea lions (Pabst et al., 1999; Rommel and Lowenstein, 2001). Unlike seals and sea lions, cetaceans have short necks, which reduces the distance between the heart and the brain. This presumably increases the potential for mechanical injury from the systolic pulse of the heart. The brain supply of cetaceans may act as a windkessel, dampening pressure fluctuations resulting from the pulsatile flows produced by the heart (Galliano et al., 1966; Nagel et al., 1968; Shadwick and Gosline, 1994). Additionally, this vascular structure may have a function in the management of emboli. Interestingly, the short-necked sirenians also have retia similar to those of cetaceans as part of their brain blood supplies (Murie, 1872; Rommel et al., 2003).

# HYPOTHESISED FACTORS INVOLVED IN SONAR-RELATED STRANDING EVENTS

# Gas and fat emboli

Emboli are clots, globular obstructions or gas bubbles that occlude blood vessels or damage tissues by expansion. Gas emboli are typically formed by uncontrolled dysbaric changes. When hydrostatic pressure is decreased rapidly (such as during rapid ascent from a dive), high partial pressures of gases in a saturated medium (such as blood and interstitial fluid) force gases out of solution. If the ascent rate is fast enough, gases leaving a saturated tissue form bubbles, which continue to grow with decreasing hydrostatic pressure (Boyle's Law). The growing bubbles are either trapped in tissues and cause physical damage by way of their expansion, or they can be transported by the circulatory system to sensitive tissues and cause a blockage. Obstruction of blood flow to the heart or CNS is the most

severe manifestation of gas embolism, although numerous other forms of gas emboli of varying severity exist (Francis and Mitchell, 2003).

Fat emboli were originally seen in human patients with long-bone and pelvic fractures but are now associated with a range of conditions including dysbaric osteonecrosis (DiMaio and DiMaio, 2001; Jones and Neuman, 2003; Kitano and Hayashi, 1981; Saukko and Knight, 2004). Fat emboli are believed to be formed when fatty tissue is injured, resulting in release of fat droplets into circulation. Fat emboli have been the proximal cause of death in human bone-fracture cases. The beaked whales that mass stranded in the Canary Islands in 2002 had widely disseminated fat emboli in numerous tissues. Although not diagnostic of DCS, these findings are consistent with a DCS-like or acoustically mediated mechanism of gas-bubble formation (Fernández *et al.*, 2005; Jepson *et al.*, 2003).

#### Acoustically mediated bubble growth

Even though marine mammals are believed to be protected from the formation of gas emboli through behavioural or physiological means, Crum and Mao (1996) produced a model suggesting that a sufficient level of acoustic exposure might cause bubbles to form and grow. One form of this is called rectified diffusion (Crum, 1980). During the compression phase of each sound wave, each bubble is reduced in size, pressure within the bubble is increased and gas diffuses out of the bubble. In the rarefaction phase of the sound wave, bubble diameter increases, pressure is reduced and gas diffuses into the bubble. Since the amount of gas moving into and out of the bubble is related to its surface area and there is a greater surface area during the rarefaction phase, the result is a net gain of gas within a bubble during each cycle of the applied sound.

Within a gas-supersaturated medium, the threshold for rectified diffusion was predicted to be lower and gas bubbles were predicted to grow, once activated, without the continued presence of an acoustic field (Crum and Mao, 1996). Houser et al. (2001) modelled the accumulation of gaseous nitrogen within the muscles of various cetacean species based upon known dive profiles. The results suggested that species that descend slowly and deeply, beyond the depth of lung collapse, were those likely to accumulate the most nitrogen in their muscles. This process is augmented if surface intervals of sufficient length to allow nitrogen washout are not performed regularly. Beaked whales and sperm whales were predicted to accumulate the most nitrogen, as high as 300% supersaturation, after a typical dive sequence. Thus, if such a mechanism were possible, the likelihood of gas emboli growing, when ensonified by midrange military sonar, was predicted to be greater for these types of divers (Crum et al., 2005; Houser et al., 2001).

# **Dysbaric Osteotrauma (DOT)**

Osteonecrosis refers to bone and bone marrow death brought on by ischaemia. In dysbaric osteonecrosis, disruption or cessation of oxygen and/or blood supply to the bone and bone marrow brought on by harmful pressure changes, are believed to be the primary pathogenic mechanism (Hutter, 2000; Jones *et al.*, 1993). Hyperbaric exposure causing tissues to become saturated with gasses, makes individuals prone to hypobaric outgassing and outgassing due to supersaturation is believed to result in gas emboli. These emboli may expand and thus damage bone marrow, thereby releasing fatty thromboses and indirectly causing ischaemic necrosis. Alternatively, the gas emboli

may directly obstruct vascular pathways. Dysbaric osteonecrosis typically produces chronic lesions in bones and therefore does not fit with the very short time period between sonar exposures to beaked whale mass strandings. Nonetheless, chronic lesions found in the bones of sperm whales imply that even under normal circumstances, deep diving whales are vulnerable to DOT (Moore and Early, 2004). This potential vulnerability of deep diving whales, in concert with other pathogenic circumstances such as abbreviated ascent rates and prolonged surface intervals, could conceivably be the cause of severe and acute manifestations of DOT.

Such bone trauma may release fat emboli from the damaged marrow into the circulation, thereby resulting in acutely and widely disseminated thromboses and rapid death. The fat emboli suggested by Jepson and Fernández (Fernández et al., 2004; 2005; Jepson et al., 2003) may therefore have a far more important role than has previously been assumed. The 'standard' histological techniques applied to the Bahamian beaked whales were presumably inadequate to assess the presence of fat and gas emboli.

# **Behavioural alterations**

Under the hypothesis of behavioural alteration, acoustic exposure is not the primary pathogenic mechanism; rather, it causes a behavioural response that induces beaked whales to forgo natural diving protocols in response to the sound field. Prior to lung collapse, an increased hydrostatic pressure of air within the lung causes more nitrogen to dissolve into the blood across the alveolar membranes of the lungs. An animal that has a substantial amount of nitrogen gas absorbed in its tissues and which may be frightened by sonar could be forced to alter its dive profile and ascend faster than normal. This may result in the supersaturated tissues exceeding the threshold for bubble formation in these animals (Crum et al., 2005). We have learned from human divers that even slight modifications to ascent rate can be damaging or fatal. Under such a condition, rapid ascent or extended surface interval may exceed acceptable rates and/or quantities of nitrogen offloading to the extent that nitrogen bubbles evolve, forming gas emboli (Jepson et al., 2003; Fernández et al., 2004; 2005). Extended surface intervals are likely, perhaps even more likely, to be a critical factor influencing nitrogen tissue supersaturation and bubble pathogenesis, given that beaked whales appear to spend most of their time at depth and only limited surface intervals have been recorded (Hooker and Baird, 1999). Although these mechanisms of pathogenesis are plausible in light of recent pathobiological discoveries, conclusive evidence is elusive. Future research should therefore be open to other potential mechanisms of pathogenesis.

# Resonance

Air-containing spaces in diving mammals create media interfaces with tissues and act as boundaries at which acoustic energy may be reflected and/or absorbed. These air spaces may resonate if ensonified at the appropriate frequency and amplitude. At a meeting organised by NOAA Fisheries in 2002, scientists were invited to evaluate the potential for resonance to cause damage in diving marine mammals (Anon., 2002). Resonance was modelled using a free, spherical bubble model, which should predict the maximum vibratory response during ensonification at the sphere's resonant frequency. Results from this simplified

model (Anon., 2002) suggested that displacement due to vibration at resonance, even without the damping provided by adjacent biological tissues, may be insufficient to cause significant damage at gas-tissue boundaries. Furthermore, resonant frequencies predicted for various air spaces were below those used by the midfrequency sonar systems implicated in a previous stranding event.

Although useful, the spherical lung model may be an oversimplification. Complex structures such as lungs likely have more modes of resonance than simple structures and although the displacement of tissues at those modes should be less than at the fundamental frequency of resonance, it may still be harmful. A compressible, air-filled (there are also blood, mucus and connective tissues) lung-pair with an incompressible heart at its midline is a complex shape (Fig. 11). Such a structure will have complex modes of vibration that change as the volume and shape of the lung-pair changes with depth (damaged or diseased lungs will resonate differently). However, it is unknown how the dimensions of the lungs change with depth, how many modes of vibration there are and how the modes change with depth, blood viscosity and temperature.

Further examination of other resonance models may lead to a more accurate representation of the complex geometry of mammalian lungs and the physical properties that govern their resonant characteristics. A good understanding of the effects of size, shape, function and composition on resonance would improve our understanding of the etiology of acoustically induced lesions. Furthermore, additional measurements of vibrations on living marine mammals may provide insight into how resonance changes with depth in animals that have collapsible lung cavities.

# Disseminated Intravascular Coagulation (DIC) – coagulopathy, bleeding diathesis

Another hypothesis proposed for the causes of beaked whale strandings is that of diathetic fragility, or the tendency to bleed. It has been proposed that this may occur in concert with resonance in such a way that bleeding becomes associated with the tissues of resonating structures or air spaces. It may also result from a stress response initiated by acoustic exposure. Identifying whether blood components known to be related to diathesis are found in beaked whales has been suggested as a means to investigate this possibility. Coagulopathies are caused by any process that substantially activates the clotting cascade for prolonged periods. Activation of the clotting cascade within the blood vessels causes the ordinarily liquid blood to clot. Sustained activation of the clotting cascade leads to depletion of clotting factors and a subsequent inability of the remaining blood to coagulate in response to tissue injury. Cetaceans are missing one of the usual clotting factors (Hagman and Fletcher factors; Bossart et al., 2001) and may therefore be prone to some forms of coagulopathy even without extensive depletion of clotting factors (see also Gulland et al. (1996), for this disorder, termed DIC, in seals).

DIC is variable in its clinical effects and can result in either systemic clotting symptoms or, more often, uncontrolled bleeding. Bleeding can be severe. DIC may be stimulated by many factors, including blood infection by bacteria or fungi, severe tissue injury from burns or head injury, cancer, reactions to blood transfusions, shock and dystocia. Although DIC is a hypothetical mechanism that has been proposed as a factor in cetacean strandings, there are few data to support it.

#### **REVIEW OF NECROPSY FINDINGS**

In the Bahamian beaked whale strandings, massive ear injuries were seen (bilateral intracochlear and unilateral subarachnoid haemorrhages) and blood clots on the ventrolateral aspects of the braincase along the path of the acoustic nerve (in most mammals, the internal auditory meatus) and extending into the ear. The *Ziphius* braincase is robust (Fig. 5) with a long, narrow channel, which is in contrast to the short, wide cranial hiatus of *Tursiops*. The mechanical properties (e.g. compliance) of these two skull types and their surrounding tissues is probably dramatically different and may help account for the appearance of the lesions described in the Bahamian stranded beaked whales (Anon., 2001). In these carcasses, postcranial lesions (other than contraction band necrosis of the heart) were not found, possibly due in part to the degree of tissue autolysis.

In contrast, tissues from the Canary Islands beaked whales were much better preserved, enabling a more detailed pathological investigation. The Canary Islands beaked whales had acute systemic haemorrhages within the lungs, CNS and kidneys; systemic fat emboli; and the gross and/or histological appearance of gas emboli in vessels from a range of tissues including the brain, choroid plexus, visceral/parietal serosa and kidney. These acute, systemic and widely disseminated lesions were considered consistent with, although not diagnostic of, DCS (Jepson *et al.*, 2003; Fernández *et al.*, 2004; 2005).

In the UK, a small number of cetaceans with acute and chronic gas-bubble lesions have been found (Jepson et al., 2003; 2005; Fernández et al., 2004). The lesions, exclusive to these UK-stranded cases, included large (0.2-6cm diameter), hepatic, gas-filled cavities associated with extensive pericavitary hepatic fibrosis and involved several dolphins, a porpoise and only one beaked whale. These chronic hepatic lesions were found alongside extensive portal and sinusoidal gas emboli, many of which were associated with acute tissue responses, including marked tissue compression and vessel distension, haemorrhages, acute hepatocellular necrosis and fibrin thrombi. To date, two UK-stranded common dolphins (Delphinus delphis) also had clearly demarcated bilateral acute coagulative renal necrosis (consistent with infarcts) associated with gross and microscopic gas bubbles and (arterial) gas emboli. Additional cavities formed by gas bubbles were also seen in lymphoid tissue and other parenchymatous organs. Of all the UK-stranding cases, the brains from three carcasses were examined, spinal cord sections in only two cases (most were either grossly and microscopically normal or showing signs of autolysis) and the skeletal material was examined in none. It was therefore not possible to confirm or refute the presence of lesions consistent with DCS-like symptoms or other causes of gas embolism in either CNS or bone for most UK-stranded cases (Jepson et al., 2003; 2005). Although the lesions found in the UK-stranded animals cover a wide range of acute and chronic pathologies related to diving and pressure changes, they may be useful in understanding beaked whale lesions. It should be noted that these odontocetes all stranded singly and their histories in terms of acoustic exposure are unknown.

# CONCLUSION

It is important to note that no current hypothesis of pathogenic mechanisms resulting in acoustically-related strandings is proven. Even the most widely accepted and supported ideas have a number of unanswered questions. Additionally, the diversity of beaked whale species affected, in conjunction with the variety of geographic locations and hydrographic features where incidents have occurred, limit the certitude of interpretations that can be gleaned from current findings.

#### **ACKNOWLEDGEMENTS**

We thank M. Chapla, T. Cox, G. Early, R. Elsner, A. Foley, T. Grand, F. Gulland, A. Haubold, E. Haubold, T. Hullar, D. Ketten, H. Koopman, J. Lightsey and L. McPherson for their helpful comments during various stages of manuscript preparation. We thank J. Mead and J. Heyning for helpful discussions. We thank D. Odell and M. Stolen for access to the collection of beaked whale skulls under their care. An earlier version of this manuscript was presented by S. Rommel at the Beaked Whale Technical Workshop, sponsored by the US Marine Mammal Commission, on 13-16 April 2004, Baltimore MD, USA.

#### REFERENCES

Anon. 2001. Joint interim report on the Bahamas marine mammal stranding event of 15-16 March 2000 (December 2001). NOAA unpublished report. 59pp. [Available at <a href="http://www.nmfs.noaa.gov/prot\_res/overview/Interim\_Bahamas\_Report.pdf">http://www.nmfs.noaa.gov/prot\_res/overview/Interim\_Bahamas\_Report.pdf</a>].

Anon. 2002. Report of the workshop on acoustic resonance as a source of tissue trauma in cetaceans, 24 and 25 April 2002, Silver Spring, MD. US Department of Commerce, National Oceanic and Atmospheric Administration, National Marine Fisheries Service. 19pp. [Available at <a href="http://www.nmfs.noaa.gov/pr/readingrm/MMSURTASS/Res\_Wkshp\_Rpt\_Fin.pdf">http://www.nmfs.noaa.gov/pr/readingrm/MMSURTASS/Res\_Wkshp\_Rpt\_Fin.pdf</a>].

Baird, R.W., McSweeney, D.J., Ligon, A.D. and Webster, D.L. 2004. Tagging feasibility and diving of Cuvier's beaked whales (*Ziphius cavirostirs*) and Blainville's beaked whales (*Mesoplodon densirostris*) in Hawaii. SWFSC Admin. Report prepared under Order No. AB133F-03-SE-0986 to the Hawaii Wildlife Fund, Volcano, HI. 15pp. [Available from: swfsc.nmfs.noau.gov].

Baker, M.A. 1979. A brain-cooling system in mammals. Sci. Am. 240:130-9.

Baker, M.A. and Chapman, L.W. 1977. Rapid brain cooling in exercising dogs. *Science* 195:781-3.

Balcomb, K.C., III and Claridge, D.E. 2001. A mass stranding of cetaceans caused by naval sonar in the Bahamas. *Bahamas Journal of Science* 2:2-12.

Blumberg, M.S. and Moltz, H. 1988. How the nose cools the brain during copulation in the male rat. *Physiol. Behav.* 43:173-6.

Boenninghaus, F.W.G. 1904. Das ohr des zahnwales, zugleich ein bertieg zur theorie du schdleiting. *Zool. Jahrb., Jena* 19:189-360. [In German].

Bossart, G.D., Reidarson, T.H., Dierauf, L.A. and Duffield, D.A. 2001. Clinical pathology. pp. 383-436. *In:* L.A. Dierauf and F.M.D. Gulland (eds.) *CRC Hundbook of Marine Mammal Medicine*. 2nd. Edn. CRC Press, Boca Raton, Florida.

Bramble, D.M. and Jenkins, F.A. 1993. Mammalian locomotor-respiratory integration: implications for diaphragmatic and pulmonary design. *Science* 262:235-9.

Breschet, M.G. 1836. Histoire anatomique et physiologique d'un organe de nature vasculaire decouvert dans les cetaces; suive de quelques considerations sue la repiration de ces animaux et des amphibies. Brechet Jeune, Paris. 12-13; 38-82pp. [In French].

Bryden, M.M. and Molyneux, G.S. 1978. Arteriovenous anastomoses in the skin of seals II. *Anat. Rec.* 191:253-60.

Caputa, M., Kadziela, W. and Narebski, J. 1967. Significance of cranial circulation for the brain homeothermia in rabbits – II. The role of the cranial venous lakes in the defense against hyperthermia. *Acta Neurobiol. Exp.* 36:625-38.

Caputa, M., Kadziela, W. and Narebski, J. 1983. Cerebral temperature regulation in resting and running guinea-pigs (*Cavia porcellus*). J. Thermal Biol. 8:265-72.

Caputa, M., Kamari, A. and Wachulec, M. 1991. Selective brain cooling in rats resting in heat and during exercise. *J. Thermal Biol.* 16:19-24.

Chapla, M. and Rommel, S. 2003. Comparative morphology of the outer and middle ear of the Florida manatee. Poster presented at the Fifteenth Biennial Conference on the Biology of Marine Mammals,

- Greensboro, North Carolina, December 2003. [Available from: www.marinemammalogy.org].
- Chesy, G., Caputa, M., Kadziela, W., Kozak, W. and Lachowski, A. 1983. The influence of ambient temperature on brain homeothermia in the ox (*Bos taurus*). J. Thermal Biol. 8:259-63.
- Chesy, G., Caputa, M., Kadziela, W., Kozak, W. and Lachowski, A. 1985. Selective brain cooling in the ox (*Bos taurus*) during heavy exercise. *J. Thermal Biol.* 10:57-61.
- Cossins, A.R. and Bowler, K. 1987. Temperature Biology of Animals. Chapman and Hall. New York. 300pp.
- Costa, D.P. 1984. The contribution of nasal countercurrent heat exchange to water balance in the northern elephant seal. J. Exp. Biol. 113:447-54.
- Coulombe, H.N., Ridgway, S.H. and Evans, W.E. 1965. Respiratory water exchange in two species of porpoise. *Science* 149:86-8.
- Cranford, T., Hock, M., McKenna, M., Wiggins, S., Shadwick, R., Krysel, P., Trivedi, A. and Hildebrand, J. 2003. Building an acoustic propagation model of a Cuvier's beaked whale. Paper presented at the Fifteenth Biennial Conference on the Biology of Marine Mammals, Greensboro, North Carolina, December 2003. [Available from: www.marinemammalogy.org].
- Crum, L.A. 1980. Measurements of the growth of air bubbles by rectified diffusion. J. Acoust. Soc. Am. 68:203-11.
- Crum, L.A. and Mao, Y. 1996. Acoustically enhanced bubble growth at low frequencies and its implications for human diver and marine mammal safety. J. Acoust. Soc. Am. 99:2898-907.
- Crum, L.A., Bailey, M.R., Guan, J., Hilmo, P.R., Kargl, S.G., Matula, T.J. and Sapazhnikov, O.A. 2005. Monitoring bubble growth in supersaturated blood and tissue *ex vivo* and the relevance to marine mammal bioeffects. *Acoustic Research Letters Online* 6(3):214-20.
- Dalebout, M.L. and Baker, C.S. 2001. DNA puts teeth into the species identification and systematics of beaked whales. Paper presented at the Fourteenth Biennial Conference on the Biology of Marine Mammals, Vancouver, British Columbia, December 2001. [Available from: <a href="https://www.marinemammalogy.org">www.marinemammalogy.org</a>].
- Davis, R.W., Castellini, M.A., Kooyman, G.L. and Maue, R. 1983.Renal glomerular filtration rate and hepatic blood flow during voluntary diving in Weddell seals. Am. J. Physiol. 245:R743-8.
- Davis, R.W., Castellini, M.A., Williams, T.M. and Kooyman, G.L. 1991. Fuel homeostasis in the harbor seal during submerged swimming. J. Comp. Physiol. B 160:627-35.
- de Buffrenil, V. and Schoevaert, D. 1988. On how the periosteal bone of the delphinid humerus becomes cancellous: ontogeny of a histological specialization. *J. Morphol.* 198(2):149-64.
- de Buffrenil, V. and Zyberberg, L. 2000. Structural and mechanical characteristics of the hyperdense bone of the rostrum of *Mesoplodon densirostris* (Cetacea: Ziphiidae): summary of recent observations. *Historical Biology* 14(1):57-65.
- DiMaio, J.V. and DiMaio, D. 2001. Forensic Pathology. 2nd Edn. CRC Press, Boca Raton, Florida. 565pp.
- Drabek, C.M. and Kooyman, G.L. 1983. Terminal airway embryology of the delphinid porpoises, Stenella attenuata and S. longirostris. J. Morphol. 175:65-72.
- Elsner, R.W. 1999. Living in water: solutions to physiological problems. pp. 15-72. *In:* J.E. Reynolds III and S.A. Rommel (eds.) *Biology of Marine Mammals*. Smithsonian Institution Press, Washington, DC.
- Elsner, R., Pirie, J., Kenney, D.D. and Schemmer, S. 1974. Functional circulatory anatomy of cetacean appendages. pp. 143-59. *In:* R.J. Harrison (ed.) Vol. 2. *Functional Anatomy of Marine Mammals*. Academic Press, New York.
- Elsner, R., Meiselman, H.J. and Baskurt, O.K. 2004. Temperature-viscosity relations of bowhead whale blood: a possible mechanism for maintaining cold blood flow. *Mar. Mammal Sci.* 20(2):339-44.
- Falke, K.J., Hill, R.D., Qvist, J., Schneider, R.C., Guppy, M., Liggins, G.C., Lochachka, P.W., Elliot, R.E. and Zapol, W.M. 1985. Seal lung collapse during free diving: evidence from arterial nitrogen tensions. *Science* 229:556-8.
- Fawcett, D.W. 1942. A comparative study of blood-vascular bundles in the Florida manatee (*Trichechus latirostris*) and in certain cetaceans and edentates. *J. Morphol.* 71:105-34.
- Fernández, A. 2004. Pathological findings in stranded beaked whales during the naval military manoeuvers near the Canary Islands. *ECS Newsletter* 42(Special Issue):37-40.
- Fernández, A., Arbelo, M., Deaville, R., Patterson, I.A.P., Castro, P., Baker, J.R., Degollada, E., Ross, H.M., Herraez, P., Pocknell, A.M., Rodrígez, E., Howie, R.E., Espinoza, A., Reid, R.J., Jaber, R., Martín, V., Cunningham, A.A. and Jepson, P.D. 2004. Whales, sonar and decompression sickness. *Nature* 428:Brief communication. doi: 10.1038/nature02528.

- Fernández, A., Edwards, J.F., Rodriguez, F., Espinosa de los Monteros, A., Herraez, P., Castro, P., Jaber, J.R., Martin, V. and Arbelo, M. 2005. 'Gas and fat embolic syndrome' involving a mass stranding of beaked whales (family Ziphiidae) exposed to anthropogenic sonar signals. *Vet. Pathol.* 42:446-57.
- Folkow, L.P., Blix, A.S. and Eide, T.J. 1988. Anatomical and functional aspects of the nasal mucosal and opthalmic retia of phocid seals. *J. Zool., London.* 216:417-36.
- Francis, T.J.R. and Mitchell, S.J. 2003. Pathophysiology of decompression sickness. pp. 530-56. In: A.O. Brubakk and T.S. Neuman (eds.) Bennett and Elliot's Physiology and Medicine of Diving. 5th. Edn. Saunders, Edinburgh.
- Frantzis, A. 1998. Does acoustic testing strand whales? *Nature* 392(6671):29.
- Fraser, F.C. and Purves, P.E. 1960. Hearing in cetaceans evolution of the accessory air sacs and the structure and function of the outer and middle ear in recent cetaceans. *Bull. Br. Mus. Nat. Hist. Zool.* 7(1):1-140
- Galliano, R.E., Morgane, P.J., McFarland, W.L., Nagel, E.L. and Catherman, R.L. 1966. The anatomy of the cervicothoracic arterial system in the bottlenose dolphin (*Tursiops truncatus*) with a surgical approach suitable for guided angiography. *Anat. Rec.* 155:325-37.
- Geisler, J.H. and Lou, Z. 1998. Relationships of cetacea to terrestrial ungulates and the evolution of cranial vasculature in Cete. pp. 163-212. *In:* J.G.M. Thewissen (ed.) *The Emergence of Whales: Evolutionary Patterns in the Origin of Cetacea.* Plenum Press, New York.
- Ghoshal, N.G., Koch, T. and Pospesko, P. 1981. *The Venous Drainage of the Domestic Animals*. Saunders, Philadelphia. 268pp.
- Gulland, F.M.D., Werner, L., O'Neill, S., Lowenstine, L., Trupkiewicz, J., Smith, D., Royal, B. and Strubel, I. 1996. Baseline coagulation assay values for northern elephant seals (*Mirounga angustirostris*), and the diagnosis of a case of disseminated intravascular coagulation in this species. J. Wildl. Dis. 32:536-40.
- Hales, J.R.S. 1985. Skin arteriovenous anastomoses, their control and role in thermoregulation. pp. 433-51. *In:* K. Johansen and W.W. Burggren (eds.) *Cardiovascular Shunts*. Alfred Benzon, Symposium 21, Munksgaard, Copenhagen.
- Hallenbeck, J.M., Bove, A.A. and Elliot, D.H. 1975. Mechanisms underlying spinal cord damage in decompression sickness. *Neurology* 25:308-16.
- Harrison, R.J. and Tomlinson, D.W. 1956. Observations of the venous system in certain pinnepedia and cetacea. *Proc. Zool. Soc. Lond.* 126:205-33.
- Heyning, J.E. 1989a. Comparative facial anatomy of beaked whales (Ziphiidae) and a systematic revision among the families of extant Odontoceti. *Nat. Hist. Mus. Los Angeles Co. Contributions in Science* no.405:1-64.
- Heyning, J.E. 1989b. Cuvier's beaked whale Ziphius cavirostris G. Cuvier. 1823. pp. 289-308. In: S.H. Ridgway and R. Harrison (eds.) Handbook of Marine Mammals. Vol. 4. River Dolphins and the Larger Toothed Whales. Academic Press, London and San Diego. i-xix+442pp.
- Heyning, J.E. 2002. Cuvier's beaked whale: *Ziphius cavirostris*. pp. 305-7. *In*: W.F. Perrin, B. Wursig and H. Thewissen (eds.) *Encyclopedia of Marine Mannmals*. Academic Press, San Diego.
- Heyning, J.E. and Mead, J.G. 1996. Suction feeding in beaked whales: morphological and observational evidence. *Smithson. Contrib. Sci.* 464:1-12.
- Hochachka, P.W. and Guppy, M. 1986. Metabolic Arrest and the Control of Biological Time. Harvard University Press, Cambridge, Massachusetts. 256pp.
- Hooker, S.K. and Baird, R.W. 1999. Deep-diving behaviour of the northern bottlenose whale, *Hyperoodon ampullatus* (Cetacea: Ziphiidae). *Proc. R. Soc. Lond. Ser. B.* 266:671-6.
- Hosokawa, H. and Kamiya, T. 1965. Sections of the dolphin's head Stenella caeruleoalba. Sci. Rep. Whales Res. Inst., Tokyo 19:105-33.
- Houser, D.S., Howard, R. and Ridgway, S. 2001. Can diving-induced tissue nitrogen supersaturation increase the chance of acoustically driven bubble growth in marine mammals? J. Theor. Biol. 213:183-95.
- Hui, C. 1975. Thoracic collapse as affected by the *retia thoracica* in the dolphin. *Respir. Physiol.* 25:63-70.
- Hutter, C.D. 2000. Dysbaric osteonecrosis: a reassessment and hypothesis. *Med. Hypotheses* 54:585-90.
- Jepson, P.D., Arbelo, M., Deaville, R., Patterson, I.A.P., Castro, P., Baker, J.R., Degollada, E., Ross, H.M., Herraez, P., Pocknell, A.M., Rodriguez, F., Howiell, F.E., Espinosa, A., Reid, R.J., Jaber, J.R., Martin, V., Cunningham, A.A. and Fernández, A. 2003. Gas-bubble lesions in stranded animals: Was sonar responsible for a spate of whale deaths after an Atlantic military exercise? *Nature* 425(6958):575-76.

- Jepson, P.D., Deaville, R., Patterson, I.A.P., Pocknell, A.M., Ross, H.M., Baker, J.R., Howie, F.E., Reid, R.J. and Cunningham, A.A. 2005. Acute and chronic gas bubble lesions in cetaceans stranded in the United Kingdom. *Vet. Pathol.* 42:291-305.
- Johnson, M., Madsen, P.T., Zimmer, W.M.X., Aguilar de Soto, N. and Tyack, P.L. 2004. Beaked whales echolocate on prey. *Proc. R. Soc. Lond. Ser. B.* Supplement 6(271(S6)):383-6.
- Jones, J.P. and Neuman, T.S. 2003. Dysbaric osteonecrosis. pp. 659-79.
  In: A.O. Brubakk and T.S. Neuman (eds.) Bennett and Elliott's Physiology and Medicine of Diving. 5th. Edn. Saunders, New York.
- Jones, J.P., Ramirez, S. and Doty. S.B. 1993. The pathophysiologic role of fat in dysbaric osteonecrosis. Clin. Orthoped. 296:256-64.
- Kanwisher, J. and Sundes, G. 1966. Thermal regulation in cetceans. pp. 397-409. *In:* K. Norris (ed.) *Whales, Dolphins and Porpoises*. University of California Press, Berkeley, California.
- Kent, G.C. and Miller, L. 1997. Comparative Anatomy of the Vertebrates. 8th Edn. Wm. C. Brown, Chicago, Illinois. 487pp.
- Kernan, J.D. 1918. The skull of Ziphius cavirostris. Bull. Am. Mus. Nat. Hist. 38:349-94.
- Ketten, D.R., Gulland, F., Meringo, C., Chittick, E. and Krum, H. 2001. Water, fat and acoustic impedance matching: soft tissue adaptations for underwater hearing. Paper presented at the Thirteenth Biennial Conference on the Biology of Marine Mammals, 28 November to 3 December 2001, Wailea, Maui, Hawaii. [Available from: www.marinemammalogy.org].
- Kitano, M. and Hayashi, K. 1981. Acute decompression sickness. Report of an autopsy with widespread fat emolism. Acta Pathol. Jpn. 31:269-76.
- Koopman, H.N., Pabst, D.A., McLellan, W.A., Dillaman, R.M. and Read, A.J. 2002. Changes in blubber distribution and morphology associated with starvation in the harbour porpoise (*Phocoena* phocoena): evidence for regional differences in blubber structures and function. *Physiol. Biochem. Zool* 75:498-512.
- Koopman, H., Budge, S., Ketten, D. and Iverson, S. 2003a. Focusing sound to the odontocete ear: does the complex topographical arrangement of specific lipids form a wave guide through the mandibular lipids? Paper presented at the Fifteenth Biennial Conference on the Biology of Marine Mammals, Greensboro, North Carolina, December 2003. [Available from: www.marine mammalogy.org].
- Koopman, H.N.. Iverson, S.J. and Read, A.J. 2003b. High concentrations of isovaleric acid in the lipids of odontocetes: variation and patterns of accumulation in blubber vs. stability in the melon. J. Comp. Physiol. B 173:247-61.
- Kooyman, G.L. 1973. Respiratory adaptation in marine mammals. *Am. Zool.* 13:457-68.
- Kooyman, G.L. 1985. Physiology without restraint in diving mammals. Mar. Mammal Sci. 1(2):166-78.
- Kooyman, G.L., Hammond, D.D. and Schroeder, J.P. 1970. Bronchograms and trachograms of seals under pressure. Science 169:82-4
- Kooyman, G.L., Castellini, M.A. and Davis, R.W. 1981. Physiology of diving in marine mammals. Ann. Rev. Physiol. 43:343-56.
- Lawrence, B. and Schevill, W.E. 1956. The functional anatomy of the delphinid nose. *Bull. Mus. Comp. Zool.* 114(4):103-51 + 30 figs.
- MacLeod, C.D. 2002. Possible functions of the ultradense bone in the rostrum of Blainville's beaked whale (*Mesoplodon densirostris*). Can. J. Zool. 80:178-84.
- Marsala, M., Vanicky, I., Galick, J., Radonak, J., Kundrat, I. and Marsala, J. 1993. Panmyelic epidural cooling protects against ischemic spinal cord damage. J. Surg. Res. 55:21-31.
- McCormick, J.G. 1965. Relationshop of sleep, respiration and anasthesia in the porpoise: a preliminary report. *Proc. Natl Acad. Sci.* USA 3:697-703.
- McFarland, W.L., Jacobs, M.S. and Morgane, P.J. 1979. Blood supply to the brain of the dolphin, *Tursiops truncatus*, with comparative observation on special aspects of the cerebrovascular supply of other vertebrates. *Neurosci. Behav. Rev.* 3:1-93.
- McLellan, W.A., Koopman, H.N., Rommel, S.A., Read, A.J., Potter, C.W., Nicolas, J.R., Westgate, A.J. and Pabst, D.A. 2002. Ontogenetic allometry and body composition of harbour porpoises (*Phocoena phocoena* L.) from the western North Atlantic. J. Zool., London. 257:457-71.
- Mead, J.G. 1975. Anatomy of the external nasal passages and facial complex in the Delphinidae (Mammalia: Cetacea). Smithson. Contrib. Zool. 207:1-72.
- Mead, J.G. 2002. Beaked whales, overview. pp. 81-4. In: W.F. Perrin, B. Wursig and G.M. Thewissen (eds.) Encyclopedia of Marine Mammals. Academic Press, San Diego.
- Melnikov, V.V. 1997. The arterial system of the sperm whale (*Physter macrocephalus*). J. Morphol. 234:37-50.

- Miller, G.S., Jr. 1923. The telescoping of the cetacean skull. *Smithson. Misc. Collect.* 76:1-71.
- Miller, V.M. and South, F.E. 1979. Spinal cord, hypothalmic and air temperature: interaction with arousal states in the marmot. *Am. J. Physiol.* 236:R107.
- Moore, M.J. and Early, G.A. 2004. Cumulative sperm whale bone damage and the bends. *Science* 306:2215.
- Murie, J. 1872. On the form and structure of the manatee (Manatus americanus). Trans. Zool. Soc. Lond. 8:127-202.
- Nagel, E.L., Morgane, P.J., McFarland, W.L. and Galliano, R.E. 1968. Rete mirabile of dolphin: its pressure-damping effect on cerebral circulation. *Science* 161:898-900.
- Nakajima, M. 1961. The study on the rete mirabile of the Cetacea. *Toho-Igakuzaka Zasshi* 8:1611-24. [In Japanese with English labels and summary].
- Nakajima, M. 1967. On the rete mirabile of the intestine in the beaked whales, Ziphiidae (Cetacea). Acta Anat. Nipp. 42:283-7. [In Japanese].
- Nascetti, P., Perazzi, A. and Hastrup, O. 1997. An investigation of the interaction between active sonar operations and marine mammals. *Eur. Res. Cetaceans* [Abstracts] 10:61-7.
- Nickel, R., Schummer, A., Wilkens, H., Vollmerhaus, B. and Habermehl, K.-H. 1981. *The Circulatory System, the Skin, and the Cutaneous Organs of the Domestic Mammals*. Verlag Paul Parey, Berlin. 610pp.
- Nickel, R., Schummer, A., Seiferle, E., Wilkens, H., Wille, K.-H. and Frewein, J. 1986. *The Locomotor System of the Domestic Mammals*. Verlag Paul Parey, Berlin. 499pp.
- Nishiwaki, M., Kasuya, T., Kureha, K. and Oguro, N. 1972. Further comments on *Mesoplodon ginkgodens. Sci. Rep. Whales Res. Inst.*, *Tokyo* 24:43-56.
- Norris, K.S. and Harvey, G.W. 1974. Sound transmission in the porpoise head. *J. Acoust. Soc. Am.* 56:659.
- Oleg, L., Mukhametov, L. and Siegel, J. 2003. Relationship between unihemispherical sleep and eye state in cetaceans and pinnipeds. Paper presented at the Fifteenth Biennial Conference on the Biology of Marine Mammals, Greensboro, North Carolina, December 2003. [Available from: www.marinemanmalogy.org].
- Ommanney, F.D. 1932. The vascular network (retia mirabilia) of the fin whale (*Balaenoptera physalus*). *Discovery Rep.* 5:327-62.
- Omura, H., Fujino, K. and Kimura, S. 1955. Beaked whale *Berardius bairdi* off Japan. with notes on *Ziphius cavirostris*. Sci. Rep. Whales Res. Inst., Tokyo 10:89-132.
- Pabst, D.A. 1990. Axial muscles and connective tissues of the bottlenose dolphin. pp. 51-7. *In:* S. Leatherwood and R. Reeves (eds.) *The Bottlenose Dolphin*. Academic Press, San Diego, CA.
- Pabst, D.A., Rommel, S.A., McLellan, W.A., Williams, T.M. and Rowles, T.K. 1995. Thermoregulation of the intra-abdominal testes of the bottlenose dolphin (*Tursiops truncatus*) during exercise. *J. Exp. Biol.* 198(1):221-6.
- Pabst, D.A., Rommel, S.A. and MaLellan, W.A. 1996. Reproductive thermoregulation in marine mammals. Am. Zool. 36:27A.
- Pabst, D.A., Rommel, S.A. and McLellan, W.A. 1998. Evolution of thermoregulatory function in cetacean reproductive systems. pp. 379-97. *In:* H. Thewissen (ed.) *The Emergence of Whales*. Plenum Press, New York.
- Pabst, D.A., Rommel, S.A. and McLellan, W.A. 1999. Functional anatomy of marine mammals. pp. 15-72. In: J.E. Reynolds III and S.A. Rommel (eds.) Biology of Murine Mammals. Smithsonian Institution Press, Washington, DC.
- Parry, D.A. 1949. The structure of whale blubber, and a description of its thermal properties. *Quart. J. Micr. Sci.* 90:13-25.
- Ponganis, P.J., Kooyman, G.L. and Ridgway, S.H. 2003. Comparative diving physiology. pp. 211-26. *In:* A.O. Brubbak and T.S. Neuman (eds.) *Bennet and Elliott's Physiology and Medicine of Diving.* 5th. Edn. Saunders, Elsevier Science Ltd, Edinburgh.
- Reidenburg, J.S. and Laitman, J.T. 1987. Portion of the larynx on Odontoceti (toothed whales). *Anat. Rec.* 218:98-106.
- Rice, D.W. 1998. Marine Mammals of the World. Systematics and Distribution. Special Publication No. 4. The Society for Marine Mammalogy, Allen Press Inc., Lawrence, Kansas. v-ix+231pp.
- Ridgway, S.H. 1972. Homeostasis in the aquatic environment. pp. 590-747. In: S.H. Ridgway (ed.) Mammals of the Sea: Biology and Medicine. Charles C. Thomas (Publishers), Springfield, IL.
  Ridgway, S.H. 1990. The central nervous system of the bottlenose
- Ridgway, S.H. 1990. The central nervous system of the bottlenose dolphin. pp. 69-97. *In:* S. Leatherwood and R.R. Reeves (eds.) *The Bottlenose Dolphin*. 1st. Edn. Academic Press, Inc, San Diego, CA.
- Ridgway, S.H. and Howard, R. 1979. Dolphin lung collapse and intramuscular circulation during free diving: evidence from nitrogen washout. *Science* 206:1182-3.
- Ridgway, S.H., Scronce, B.L. and Kanwisher, J. 1969. Respiration and deep diving in the bottlenose porpoise. *Science* 166:1651-4.

- Ridgway, S.H., McCormick, J.G. and Wever, E.G. 1974. A surgical approach to the dolphin's ear. *J. Exp. Zool.* 188(3):265-76.
- Rommel, S. 1990. Osteology of the bottlenose dolphin. pp. 29-50. In: S. Leatherwood and R.R. Reeves (eds.) The Bottlenose Dolphin. Academic Press, Inc, San Diego, CA.
- Rommel, S.A. 2003. Comparative morphology of brain blood supplies in harbour seals, bottlenose dolphins, and Florida manatees. Paper presented at the Fifteenth Biennial Conference on the Biology of Marine Mammals, Greensboro, North Carolina, December 2003. [Available from: www.marinemammalogy.org].
- Rommel, S.A. and Lowenstein, L.J. 2001. Gross and microscopic anatomy of marine mammals. pp. 129-63. *In:* L.A. Dierauf and F.M.D. Gulland (eds.) *CRC Hundbook of Marine Mammal Medicine*. 2nd. Edn. CRC Press, Boca Raton, Florida.
- Rommel, S.A. and Reynolds, J.E., III. 2002. Skeletal anatomy. pp. 1089-103. In: W.F. Perrin, B. Wursig and H. Thewissen (eds.) Encyclopedia of Marine Mammals. Academic Press, San Diego.
- Rommel, S.A., Pabst, D.A., McLellan, W.A., Mead, J.G. and Potter, C.W. 1992. Anatomical evidence for a countercurrent heat exchanger associated with dolphin testes. *Anat. Rec.* 232:150-6.
- Rommel, S.A., Pabst, D.A., McLellan, W.A., Early, G. and Matassa, K. 1993. Cooled abdominal and epidural blood in dolphins and seals: two previously undescribed thermoregulatory sites. Paper presented at the Tenth Biennial Conference on the Biology of Marine Mammals, Galveston, Texas, November 1993. [Available from: www.marinemammalogy.org].
- Rommel, S.A., Pabst, D.A., McLellan, W.A., Williams, T.M. and Friedl, W.A. 1994. Temperature regulation of the testes of the bottlenose dolphin (*Tursiops truncatus*): Evidence from colonic temperatures. *Journal of Comparative Physiology B —Biochemical Systemic and Environmental Physiology* 164(2):130-4.
- Rommel, S.A., Early, G.A., Matassa, K.A., Pabst, D.A. and McLellan, W.A. 1995. Venous structures associated with thermoregulation of phocid seal reproductive organs. *Anat. Rec.* 243:390-402.
- Rommel, S.A., Pabst, D.A. and McLellan, W.A. 1998. Reproductive thermoregulation in marine mammals. Am. Sci. 86:440-50.
- Rommel, S.A., Pabst, D.A. and McLellan, W.A. 2002. Skull morphology of marine mammals. pp. 1103-17. *In:* W.F. Perrin, B. Wursig and H. Thewissen (eds.) *Encyclopedia of Marine Mammals*. Academic Press, San Diego.
- Rommel, S.A., Reynolds, J.E., III and Lynch, H.A. 2003. Adaptations of the herbivorous marine mammals. pp. 287-306. *In:* L. t'Mannetje, L. Ramerez-Aviles, C. Sandoval-Castro and J.C. Ku-Vera (eds.) Recent Developments in the Nutrition of Herbivores. Proceedings of the VIth International Symposium on the Nutrition of Herbivores. Merida, Yucatan.
- Ronald, K., McCarter, R. and Selley, L.J. 1977. Venous circulation in the harp seal (*Pagophilus groenlandicus*). pp. 235-70. *In:* R.J. Harrison (ed.) Vol. 3. *Functional Anatomy of Marine Mammals*. Academic Press, New York.
- Saukko, P. and Knight, B. 2004. Knight's Forensic Pathology. 3rd Edn. Arnold Press, London. 662pp.
- Schaller, O. 1992. *Illustrated Veterinary Anatomical Nomenclature*. Ferdinand Enke, Stuttgart. 614pp.
- Schenkkan, E.J. 1971. The occurence and position of the 'connecting sac' in the nasal tract complex of small odontocetes (Mammalia, Cetacea). *Beaufortia* 19(246):37-43.

- Scholander, P.F. 1940. Experimental investigations on the respiratory function in diving mammals and birds. *Hvalråd. Skr.* 22:1-131.
- Scholander, P.F. and Schevill, W.E. 1955. Counter-current vascular heat exchange in the fins of whales. *J. Appl. Physiol.* 8:279-82.
- Scmidt-Nielsen, K. 1990. Animal Physiology: Adaptation and Environment. 4th Edn. Cambridge University Press, Cambridge, UK. 619pp.
- Shadwick, R.E. and Gosline, J.M. 1994. Arterial mechanics in the fin whale suggest a unique hemodynamic system. *Am. J. Physiol.* 267:R805-18.
- Simpson, J.G. and Gardener, M.B. 1972. Comparative mircoscopic anatomy of selected marine mammals. pp. 298-418. *In:* S.H. Ridgway (ed.) *Mammals of the Sea: Biology and Medicine*. Charles C. Thomas, Springfield, Illinois.
- Slijper, E.J. 1936. *Die Cetucean: Vergleichend-Anatomisch und Systematisch.* Asher and Company, Amsterdam. 590pp. [1972 reprint, in German].
- Struntz, D.J., McLellan, W.A., Dillaman, R.M., Blum, J.E., Kucklick, J.R. and Pabst, D.A. 2004. Blubber development in bottlenose dolphins (*Tursiops truncatus*). J. Morphol. 259:7-20.
- Taylor, C.R. and Lyman, C.P. 1972. Heat storage in running antelopes: independence of brain and body temperatures. *Am. J. Physiol.* 222:114-7.
- Tomlinson, J.D.W. 1964. Functional Anatomy of the Vertebral Venous System. Cardiovascular Anatomy and Pathology Symp. #11. Edn. Zool. Soc. London, Academic Press, New York.
- Varanasi, U., Everitt, M. and Malins, D.C. 1975. Molecular basis for formation of lipid sound lens in echolocating cetaceans. *Nature* 255:340-3.
- Viamonte, M., Morgane, P.J., Galliano, R.E., Angel, E.L. and McFarland, W.L. 1968. Angiography in the living dolphin and observations of blood supply to the brain. *Am. J. Physiol.* 214:1225-49.
- Vogl, A.W. and Fisher, H.D. 1981. Arterial circulation of the spinal cord and brain in the Monodontidae (order Cetacea). J. Morphol. 170:171-80
- Vogl, A.W. and Fisher, H.D. 1982. Arterial retia related to supply of the central nervous system in two small-toothed whales – narwhal (Monodon monceros) and beluga (Delphinapterus leucas). J. Morphol. 174:41-56.
- Walmsley, R. 1938. Some observations on the vascular system of a female fetal finback. *Contr. Embry.* 164(XXVII):109-78 + 5 plates. Publ. #496, Carnegie Institute of Washington, Washington, DC.
- Wartzog, D. and Ketten, D.R. 1999. Marine mammal sensory systems. pp. 15-72. In: J.E. Reynolds and S.A. Rommel (eds.) Biology of Marine Mammals. Smithsonian Institution Press, Washington, DC.
- Wilson, H.S. 1879. The rete mirabile of the narwhal. *J. Anat. Physiol.* 14:377-98 + 2 plates.
- Wunnenberg, W. 1973. Alteration of EEG activity of the hypothalamus by thermal stimulation of the spinal cord. *Pfluegers Arch.* 344:75-82.
- Zapol, W.M., Liggins, G.C., Schneider, R.C., Qvist, J., Snider, M.T., Creasy, R.K. and Hochachka, P.W. 1979. Regional blood flow during simulated diving in the conscious Weddell seal. J. Appl. Physiol. 47:968-73.

Date received: August 2004 Date accepted: December 2005