



Lobular panniculitis: A manifestation of pancreatic tumor with fatal outcome

Marina Jovanović¹, Zoran Golušin¹, Aleksandra Petrović¹, Nada Vučković², Silvija Brkić³, Slavica Sotirović-Seničar⁴, Kosta Petrović⁴

ABSTRACT

Lobular panniculitis is a skin condition that may be the first sign of underlying pancreatic disease. Though rare, the condition has been sufficiently well defined and pathognomonic, thus making differentiation from idiopathic lobular panniculitis quite possible. A 77-year-old woman was in apparently good general health condition when developed skin lesions in a form of erythematous painful fluctuant nodules localized predominantly on the breast, but also present on the arms, thighs, and trunk. Her serum and urinary amylase levels were respectively 3 and 8 fold higher than normal. On histology, skin biopsy showed acute lobular panniculitis with large foci of adipocyte necrosis. Examination of the breast excluded any specific process other than nodular subcutaneous inflammation, but revealed a tumor of the pancreatic head. The nodules spontaneously ulcerated exuding an oily thick brownish material. Her condition deteriorated, and she became progressively debilitated. The patient died before operation, within the next 3 weeks. Subcutaneous fat necrosis was the first manifestation of an otherwise occult pancreatic disease with fatal outcome.

'Clinic of Dermatovenereologic Diseases, Clinical Center Novi Sad, 'Institute of Pathology and Histology, Clinical Center Novi Sad, 'Institute of Pathology, Clinical Center Novi Sad, Sad, 'Institute of Radiology, Clinical Center Novi Sad, Serbia & Montenegro, Address correspondence to: Prof. Dr. Marina Jovanović, Clinic of Dermatovenereologic Diseases, Clinical Center Novi Sad, Hajduk Veljkova 1-5, 21000 Novi Sad, Serbia & Montenegro, E-mail: brkics@uns.ns.ac.yu, The manuscript was received: 22. 09. 2005, Provisionally accepted: 20. 10. 2005, Accepted for publication: 10. 11. 2005

© 2005, Institute of Oncology Sremska Kamenica, Serbia & Montenegro

KEY WORDS: Lobular Panniculitis; Fat Necrosis; Pancreatic Neoplasms; Fatal Outcome; Tumor Markers, Biological

INTRODUCTION

Pancreatic panniculitis is a rare disease in which necrosis of fat in the panniculus and/or other distant foci occur due to pancreatic disease (1). The association between lobular panniculitis and pancreatic disease with necrosis of fat at distant foci was first described by Chiari in 1883 (2). Most commonly, the condition occurs in association with either pancreatitis or pancreatic cancer. In 1947, Auger was the first who recognized a causative relationship between the subcutaneous adiponecrosis and the pancreatic cancer (3). The rarity of the condition was shown the best in a review made by Mulin et al., who found only 1 case among 893 patients with various pancreatic diseases (4).

CASE REPORT

A 77-year-old non-atopic woman was admitted to the Clinic of Dermatovenereologic Diseases in Novi Sad, with a 4-month long history of painful disseminated skin nodules predominantly localized on the breast and thighs. Any specific process of the breast was previously excluded at the Institute of Oncology in Sremska Kamenica. The histology, of an excised nodule showed the features consistent with erythema nodosum.

On admission, the patient was in a good general health condition. Multiple, widespread, ill-defined erythematous and red-brownish edematous fluctuant nodules 1-3 cm in diameter were present on the arms, thighs, buttocks, and lower legs. A disproportionate number of lesions were concentrated on the left breast. Within the next few days, crops of new lesions developed. Some of the lesions extruded a thick, yellow-brownish oily material from the

extensive ulcerations. The fistulated nodule on the right buttock resolved, leaving a central atrophic depression with multiple scars.

Laboratory investigations revealed the following abnormal tests: decreased white blood cell count 2.31 x 10^9 /L with 19.1% monocytes, increased lactate dehydrogenase 768 IU/L (normal range 230-460 IU/L), increased alanine aminotransferase 53 J/L (normally < 40 J/L), increased aspartate aminotransferase 110 J/L (normally < 37 J/L), increased gamma glutamyl transpeptidase 93 U/L (normally < 37 U/L), increased serum amylase 281 U/L (normally < 82 U/L), and increased urinary amylase 8390 U/L (normally <1000 U/L). The following serum levels of tumor markers were normal: CEA - carcinoembryonic antigens 2.42 mg/L (normally < 2.5 mg/L), AFP - alpha fetoprotein antigens 5.4 ng/ml (normally < 6 ng/ml), CA 15-3 carbohydrate antigen 21.7 U/ml (normally < 53.0 U/ml), CA 125 carbohydrate antigen 20.8 U/ml (normally < 21.0 U/ml). The serum level of tumor marker CA 19-9 carbohydrate antigen was increased 53.6 U/ml (normally < 33.0 U/ml).

A biopsy of thigh necrotic nodule revealed lobular panniculitis with the characteristic picture seen in pancreatic fat necrosis. Focal areas of the subcutaneous fat necrosis were prominent, and surrounded by dense and diffuse lobular collections of polymorphonuclear leukocytes, lymphocytes, plasmocytes, and lipid-laden macrophages. Anucleated adipocytes surrounded by a thickened shadowy cell membrane resulting in a "ghost-like" appearance were grouped in small clusters at the center of the fat lobule (Figure 1). Microcysts surrounded by microvacuolated lipophages were also visible.

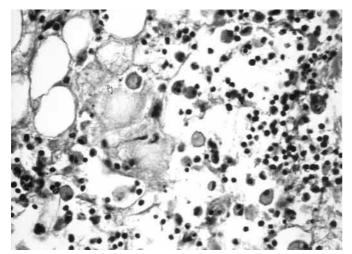

Figure 1. "Ghost-like" adipocyte in small clusters at the center of the lobule (high power)

Abdominal ultrasound showed dilated ductus choledochus and the main pancreatic ductus of diameters 15 and 10 mm respectively, and an enlarged head and processus uncinatus of the pancreas, which on computed tomography (CT) showed a well defined hypodensive polycystic expansive formation with dimensions of 25x5o mm, primary suggesting polycystic mucinous tumor of the pancreas (Figure 2).

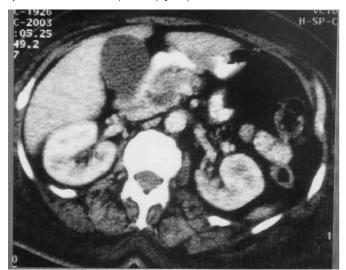

Figure 2. Large gallbladder, enlarged head and processus uncinatus of the pancreas with cystic expansive formation

Based on CT findings, it was only a duodenal diverticulum to be distinguished in differential diagnosis. Thus, barium supported gastroduodenal radiography was performed. Instead of diverticulum, an extraluminal compression of the proximal part of descendent duodenum was detected. A diagnosis of pancreatic panniculitis due to pancreatic tumor was considered.

Initially, the treatment was primarily supportive. Although a slight improvement in her laboratory values was detected, during this therapy the patient developed abdominal pain, fever, and arthralgias, not responsive to support measures, thus requiring continuous sedation. The nodules failed to respond clinically, and older nodules spontaneously ulcerated, draining an oily thick brown material (Figure 3). Her condition deteriorated, and she became progressively debilitated. The patient died before operation, 1 month after the diagnosis was made. Autopsy was not conducted respecting the patient's family decision.

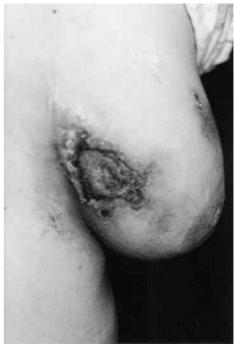

Figure 3. Ulcerated nodule draining an oily thick brown material

DISCUSSION

The syndrome of pancreatic disease and lobular panniculitis is rare, and appears in approximately 0.1-2% of all patients with pancreatic diseases (4,5,6). We can also confirm this rarity, since our patient is the first well-documented case at the Clinic of Dermatovenereologic Diseases in Novi Sad during the past 20 years. Although, for many years this form of panniculitis was classified as a variant of idiopathic Weber-Christian disease, regarding the most striking peripheral manifestation of pancreatic disease, the subcutaneous fat necrosis, it is now sufficiently well defined to be distinguished from idiopathic lobular panniculitis (7,8). Pancreatic panniculitis, also named enzymatic panniculitis, has distinctive clinical and pathognomonic histopathologic findings that can be the presenting features of pancreatic disease, preceding its clinical symptoms in more than 40% cases by an average of 13 weeks (range 2-28 weeks) (1). Furthermore, at least 2% of all cases of acute pancreatitis are clinically silent (6). Thus, in our patient, skin lesions were quite distinct, suggesting the diagnosis of pancreatic disease even in the absence of abdominal symptoms. With the exception of α 1-antitrypsin deficiency, the evolution of red painful nodules into sterile necrotic abscesses with spontaneous ulceration and drainage of the brownish oily material, which represents adipose tissue that has undergone liquefactive necrosis, could hardly be seen in association with other panniculitides (7,8).

The distal parts of the lower extremities are the most frequent locations of these lesions, although crops of nodules also appear on the arms, thighs, trunk, and at any other location. It is very peculiar concentration of lesions on and around the left breast, that was seen in our patient, although, subcutaneous nodules of pancreatic panniculitis in patients with pancreatic tumor tend to be more numerous, chronic, with ulceration, and involvement of cutaneous areas beyond the lower extremities (1). Nevertheless, when conducted a retrospective review of 11 patients with pancreatic panniculitis (6 with carcinoma and 5 with pancreatitis), Dahl et al, found only 1 patient with lesions on the chest, the patient was male and had pancreatic carcinoma (1).

In the past, the syndrome of pancreatic panniculitis was reported much more frequently among elderly males, but in a recent review, almost equal male to female ratio of 1.3:1 was reported (1). Our case supports this trend.

From a pathogenic point of view, it has been proposed that pancreatic enzymes, mostly amylase and lipase that escape to the blood from the diseased pancreas are responsible for the subcutaneous fat necrosis in this panniculitis (8,9). Elevated serum and/or urinary amylase and/or lipase levels may serve as a helpful laboratory study to confirm diagnosis. This elevation was also documented in our case. However, pancreatic enzymes must not be the only etiologic factor, since there is a discrepancy between the relative frequency of pancreatic diseases with high serum levels of amylase and/or lipase, and the fact that pancreatic panniculitis is a rare disease. Moreover, there are well-documented cases of pancreatic panniculitis with normal serum levels of all pancreatic enzymes (10).

Since no other disease of the subcutaneous tissue histologically resembles pancreatic fat necrosis with a characteristic coagulative necrosis of the adipocytes, which leads to "ghost-like" cells, a deep skin biopsy is perhaps the most useful diagnostic test (11). Although pancreatic panniculitis shows the characteristic features of lobular panniculitis with extensive necrosis of the adipocytes, which we also detected in our patient, it is not surprising that the first histologic diagnosis was a septal panniculitis of erythema nodosum. A similar case was reported by Durden et al. (12). Mostly, the histopathologic findings depend on the clinical stage and duration of the lesions (1,11). Thus, the earliest features of the septal panniculitis could resulted from the enzymatic damage of blood vessels within the septa, which allow the crossing of pancreatic enzymes from the blood to fat lobules (7,8). Moreover, we have demonstrated several different types of fat necrosis other than typically pancreatic, such as lipophagic and membranous, which in our patient was very extensive, producing microcysts, a late-stage necrosis of adipocytes (7).

In 80-100% of cases, the underlying pancreatic condition is either pancreatitis or pancreatic carcinoma. It has more frequently been described with acinar cell carcinoma, and less commonly with pancreatic islet cell carcinoma (1,8,13,14,15,16). Although acinous carcinoma accounts for only 10% of all pancreatic carcinomas, it accounts for more than 84% of all cases of pancreatic tumor panniculitis (14). Other less frequent pancreatic abnormalities include pancreas divisum, pancreatic cysts and pseudocysts, and vasculopancreatic fistulas (8,14). The underlying condition in our patient was a pancreatic tumor. In the absence of autopsy and histopathology of the tumor, any discussion about the nature of the tumor will be only speculative. Ca 19-9 is known as the most sensitive /specific marker in the diagnosis of pancreatic cancer currently in use. Increased concentration Ca 19-9 > 37U/ml is elevated in 87% of pancreatic cancer patients (17). The measurement of CA 19-9 assay values has been reported to be an aid in the management of patients with pancreatic or gastrointestinal cancer. Moreover, every elevation of CA 19-9, which has been observed in patients with metastases and in nonmalignant conditions, such as pancreatitis, hepatitis, cirrhosis, and nonmalignant gastrointestinal diseases has to be considered in conjunction with information available from clinical evaluation and other diagnostic procedures (18).

Treatment of pancreatic panniculitis is primarily directed to the underlying pancreatic disease. Although the treatment of subcutaneous fat necrosis and the associated underlying pancreatic disease is primarily supportive, in some cases as in our patient, surgical treatment is inevitable (14). Nevertheless, disseminated fat necrosis is a rare, but often, fatal complication of pancreatic disease. In a review of patients with pancreatic panniculitis done by Dahl et al., all patients with pancreatic carcinoma and 40% of the patients with pancreatitis died of their disease (1).

REFERENCES

- Dahl PR, Su WR, Cullimore KC, Dicken CH. Pancreatic panniculitis. J Am Acad Dermatol 1995;33:413-7.
- 2. Chiari H. Uber die Sogenannte Fettnekrose. Prag Ned Wochenschr 1883;8:285-6.
- Auger C. Acinous cell carcinoma of the pancreas with extensive fat necrosis. Arch Pathol 1947;43:400-5.
- Mullin GT, Caperton EM Jr, Crespin SR, Williams RC Jr. Arthritis and skin lesions resembling erythema nodosum in pancreatic disease. Ann Intern Med 1968;68:75-87.
- 5. Sibrack LA, Goutermann IH. Cutaneous manifestations of pancreatic disease. Cutis1978;21:763-8.
- Fracombe J, Kingsnorth AN, Tunn E. Panniculitis arthritis and panniculitis. Br J Rheumatol 1995;34:680-3.
- Requena L, Yus ES. Panniculitis. Part I. Mostly septal panniculitis. J Am Acad Dermatol 2001;45:163-83.
- Requena L, Yus ES. Panniculitis. Part II. Mostly lobular panniculitis. J Am Acad Dermatol 2001;45:325-61
- **9.** Berman B, Conteas C, Smith B, Leoong S, Hornbeck L. Fatal pancreatitis presenting with subcutaneous fat necrosis. J Am Acad Dermatol 1987;17:359-64.
- Trapp RG, Breven RI, Crampton AR, Davis JH, Derman RE, Larson RH, et al. Pancreatic duct arteriovenous fistula and the metastatic fat necrosis syndrome. Dig Dis Sci 1979;24:403-8.
- Elder D, Elenitsas R, Johnson B Jr, Ioffreda M, Miller JJ, Miller OF. Synopsis and atlas of Lever's histopathology of the skin. 1st ed. Philadelphia: Lippincott Williams&Wilkins; 1999. p. 414.
- **12.** Durden FM, Variyam E, Chren MM. Fat necrosis with features of erythema nodosum in a patient with metastatic pancreatic carcinoma. Int J Dermatol 1996;35(1):39-41.
- Sorensen EV. Subcutaneous fat necrosis in pancreatic diseases: a review and two new case reports. J Clin Gastroenterol 1988;10:71-5.
- Camileri MJ, Su WPD. Panniculitis. In: Freedberg IM, Eisen AZ, Wolff K, Austen KF, Goldsmith LA, Katz SI, editors. Fitzpatrick's dermatology in general medicine. 6th ed. New York: McGraw-Hill; 2003. p. 1052-3.
- Freireich-Astman M, Segal R, Feinmesser M, David M. Pancreatic panniculitis as a sign of adenocarcinoma of unknown origin. Isr Med Assoc J 2005;7:474-5.
- Beltraminelli HS, Buechner SA, Hausermann P. Pancreatic panniculitis in patient with an acinar cell cystadenocarcinoma of the pancreas. Dermatology 2004;208(3):265-7.
- **17.** Safi F, Rocher R, Beger HG. Tumor markers in pancreatic cancer. Sensitivity and specificity of Ca 19-9. Hepato-Gastroenterology 1989;36(6):419-23;.
- **18.** Katsanos KH, Kitsanou M, Christodoulou DK, Tsianos EV. High Ca 19-9 levels in benign biliary tract diseases, Report of four cases and review of the literature. Eur J Int Med 2002;13:132-5.