



Transanal repair of a recto-urethral fistula after robotic prostatectomy

Tae David Kim^{1,2}, Sany Thomas³, Kunal Kochar¹, John J. Park¹, Slawomir Marecik^{1,3}

¹Division of Colorectal Surgery, Advocate Lutheran General Hospital, Park Ridge, IL, USA; ²UIC – Metropolitan Group Hospitals, Chicago, IL, USA; ³University of Illinois at Chicago College of Medicine, Chicago, IL, USA

Correspondence to: Slawomir Marecik, MD. LM Prasad MD SC, 1550 N Northwest Hwy #107, Park Ridge, IL 60068, USA. Email: smarecik@uic.edu.

Abstract: Recto-urethral fistula (RUF) is an uncommon but debilitating post-operative complication after prostatectomy. Surgical repair is the definitive treatment though recurrence rates can be high. The approach varies depending on individual circumstances and includes transanal, transperineal, transsphincteric, or transabdominal repair. Surgical adjuncts, such as the use of a tissue interposition flap or mesh and pre-operative fecal or urinary diversion, are other considerations. Here we describe transanal repair of a RUF after robotic prostatectomy with a rectal advancement in a patient who underwent fecal and urinary diversion.

Keywords: Recto-urethral; fistula; transanal; prostatectomy

Received: 26 September 2018; Accepted: 08 October 2018; Published: 31 October 2018.

doi: 10.21037/jovs.2018.10.03

View this article at: <http://dx.doi.org/10.21037/jovs.2018.10.03>

Introduction

Acquired Recto-urethral fistula (RUF) is an uncommon post-operative complication of prostatectomy that can be challenging to treat. Although the incidence of RUFs is relatively low, estimated to be 0.9% to 9% after prostatectomy, it has a significant effect on a patient's quality of life (1). Conservative management often involves fecal and urinary diversion to allow the fistula to close spontaneously or the inflammation to subside. Unfortunately, conservative measures often fail requiring some type of definitive surgical intervention (2). Multiple methods of repair have been described in the literature including abdominoperineal, transabdominal, transanal, transperineal, parasacral and transsphincteric approaches (3). The use of tissue interposition flaps or prosthetic meshes have also been described with varying degrees of success (4). Here we present the case of a transanal repair of a post prostatectomy RUF with rectal advancement flap.

Case presentation

The patient is a 66-year-old male with a history of prostate

cancer who underwent robotic prostatectomy. His post-operative course was complicated by the development of a RUF. The patient underwent both fecal and urinary diversion with a colostomy and supra-pubic catheter in an attempt to allow the fistula to heal. After failure of conservative measures, the patient presented to our center for definitive repair. A pre-operative flexible sigmoidoscopy revealed a small fistula in the anterior aspect, 3 cm above the dentate line, with healthy rectal mucosa surrounding the tract. Pre-operative MRI and lower GI study further delineated the defect and excluded any signs of surrounding inflammation (*Figure 1*). He was eventually scheduled for elective repair of the RUF 6 months after the diversions.

Patient selection and workup

Candidates for transanal repair have a few key factors in common. Location of the fistula is paramount to successful repair. A defect low enough in the rectum allows for easy accessibility and facilitates a smooth repair. Having healthy rectal tissue surrounding the defect is also important. This often means that patients with active infections or prior radiation therapy are not ideal candidates. Prior to pursuing

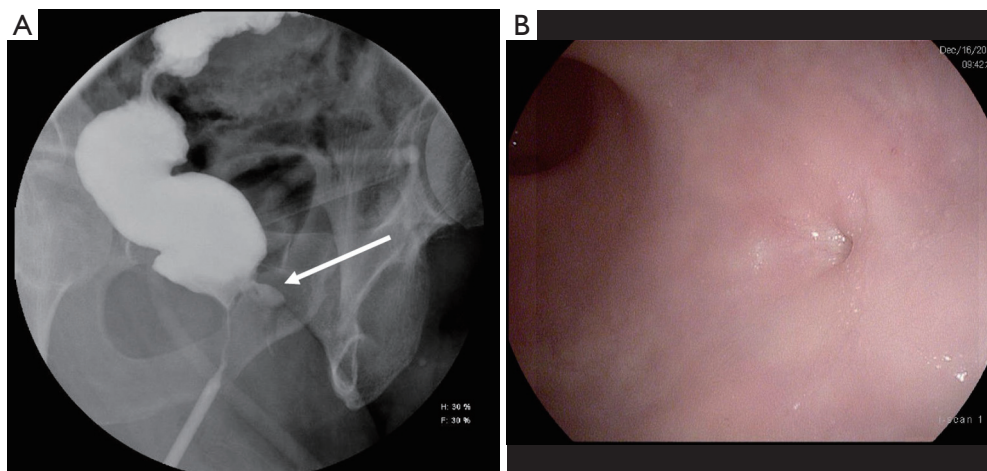

Figure 1 Pre-operative assessment. (A) Lower GI with extravasation of contrast consistent with a rectourethral fistula; (B) flexible sigmoidoscopy depicting rectal opening of the fistula 3 cm above the dentate line. Arrow shows extravasation of contrast.



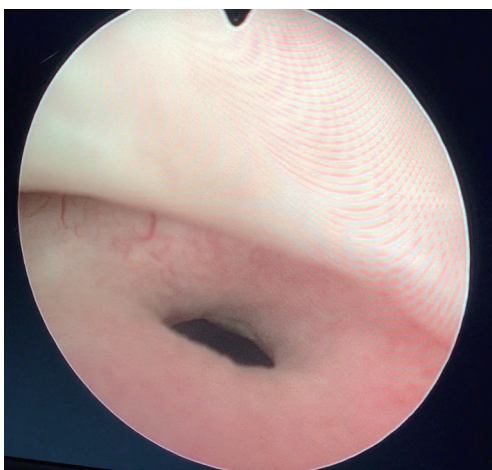

Figure 2 Defect at the cysto-urethral junction seen during cystoscopy.

repair of the fistula, the defect should be endoscopically visualized to facilitate surgical planning. Fecal and urinary diversion should also be considered in the cases of complex fistulas.

Pre-operative preparation

In our practice, patients undergo a full mechanical bowel preparation with oral antibiotics the day prior to surgery. Pre-operative intravenous antibiotics are administered prior to initial incision.

Equipment preference card

- ❖ Anorectal tray;
- ❖ Lonestar retractor;
- ❖ Headlight;
- ❖ Needlepoint electrocautery;
- ❖ 4-0, 3-0, 2-0 absorbable sutures;
- ❖ Suction device.

Surgical procedure

After induction of general anesthesia, cystoscopy was performed in the lithotomy position. The defect was clearly visualized and ureteral stents were placed by urology (*Figure 2*). The patient was then turned and placed in the prone jack-knife position. The buttocks were spread and taped in place. The anal area was prepped with povidone iodine solution and draped in the usual fashion. A Lone Star retractor was placed and examination revealed the fistula defect. The defect was confirmed to be at the cysto-urethral junction. Needlepoint electrocautery was used to create proximal and distal full thickness rectal flaps. The bladder wall was exposed and the fistula epithelium was removed in its entirety. The lumen of the bladder and urethra were identified. The lateral rectal tissue was released from the bladder wall to allow for a tension free repair. The cysto-urethral defect was closed primarily using transverse 4-0 PDS interrupted sutures. The bladder was then filled with water and a water-leak test was then performed to confirm

adequate repair of the cysto-urethral defect. The rectal defect was then repaired primarily with alternating 2-0 and 3-0 Vicryl interrupted sutures. Particular attention was paid to ensure that full-thickness bites of healthy rectal tissue were incorporated in each suture (*Figure 3*).

Post-operative course

Once the repair was completed, the patient was discharged home. Two months after the procedure, the patient was brought for evaluation of his repair. Endoscopic evaluation showed a healthy rectal repair and cystogram was negative for signs of extravasation of contrast (*Figure 4*). His colostomy was subsequently reversed 3 months from the repair. At 30-month follow-up there was no evidence of

fistula recurrence.

Tips, tricks, pitfalls

- ❖ A conservative approach is recommended. Inflammation should be allowed to subside. On average, a 3–6 months waiting period is advised.
- ❖ Both fecal and urinary diversion can aid in achieving a successful repair.
- ❖ A detailed pre-operative visualization of the defect is done using flexible sigmoidoscopy and cystoscopy.
- ❖ Higher patient BMI is favorable due to the excess tissue for approximation.
- ❖ The use of ureteral stents is advised for guidance. This is especially helpful if the lesion is close to the trigone and can help prevent injury to the cysto-ureteral junction. Stent placement can sometimes be challenging after prostatectomy due to shift of the cysto-urethral junction.
- ❖ If primary closure of the urethral defect is intended, then the edges of the urethral defect should be debrided until healthy tissue is reached.
- ❖ Lateral release of the full thickness rectal flaps provides increased mobility of the flap and aids in creating a tension-free repair.
- ❖ When developing the full thickness flap, the scar tissue between the bladder and the rectum can act as a guideline. While elevating the flap more proximally, Denonvilliers' fascia should be identified and dissection is carried along this recognizable plane.



Figure 3 Transanal repair of a recto-urethral fistula (5).

Available online: <http://www.asvide.com/article/view/27962>

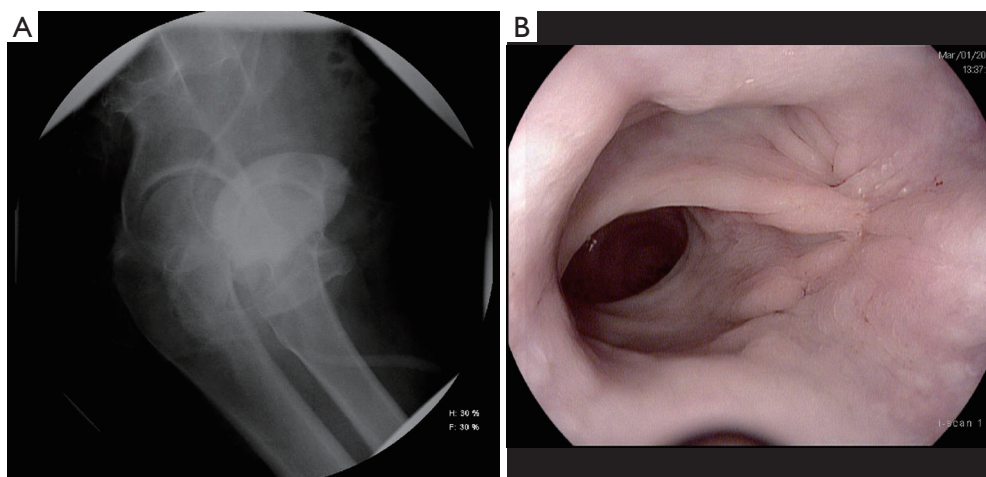

Figure 4 Post-operative assessment. (A) Cystogram with no signs of extravasation of contrast; (B) flexible sigmoidoscopy showing a well-healed repair site.

- ❖ A water leak test is beneficial in assessing adequacy of the repair.
- ❖ When dealing with larger defects or a prior history of radiation, consideration should be made for the use of an interposition graft with omentum or a gracilis muscle flap.

Conclusions

Management of RUF can be challenging for any surgeon and a multitude of approaches are available. The transanal approach has been shown to be both a safe and an effective method of repair for selected patients (4,6-9). Here we demonstrated a surgical technique for transanal repair of an acquired RUF with an endorectal advancement flap in an ideal candidate.

Acknowledgements

None.

Footnote

Conflicts of Interest: The authors have no conflicts of interest to declare.

Informed Consent: Written informed consent was obtained from the patient for publication of this manuscript and any accompanying images.

References

1. Kitamura H, Tsukamoto T. Rectourinary fistula after radical prostatectomy: review of the literature for incidence, etiology, and management. *Prostate Cancer* 2011;2011:629105.
2. Nyam DC, Pemberton JH. Management of iatrogenic rectourethral fistula. *Dis Colon Rectum* 1999;42:994-7; discussion 997-9.
3. Hechenbleikner EM, Buckley JC, Wick EC. Acquired rectourethral fistulas in adults: a systematic review of surgical repair techniques and outcomes. *Dis Colon Rectum* 2013;56:374-83.
4. Dreznik Z, Alper D, Vishne TH, et al. Rectal flap advancement--a simple and effective approach for the treatment of rectourethral fistula. *Colorectal Dis* 2003;5:53-5.
5. Kim TD, Thomas S, Kochar K, et al. Transanal repair of a recto-urethral fistula. *Asvide* 2018;5:825. Available online: <http://www.asvide.com/article/view/27962>
6. Ozuner G, Hull TL, Cartmill J, et al. Long-term analysis of the use of transanal rectal advancement flaps for complicated anorectal/vaginal fistulas. *Dis Colon Rectum* 1996;39:10-4.
7. Jones IT, Fazio VW, Jagelman DG. The use of transanal rectal advancement flaps in the management of fistulas involving the anorectum. *Dis Colon Rectum* 1987;30:919-23.
8. Razi A, Yahyazadeh SR, Gilani MA, et al. Transanal repair of rectourethral and rectovaginal fistulas. *Urol J* 2008;5:111-4.
9. Garofalo TE, Delaney CP, Jones SM, et al. Rectal advancement flap repair of rectourethral fistula: a 20-year experience. *Dis Colon Rectum* 2003;46:762-9.

doi: 10.21037/jovs.2018.10.03

Cite this article as: Kim TD, Thomas S, Kochar K, Park JJ, Marecik S. Transanal repair of a recto-urethral fistula after robotic prostatectomy. *J Vis Surg* 2018;4:226.